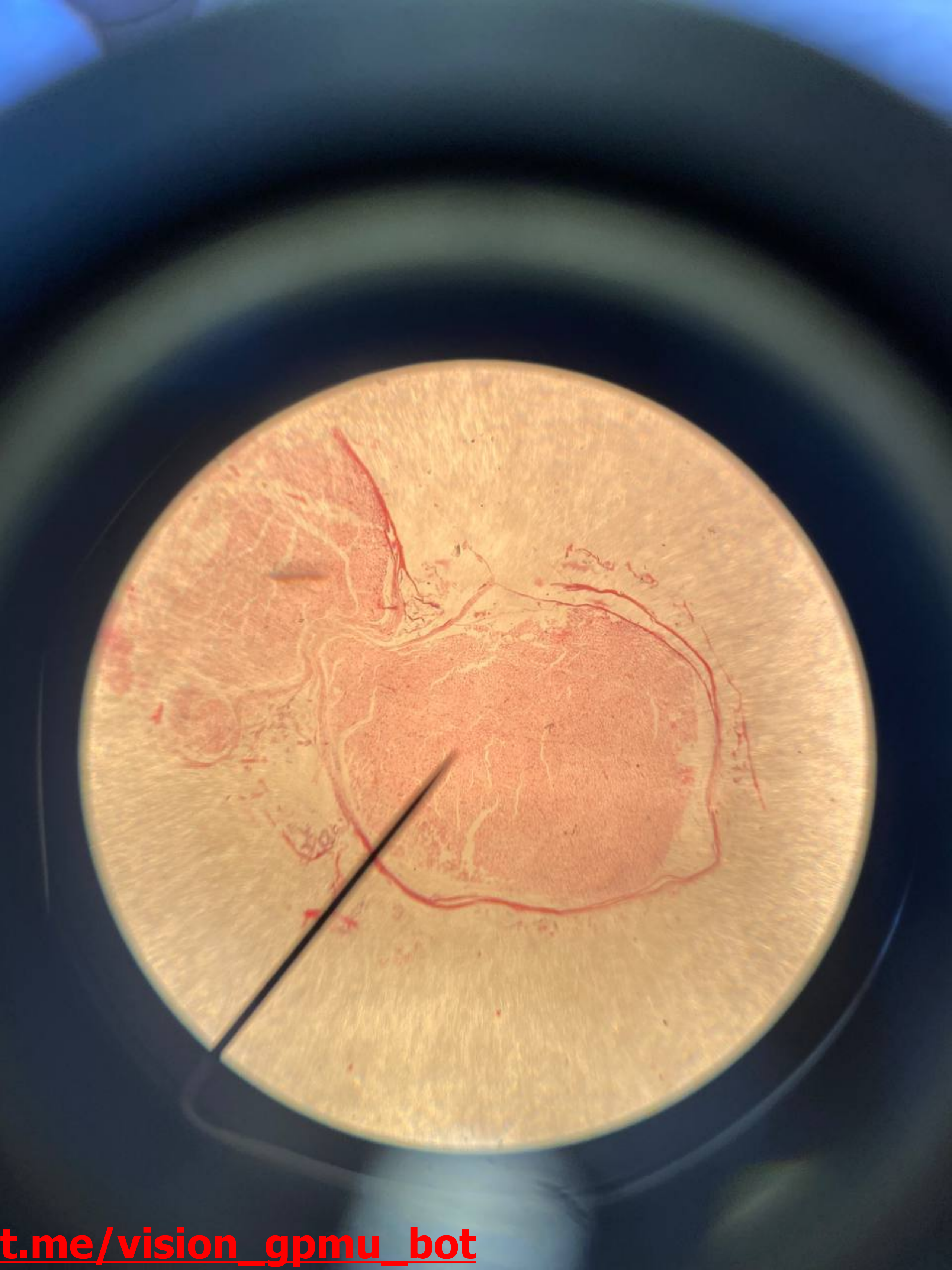
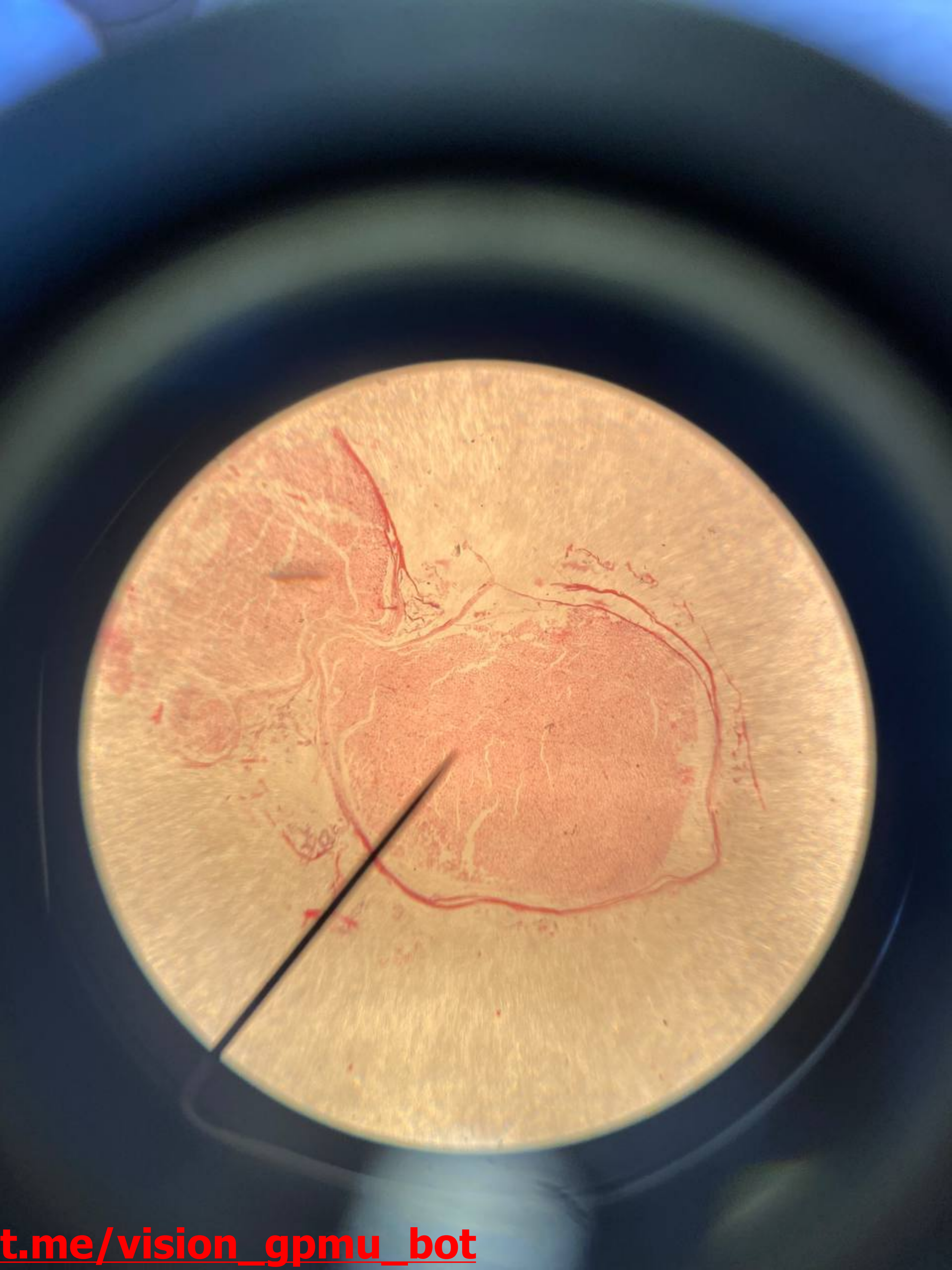
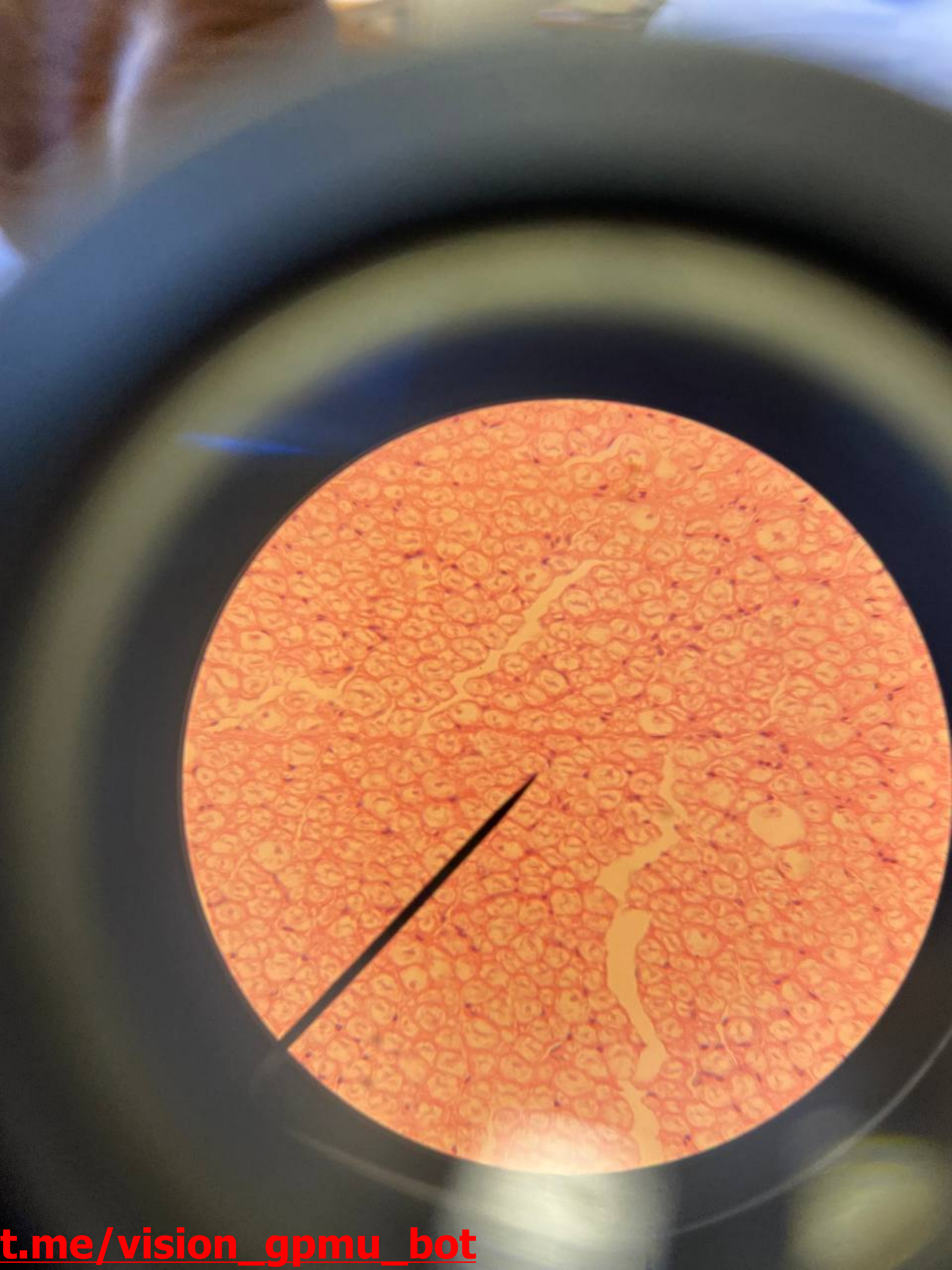








Периферический нерв (гематоксилин-эозин)





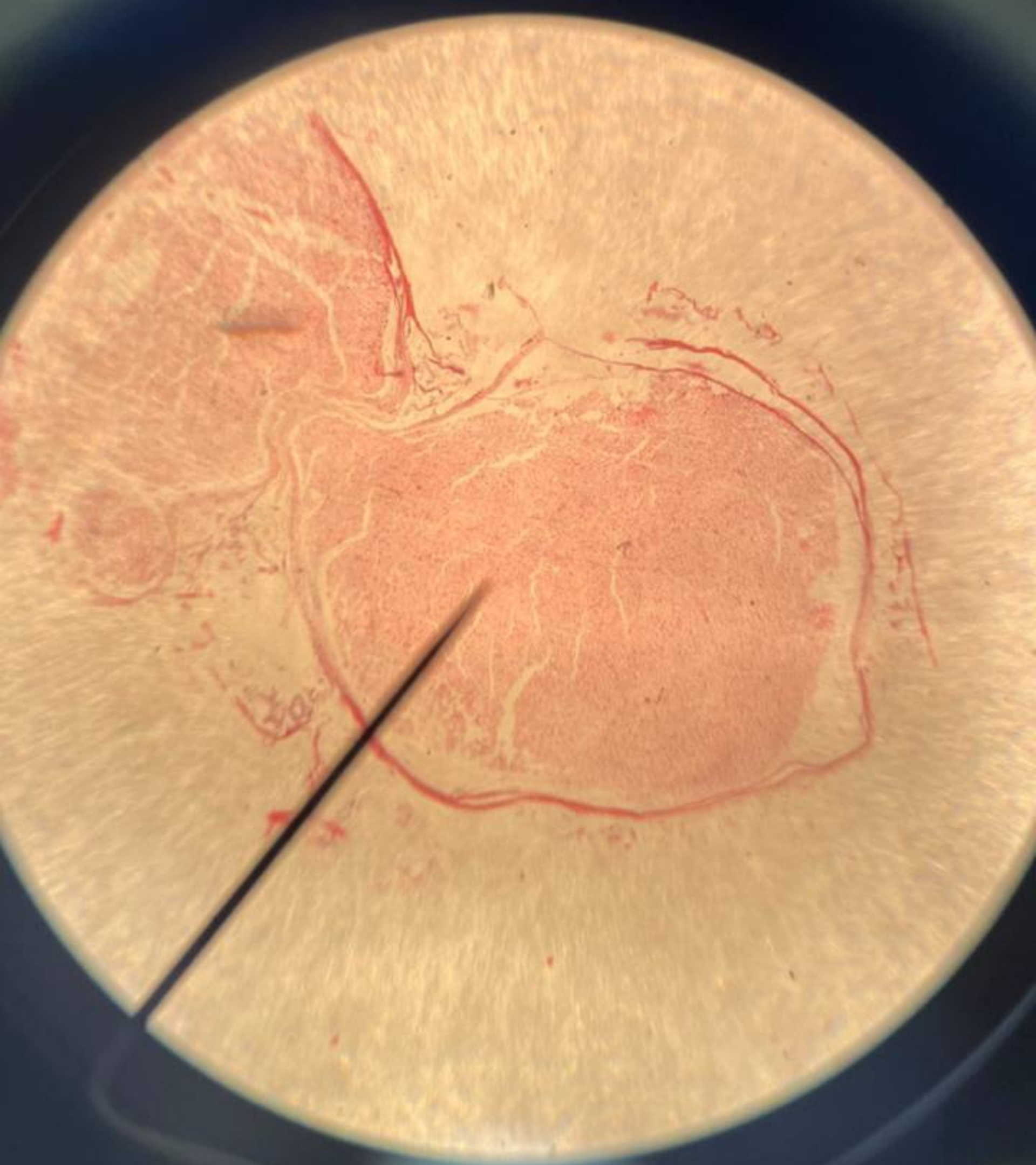

t.me/vision_gpmu_bot





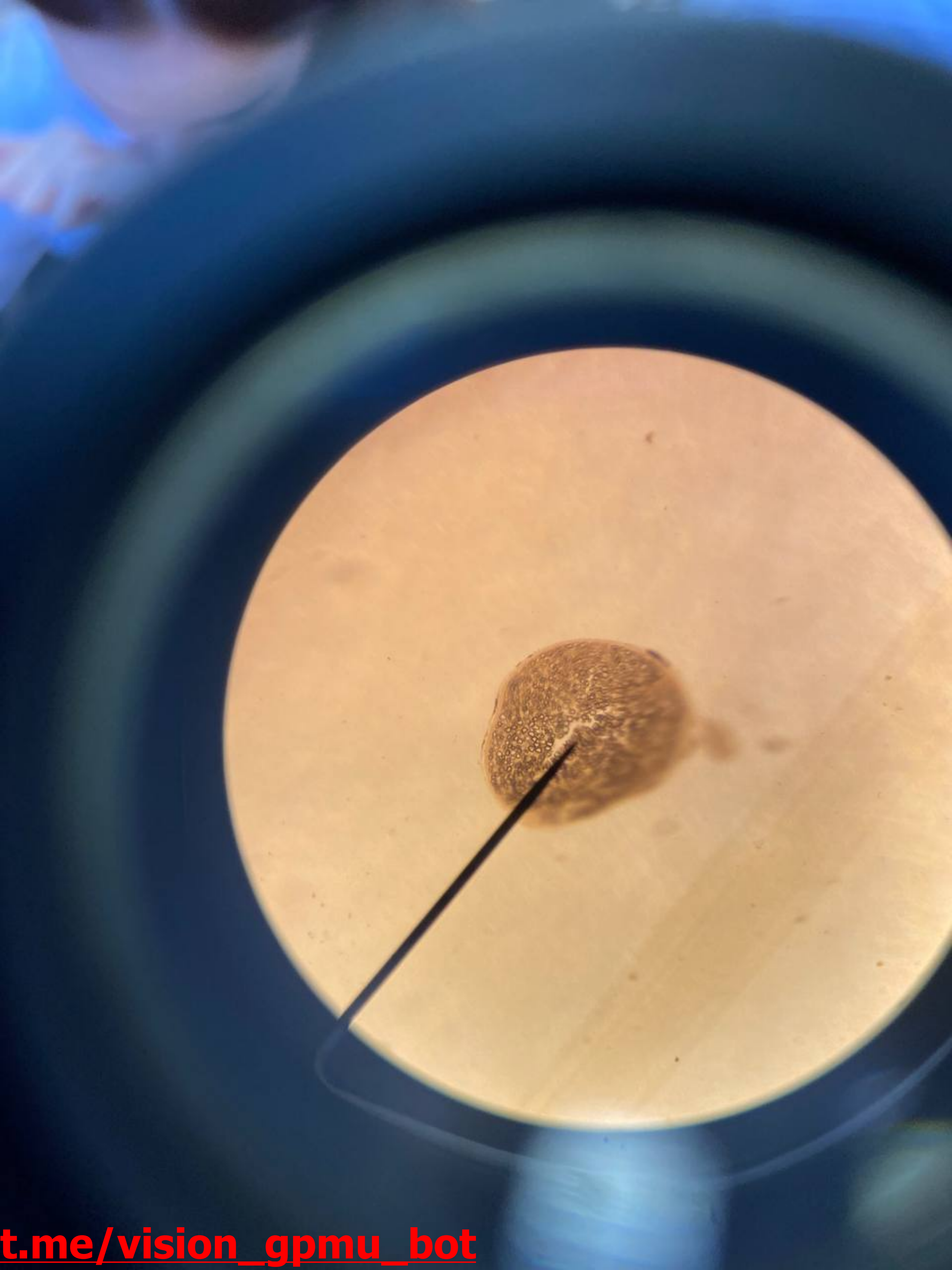

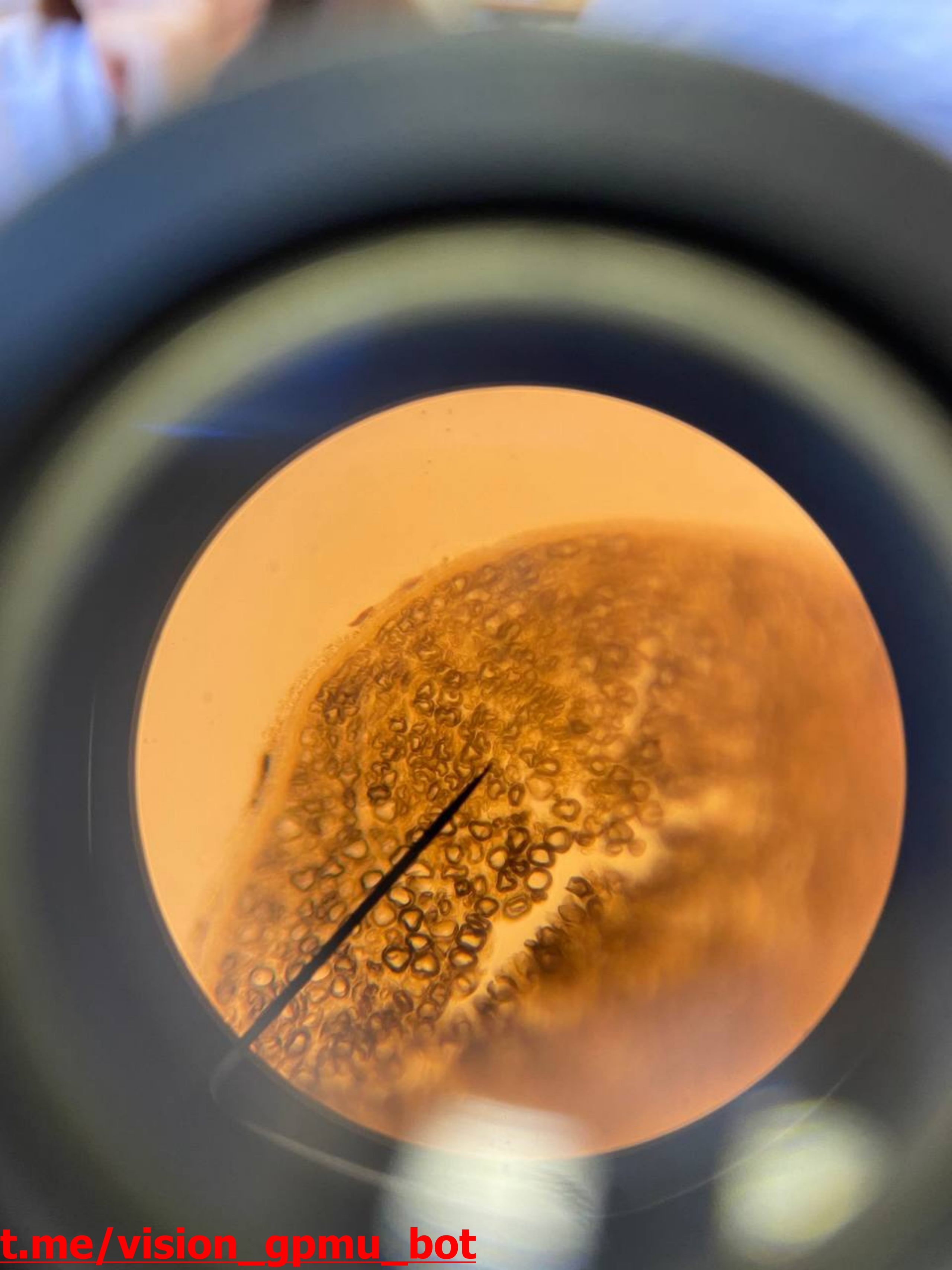

Периферический нерв -
поперечный срез
(окраска: гематоксилин
по Кульчицкому или
осмирование)









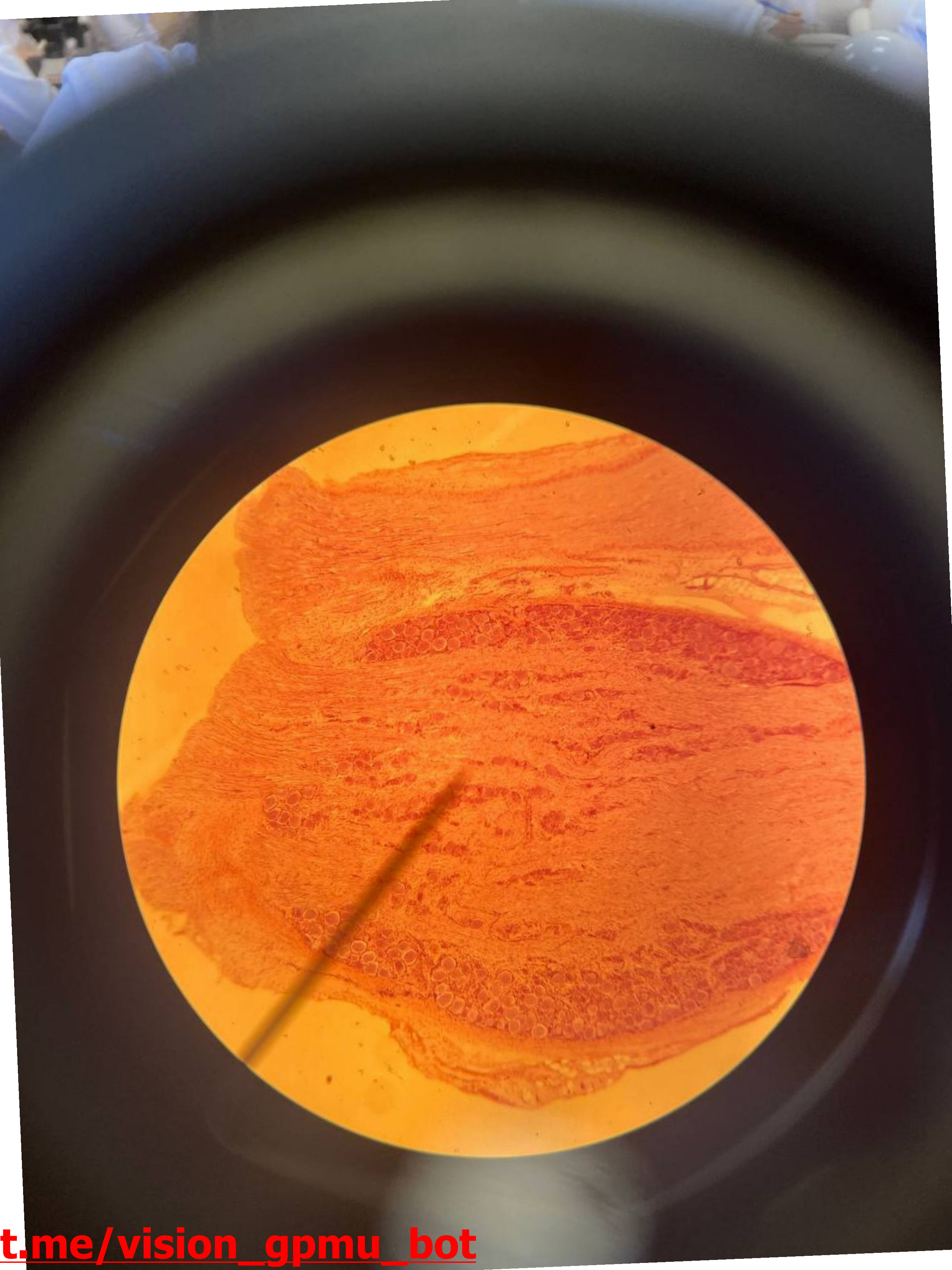

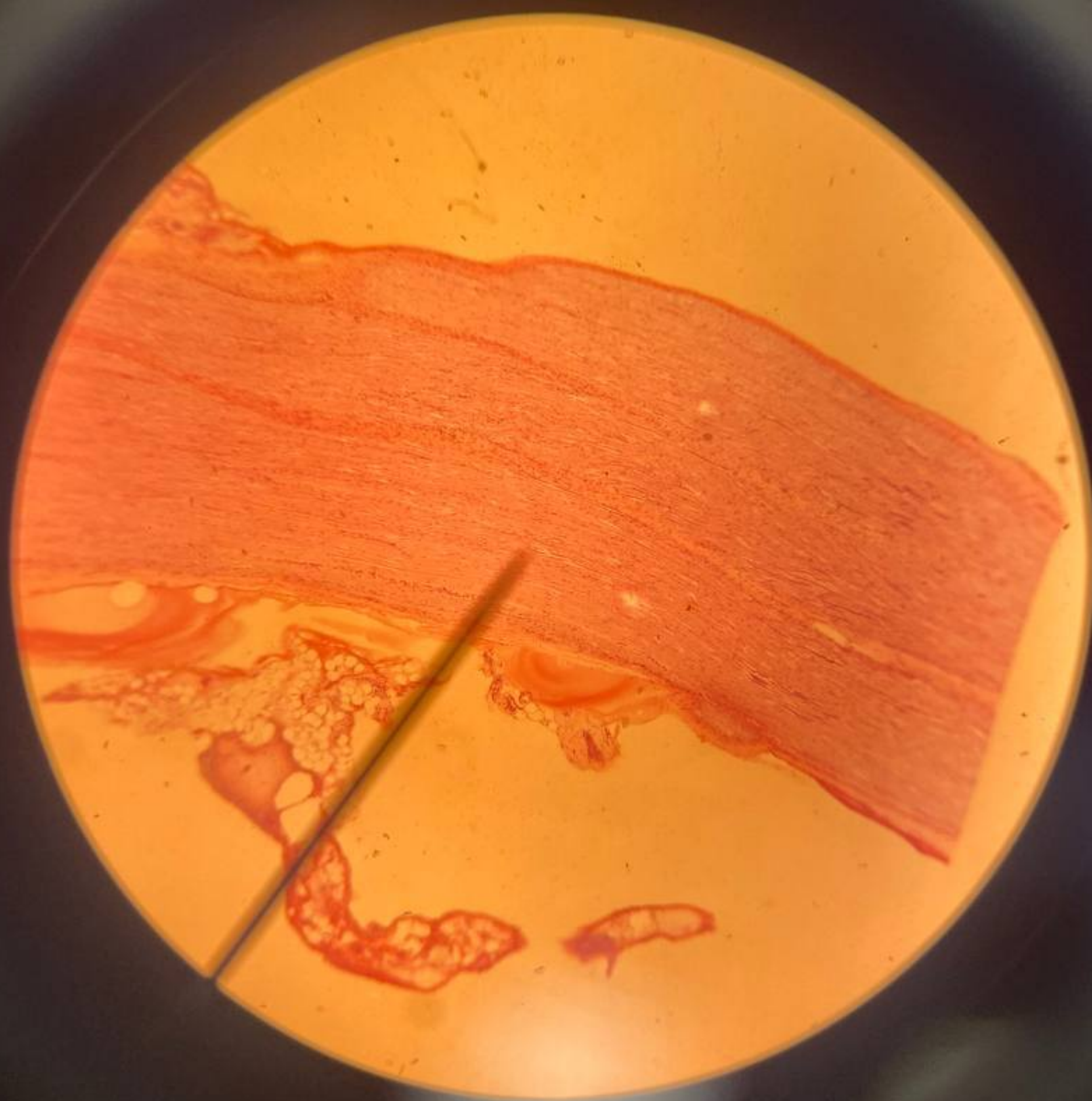



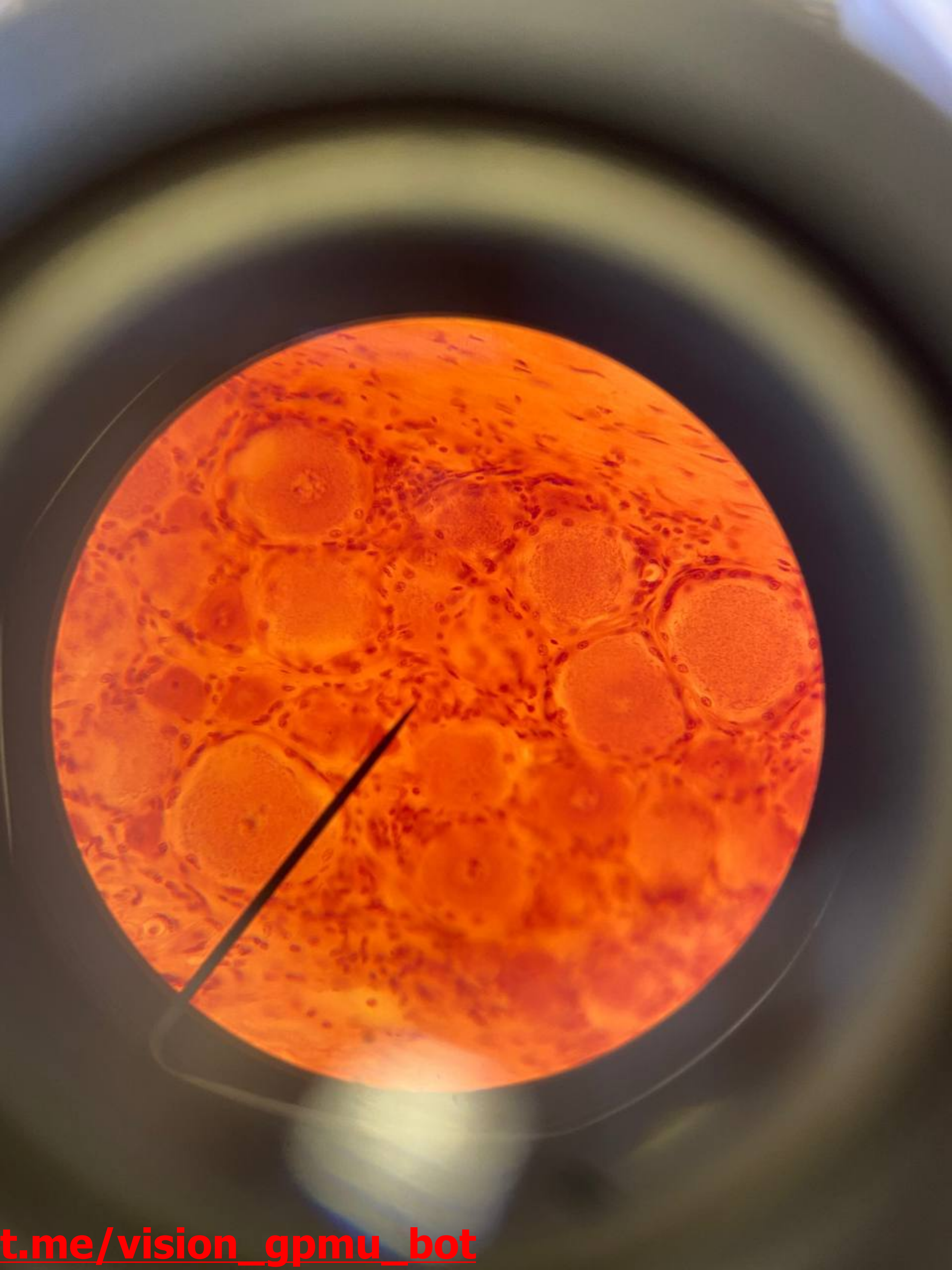

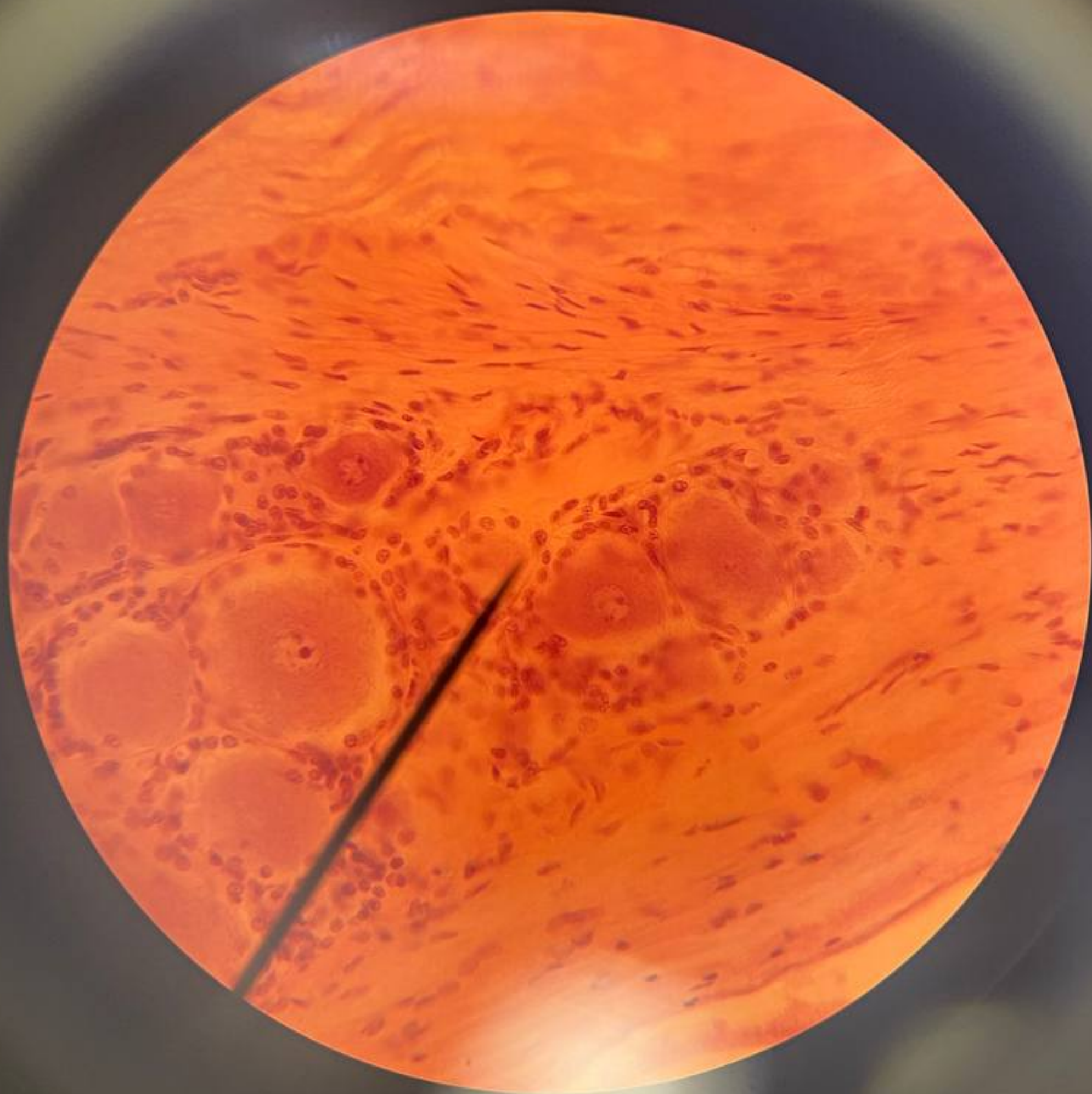

Спинальный ганглий (гематоксилин-эозин)















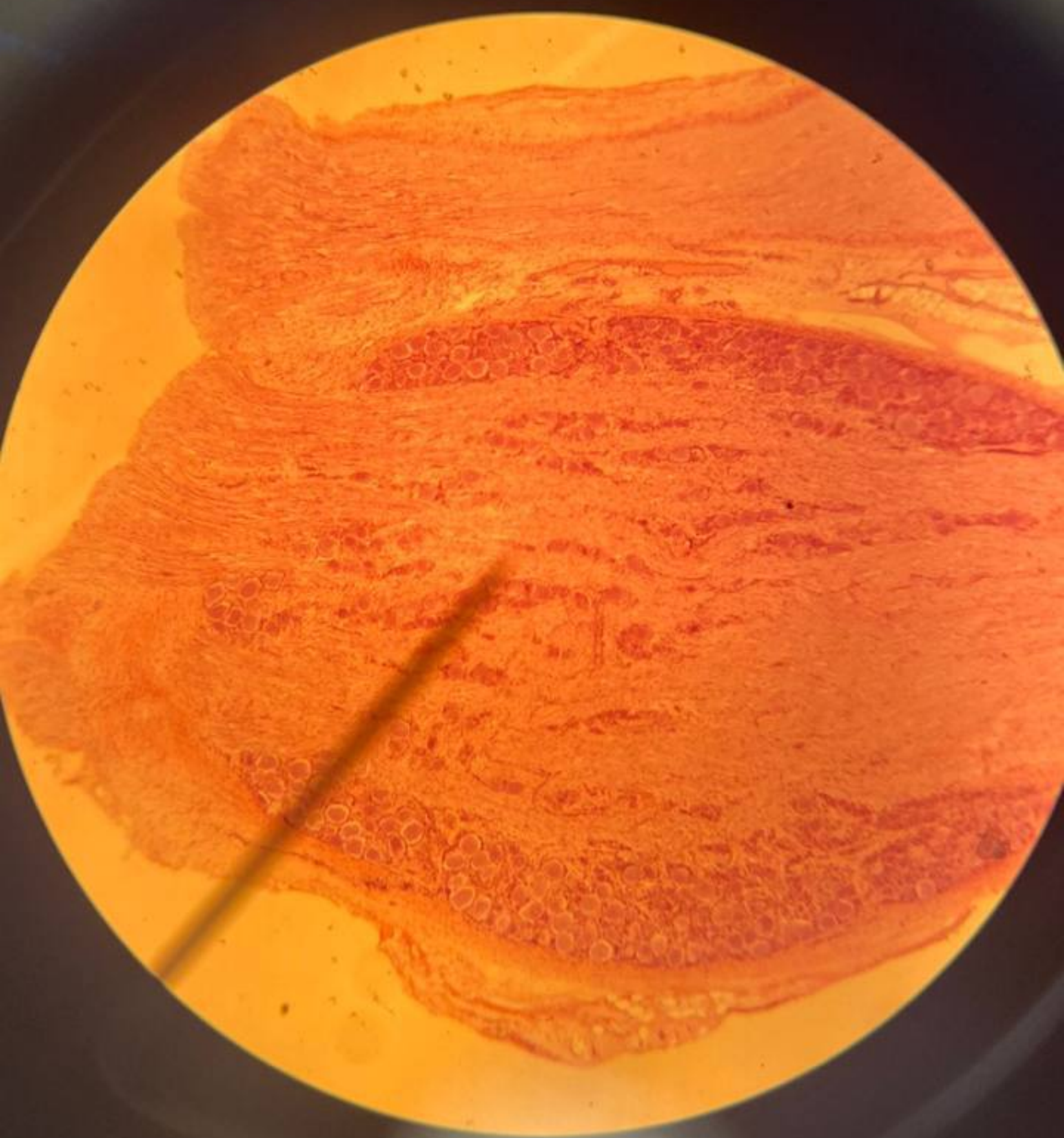

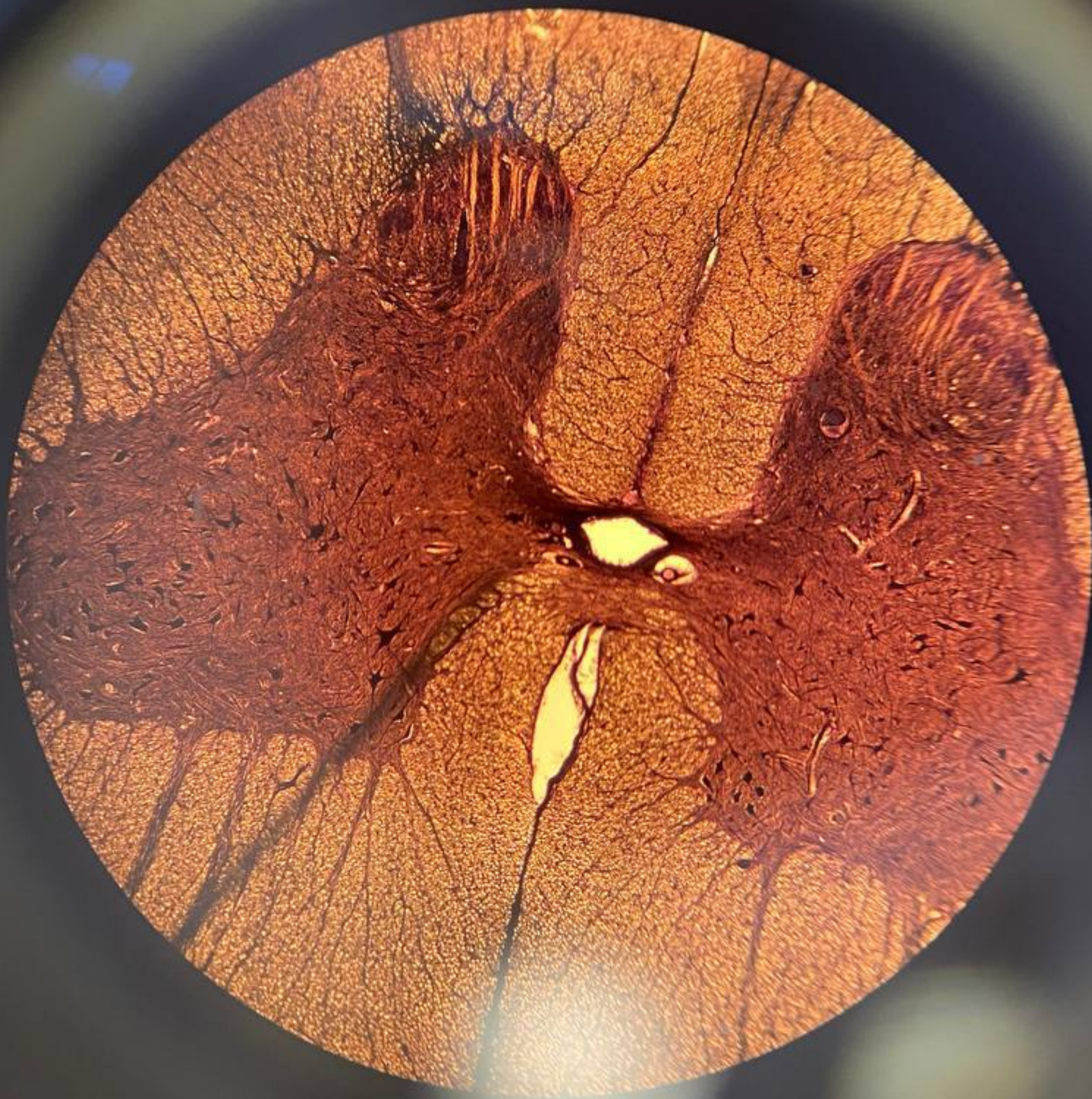

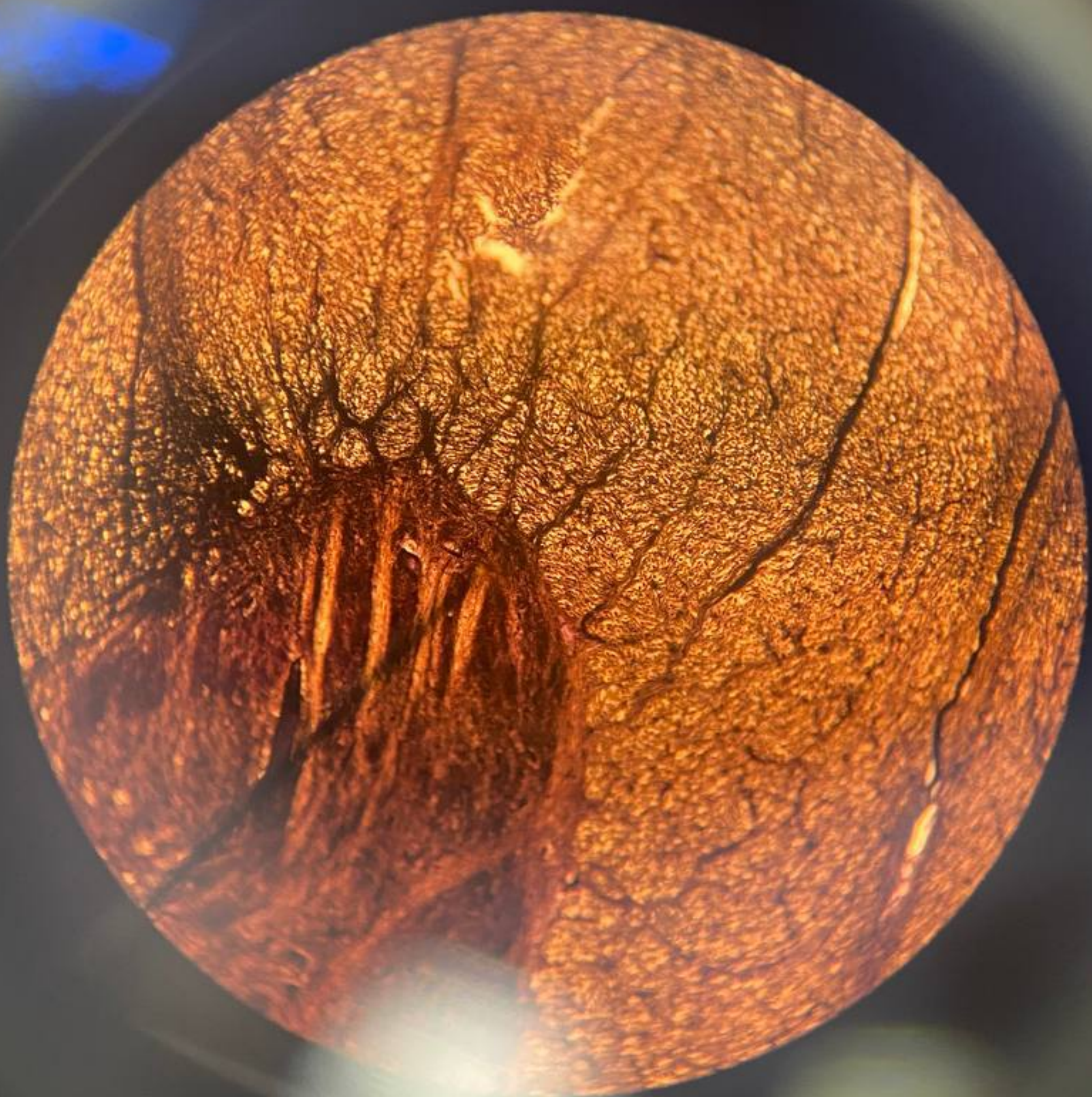

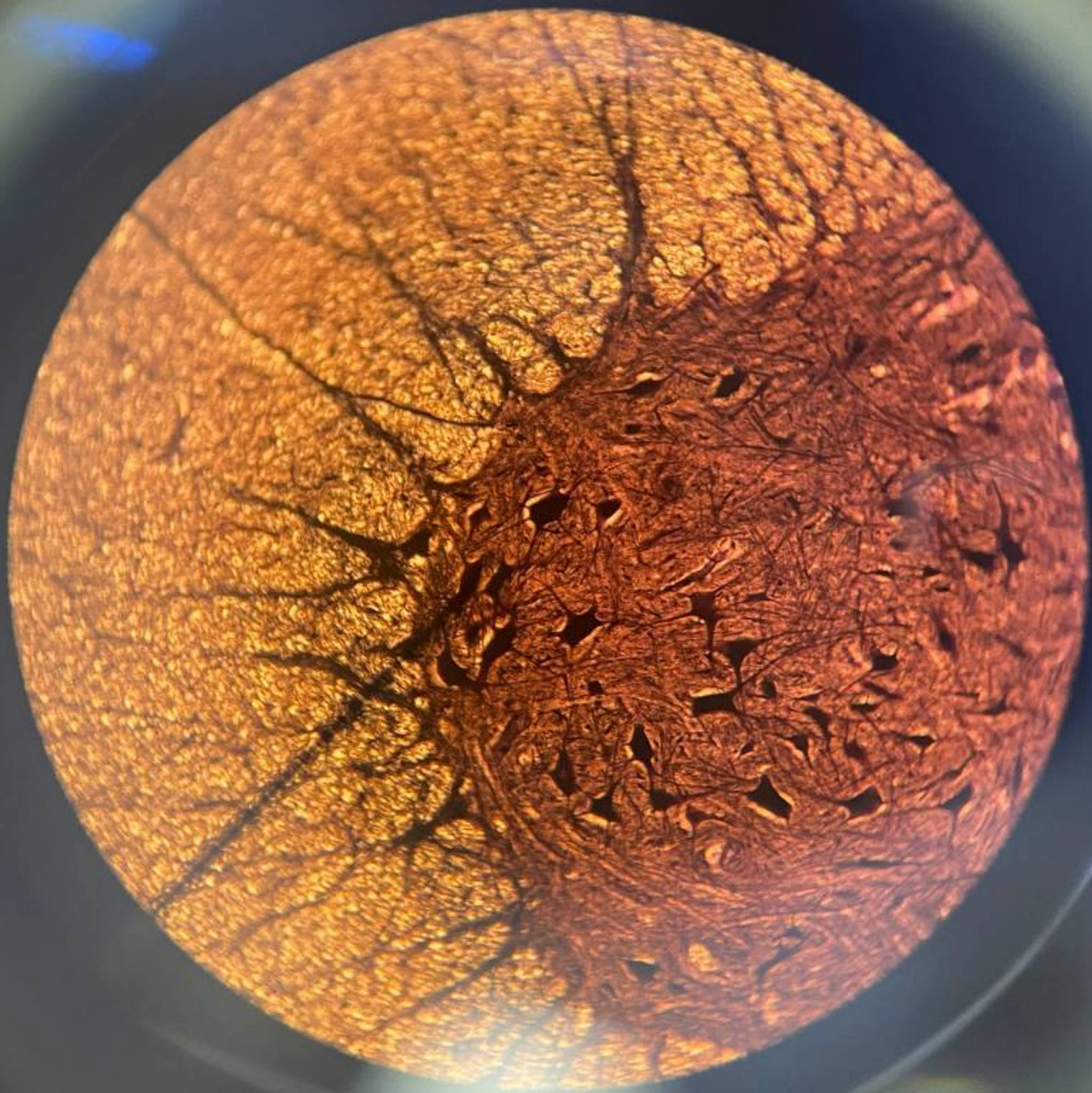

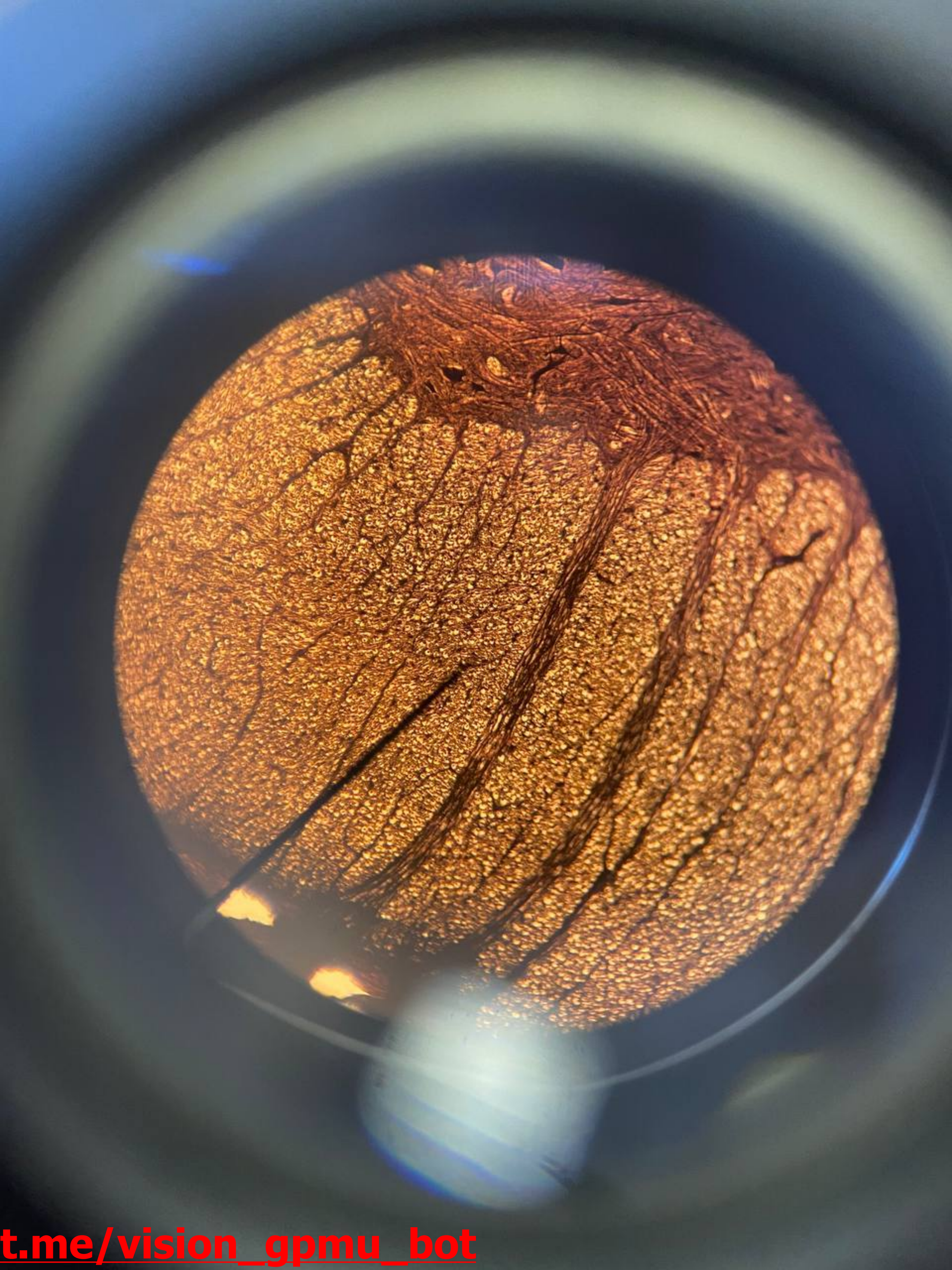

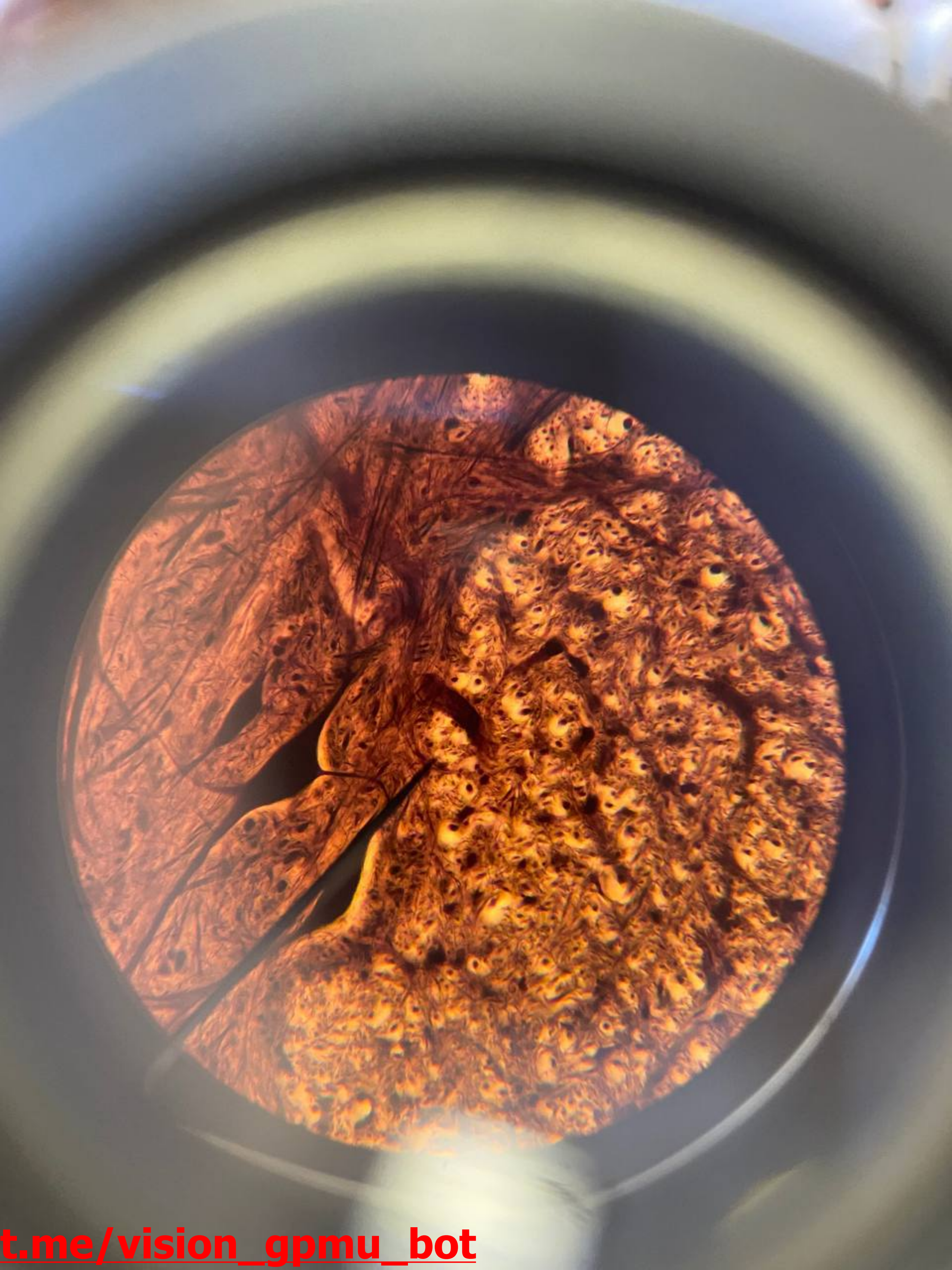

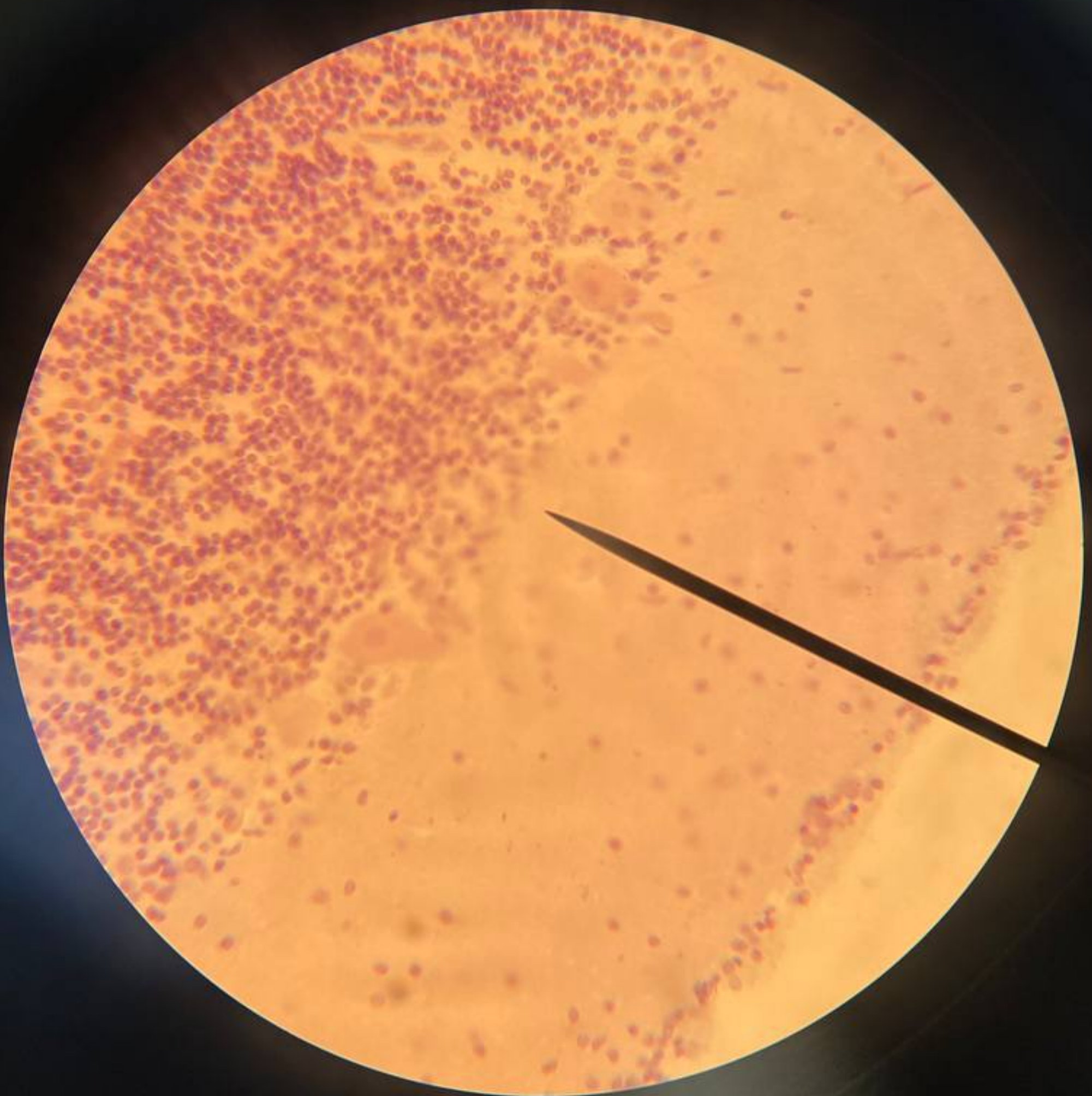

t.me/vision_gpmu_bot

Мозжечок

Окраска: гематоксилин -
эозин

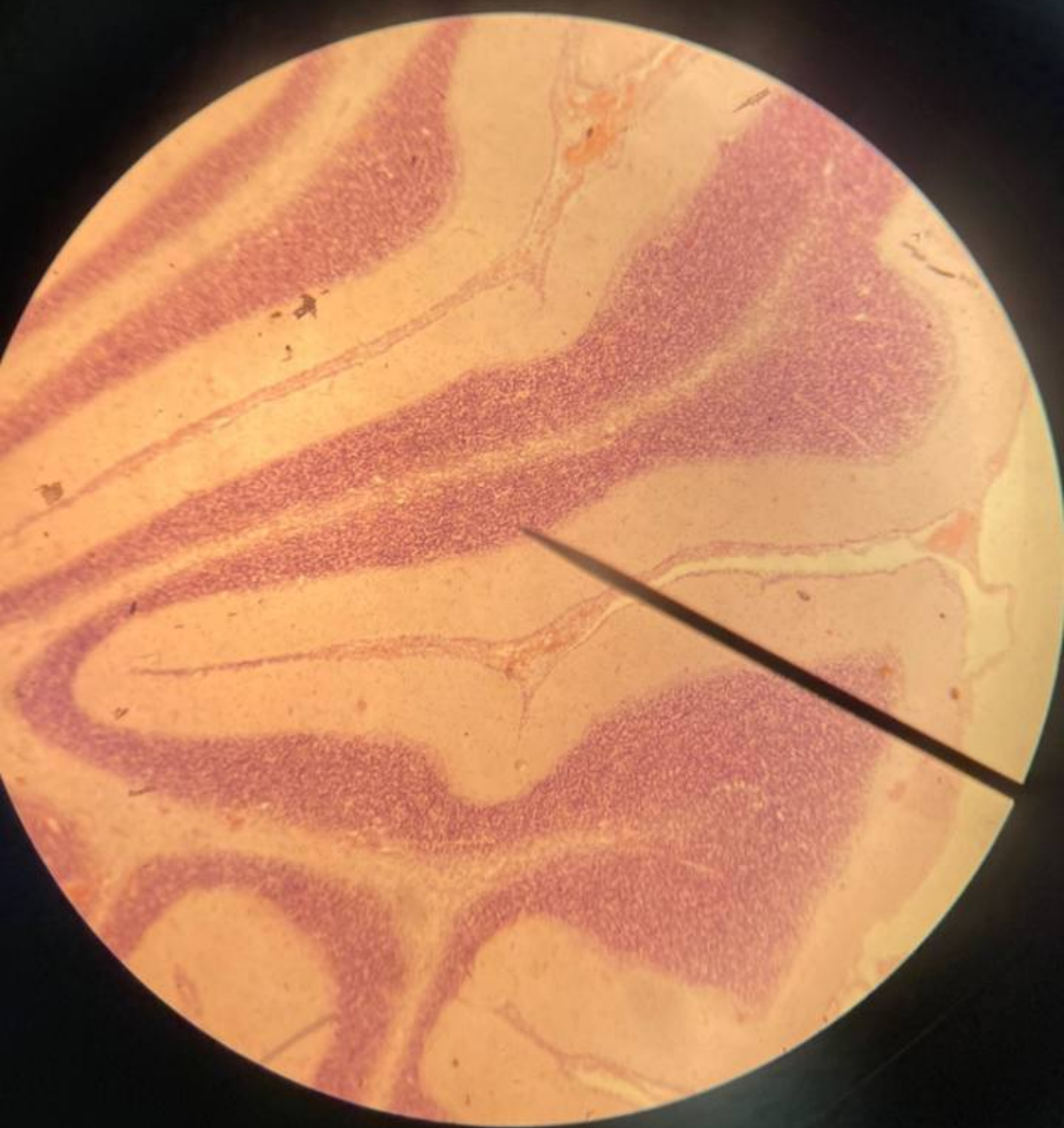

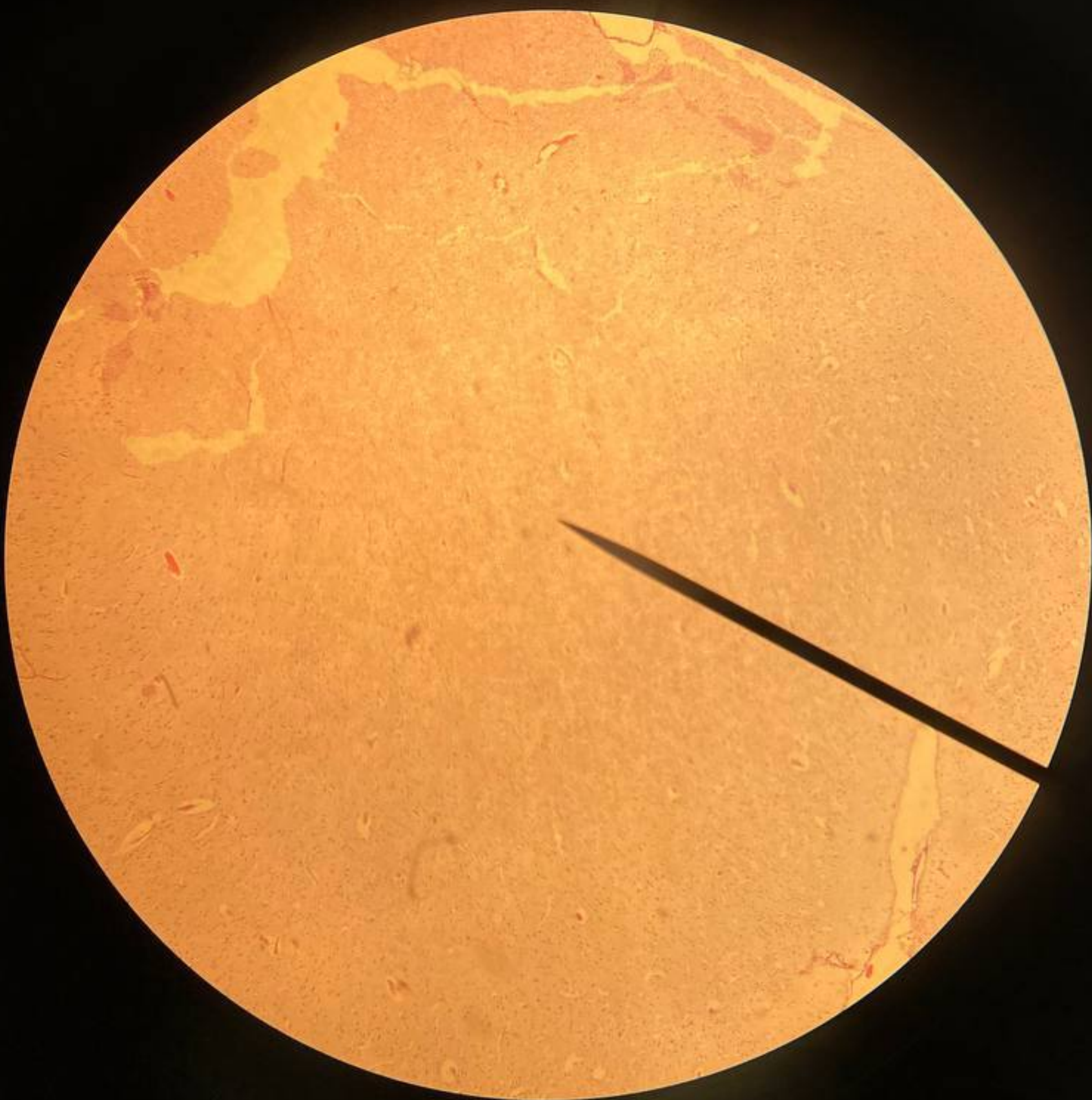

t.me/vision_gpmu_bot





t.me/vision_gpmu_bot



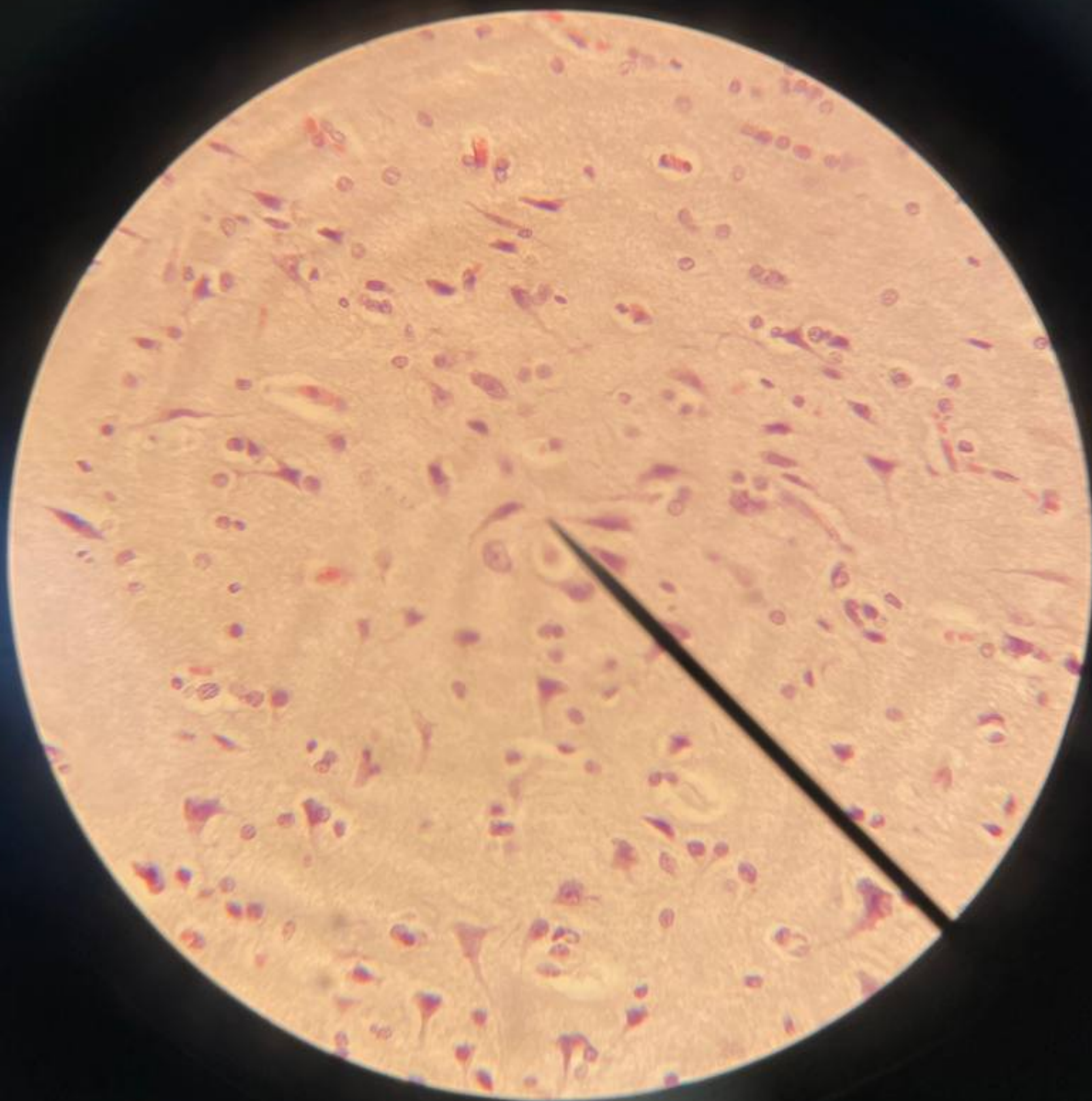

Спинной мозг (окраска нитрат серебра)



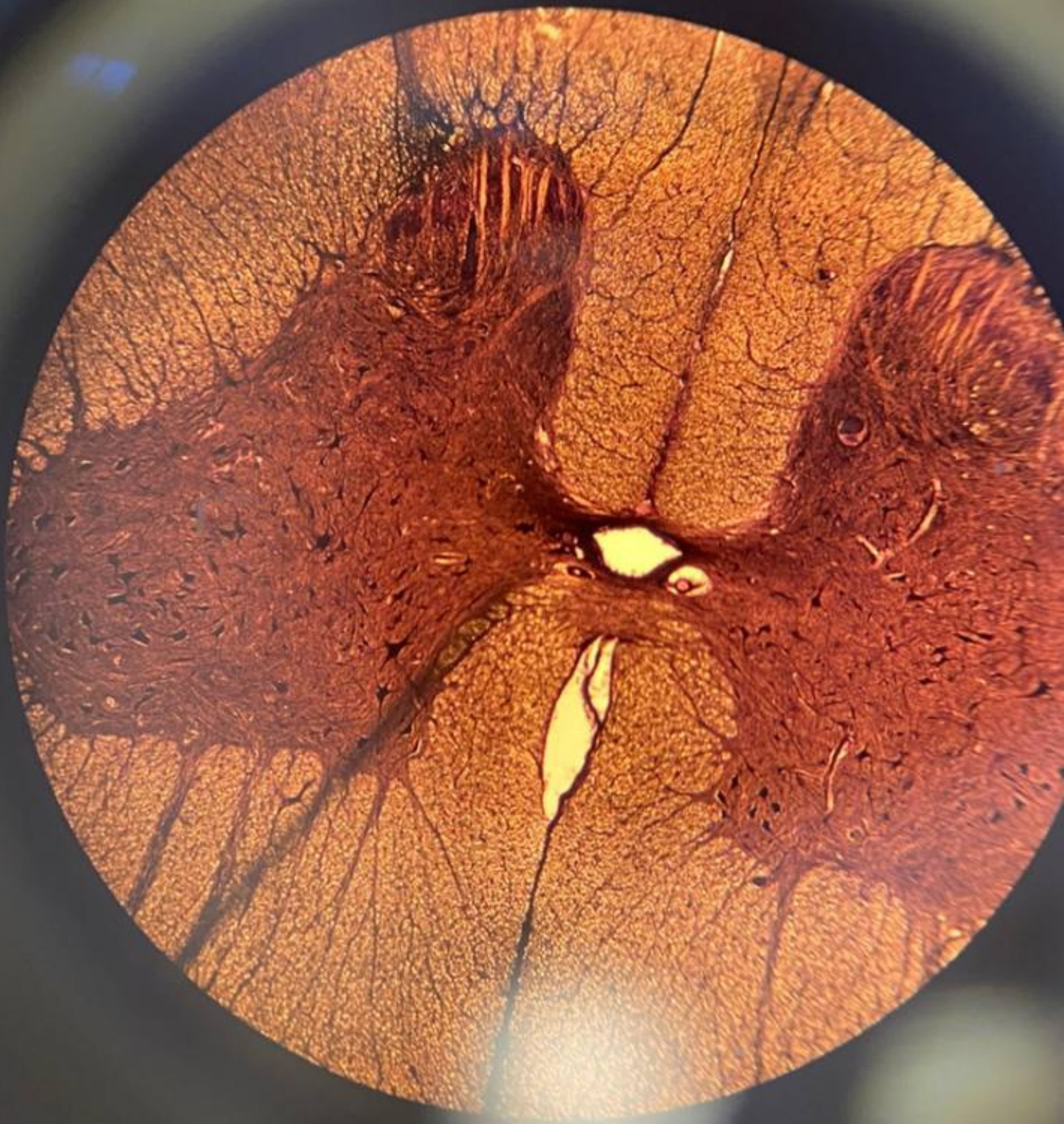

Кора полушарий
Окраска: ГЭ



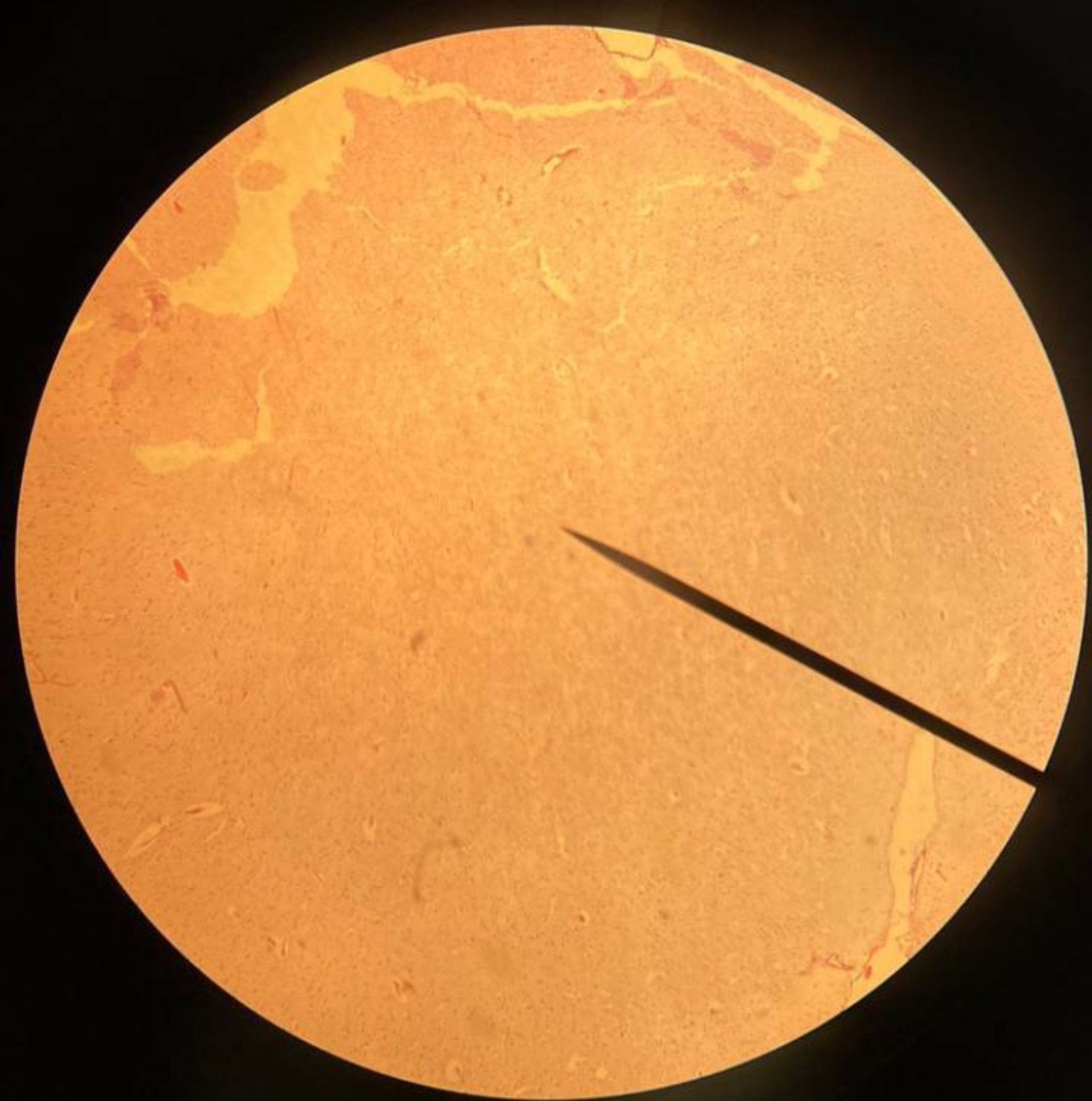

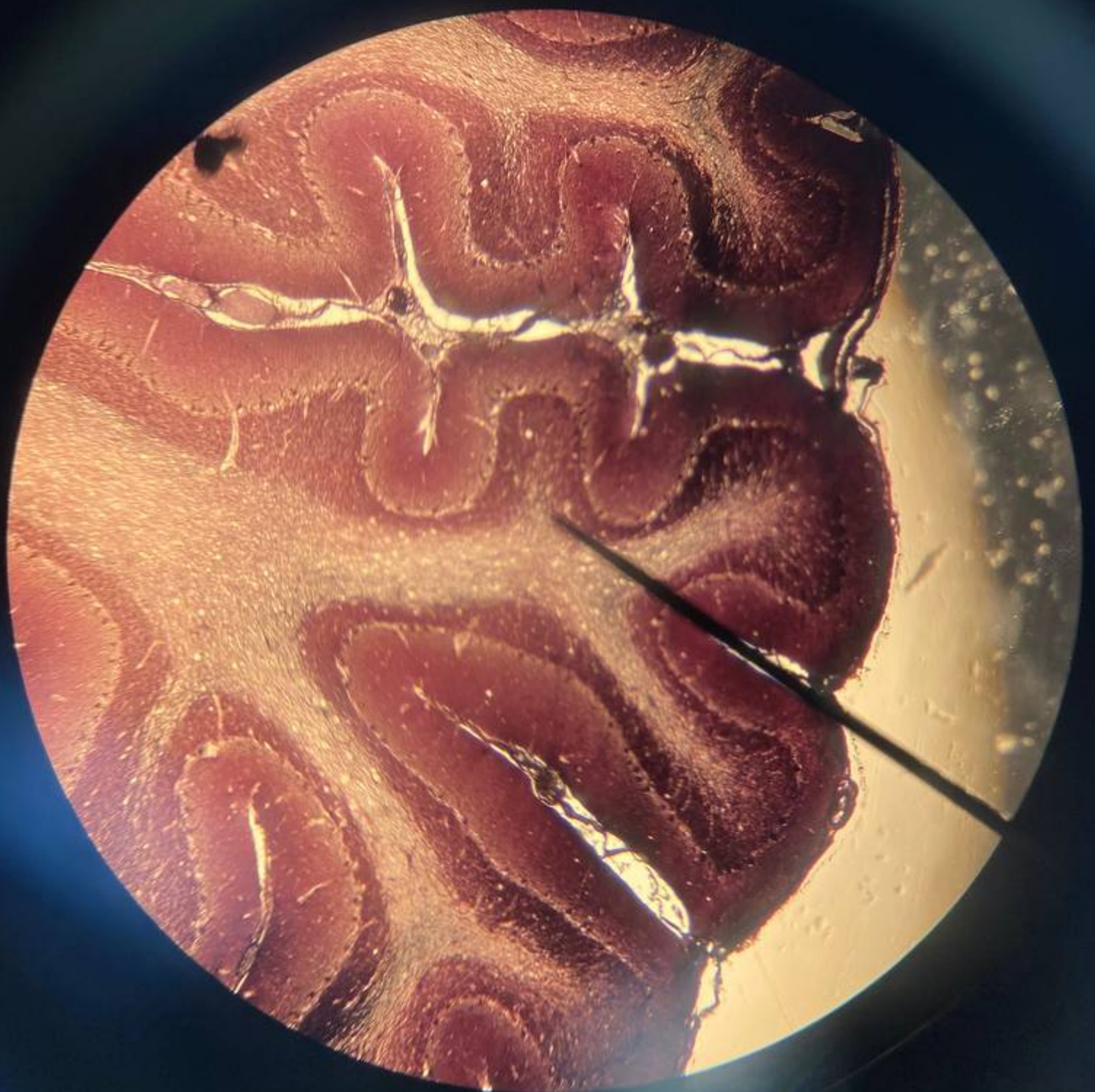

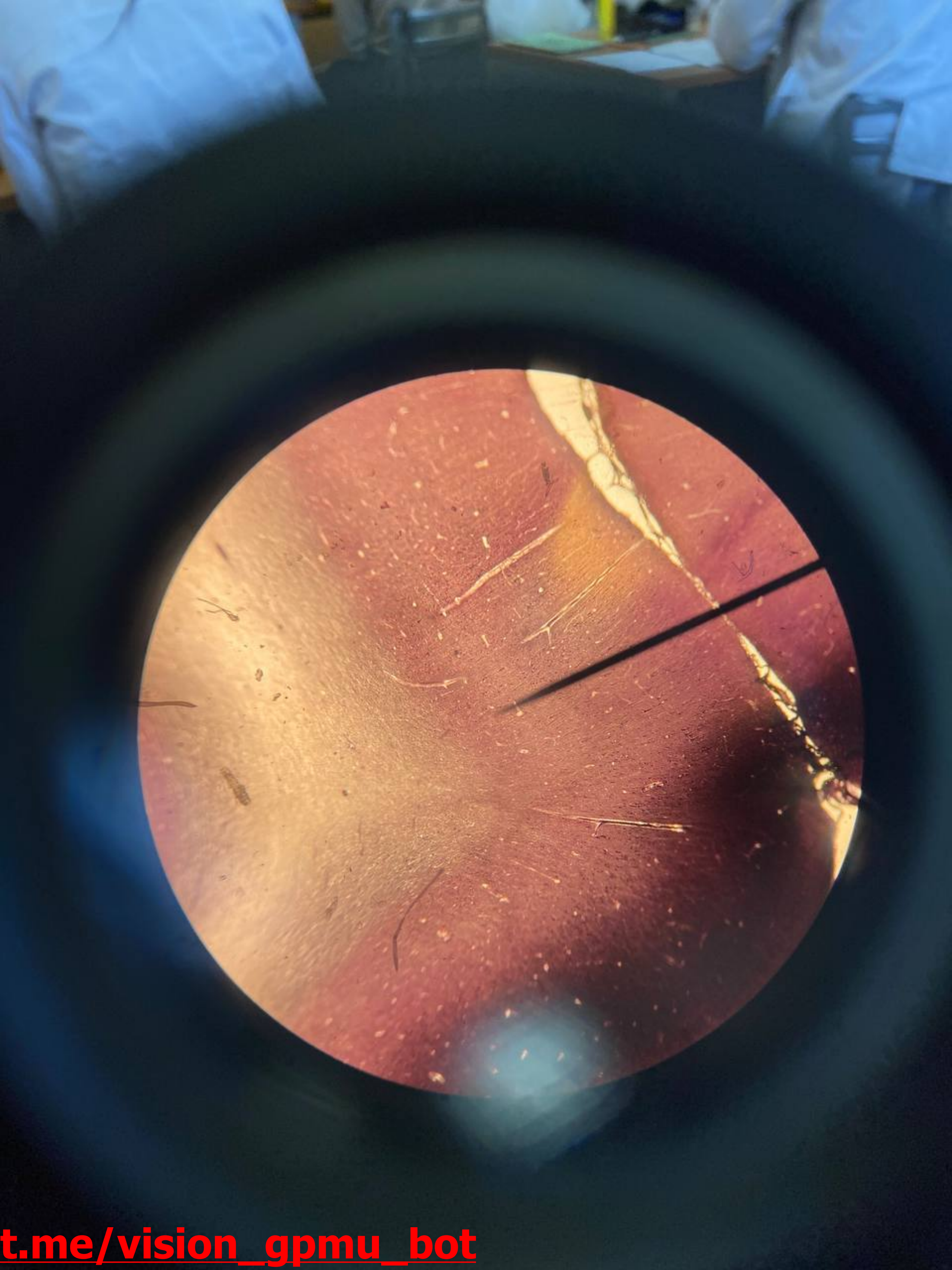

t.me/vision_gpmu_bot



t.me/vision_gpму_bot



t.me/vision_gpmu_bot

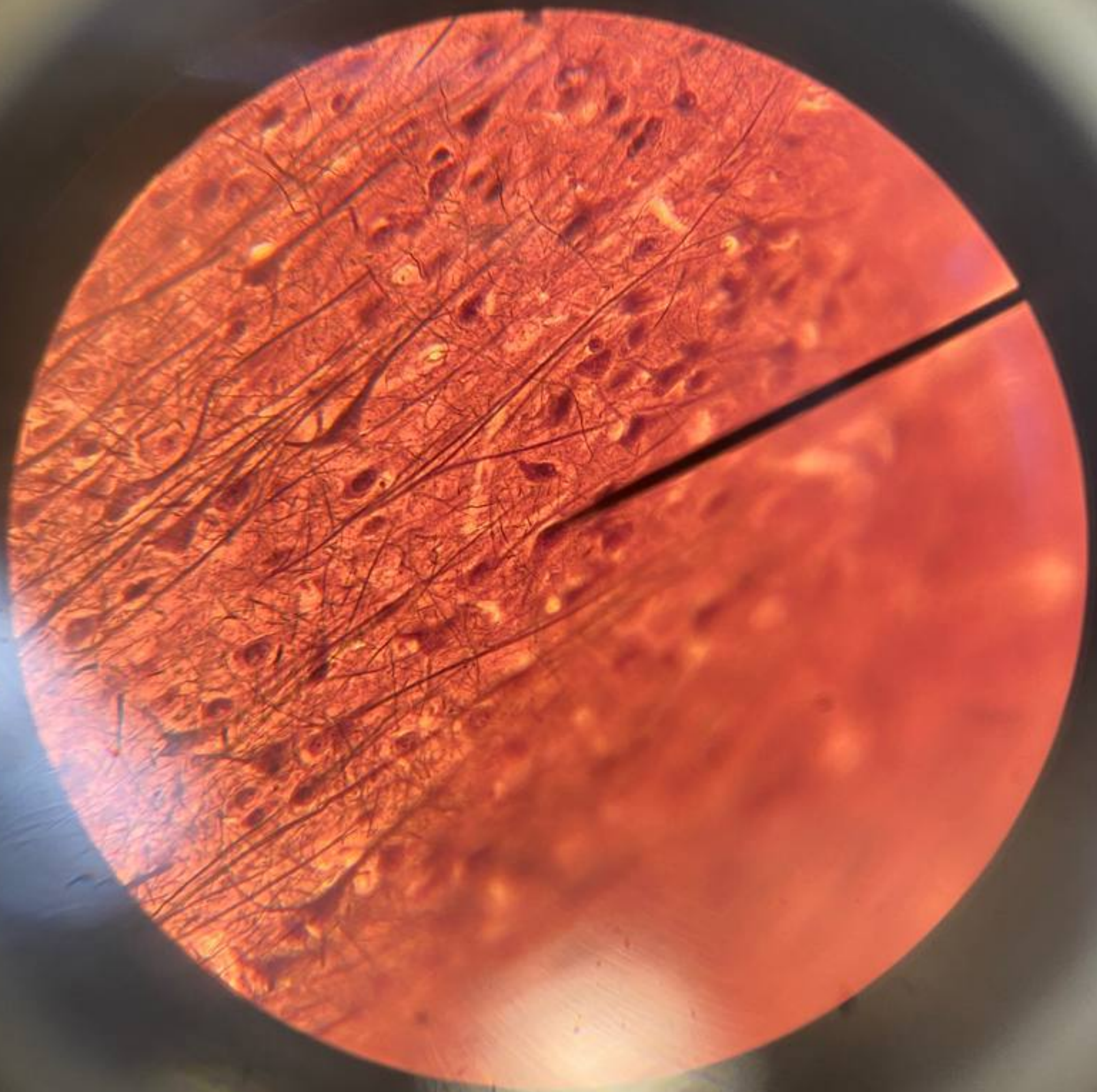

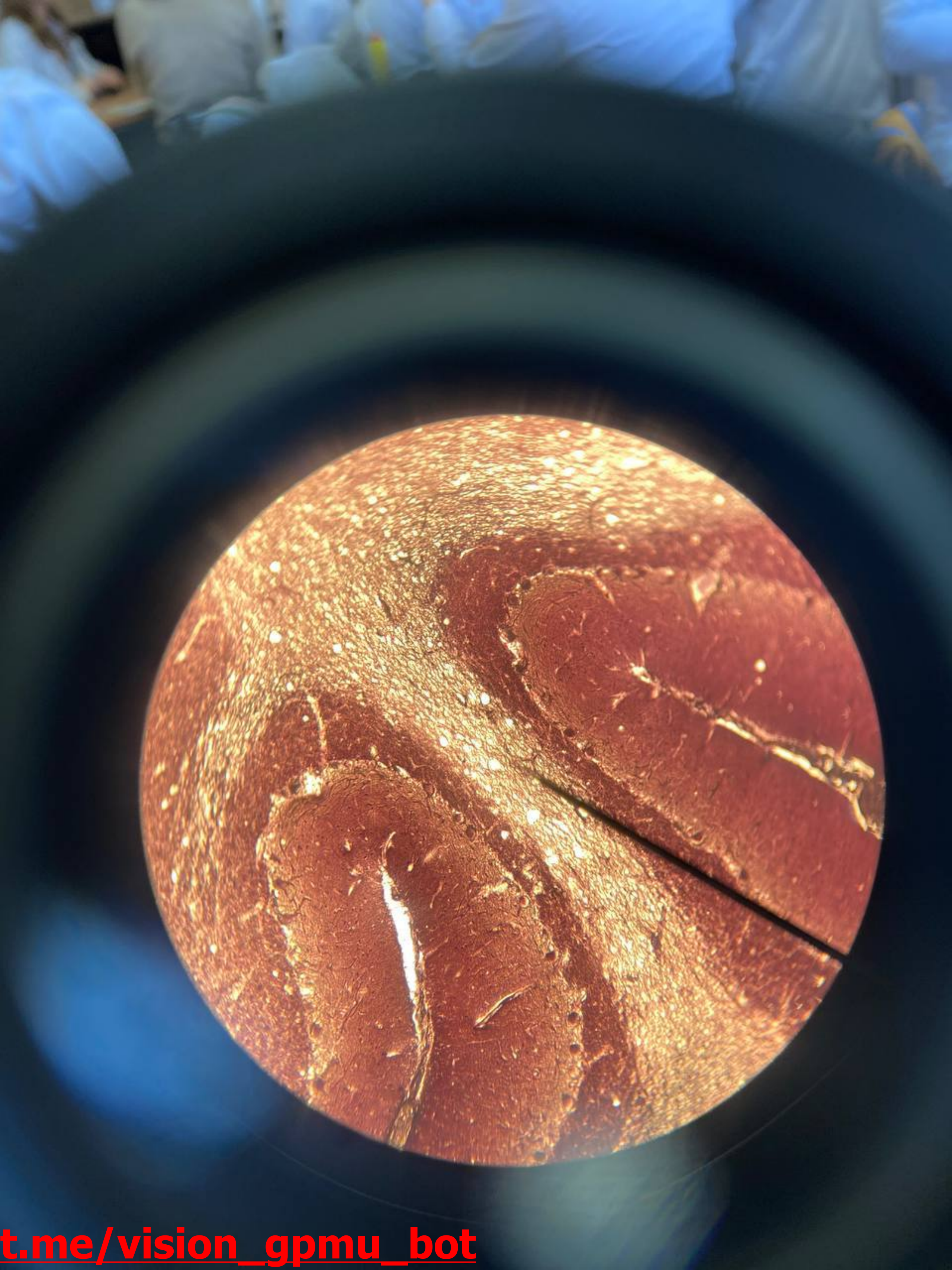

t.me/vision_gpmu_bot







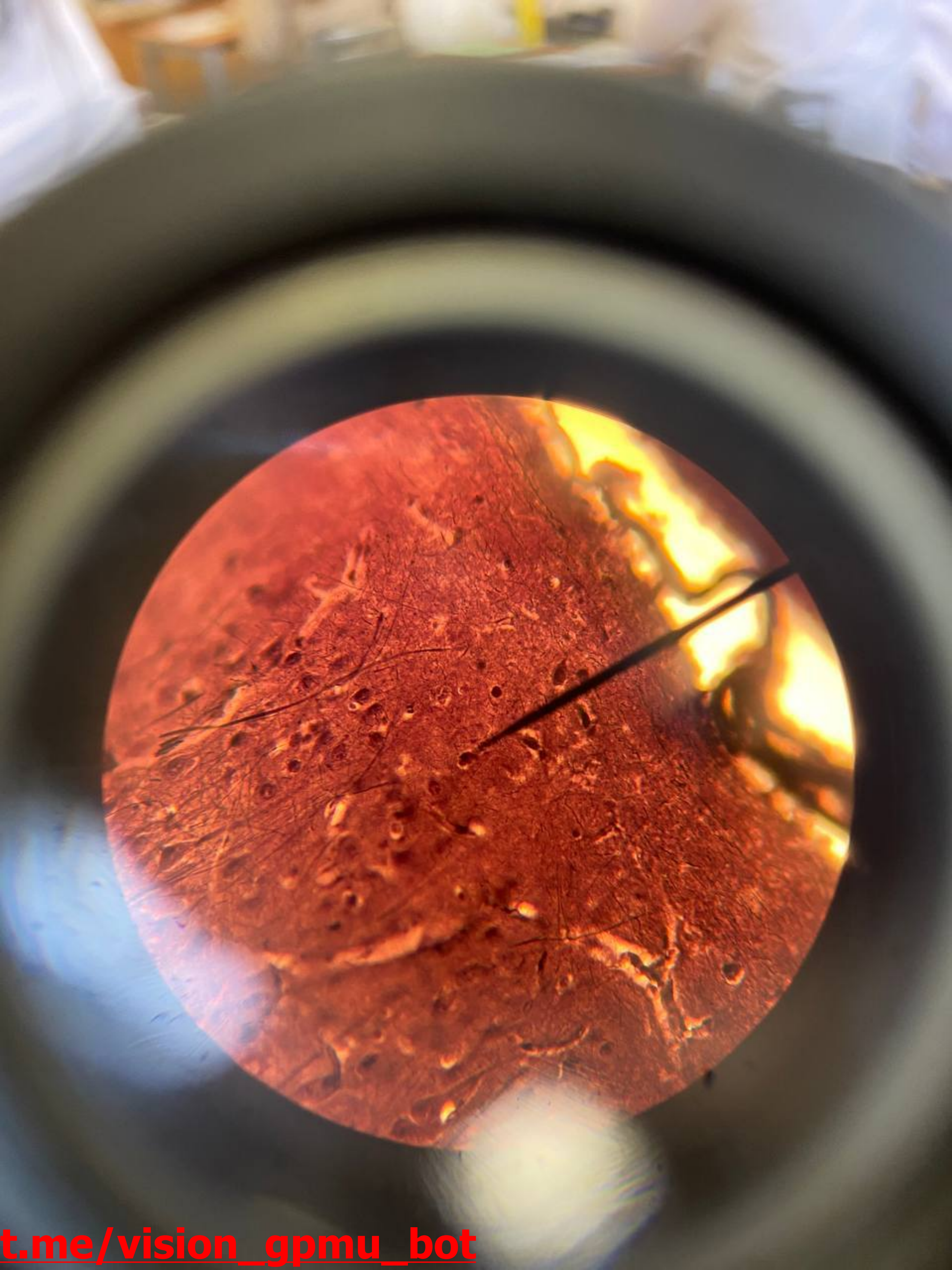

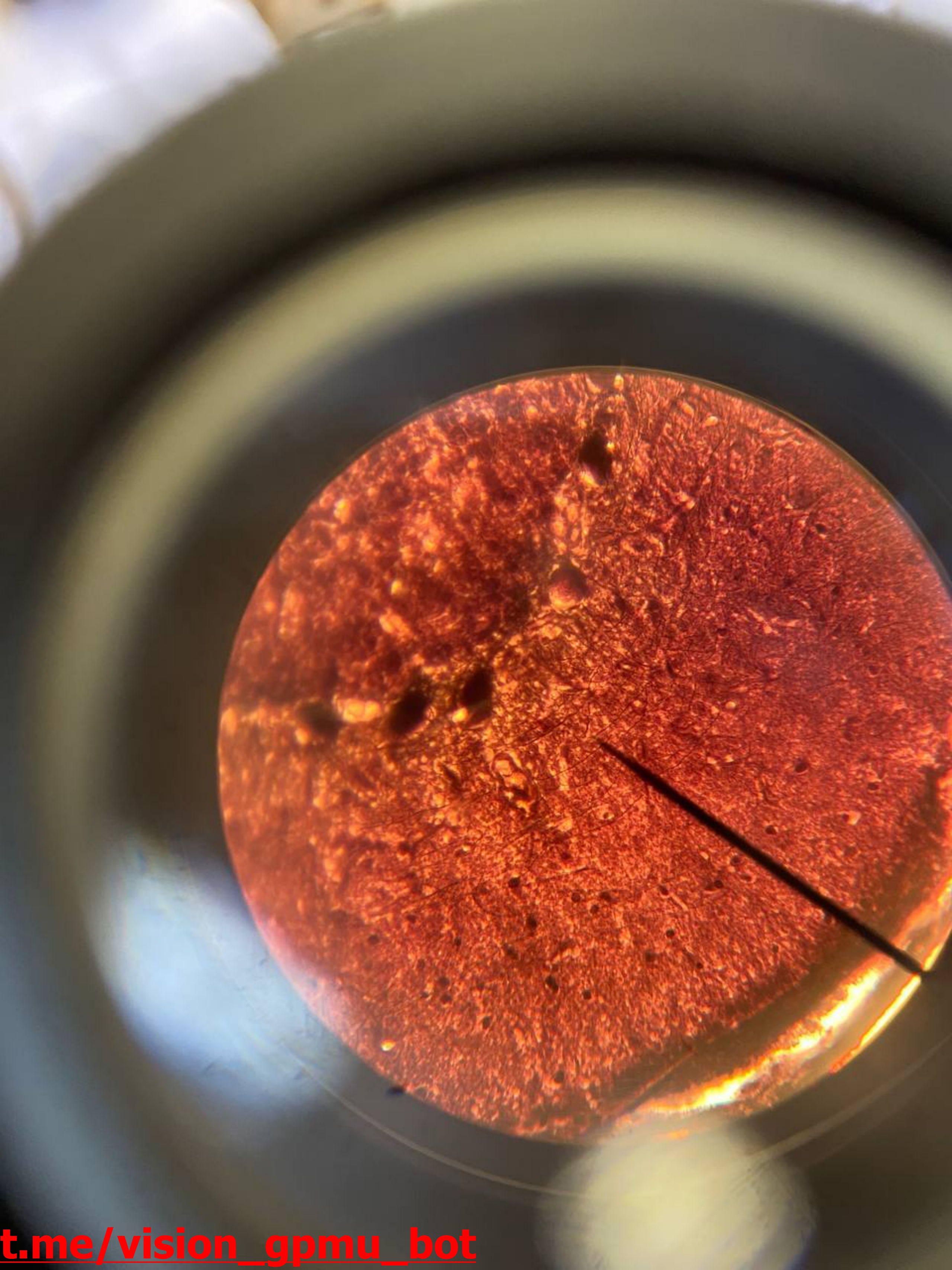

t.me/vision_gpmu_bot

Мозжечок
Окраска: азотнокислое
серебро







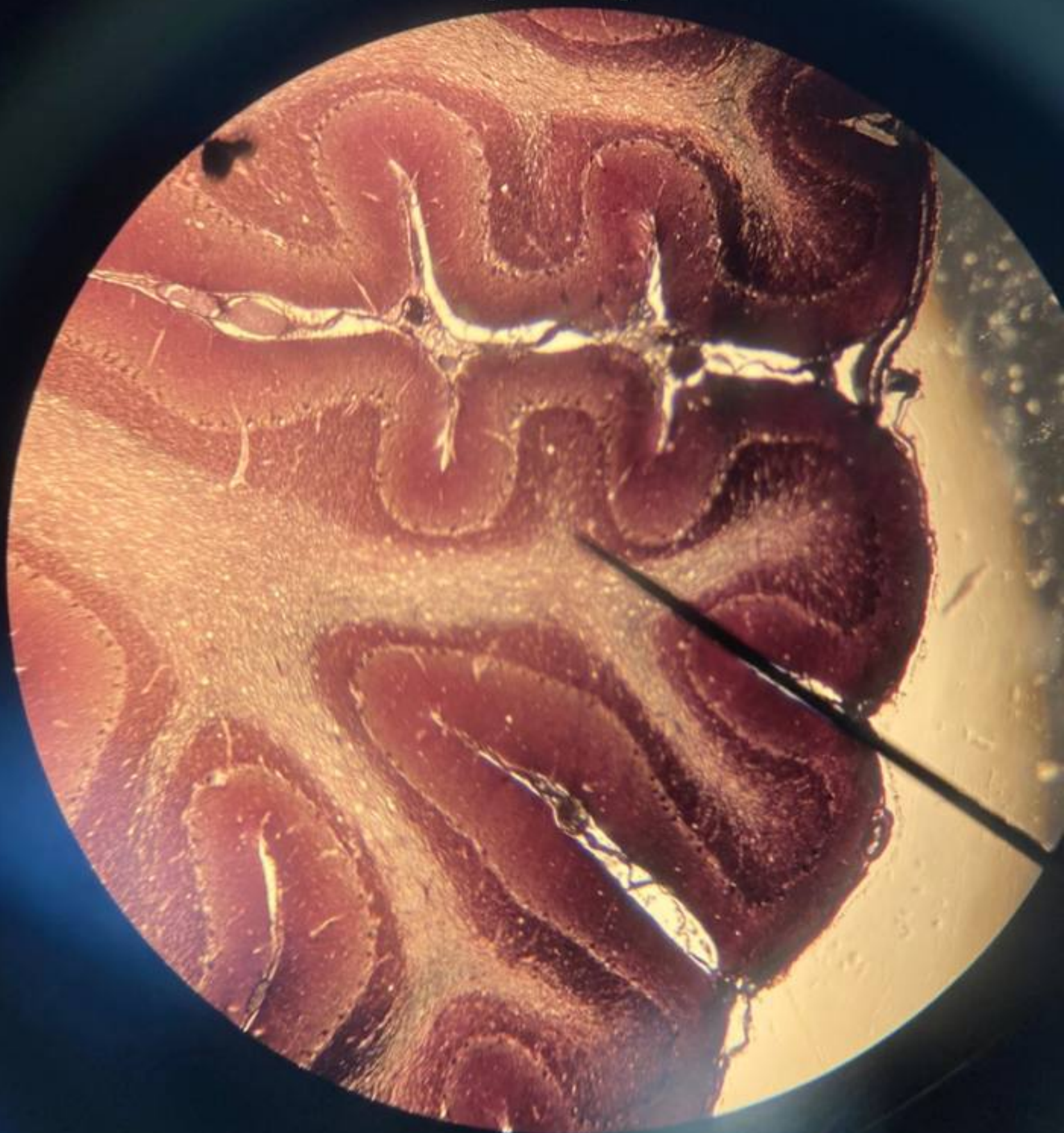

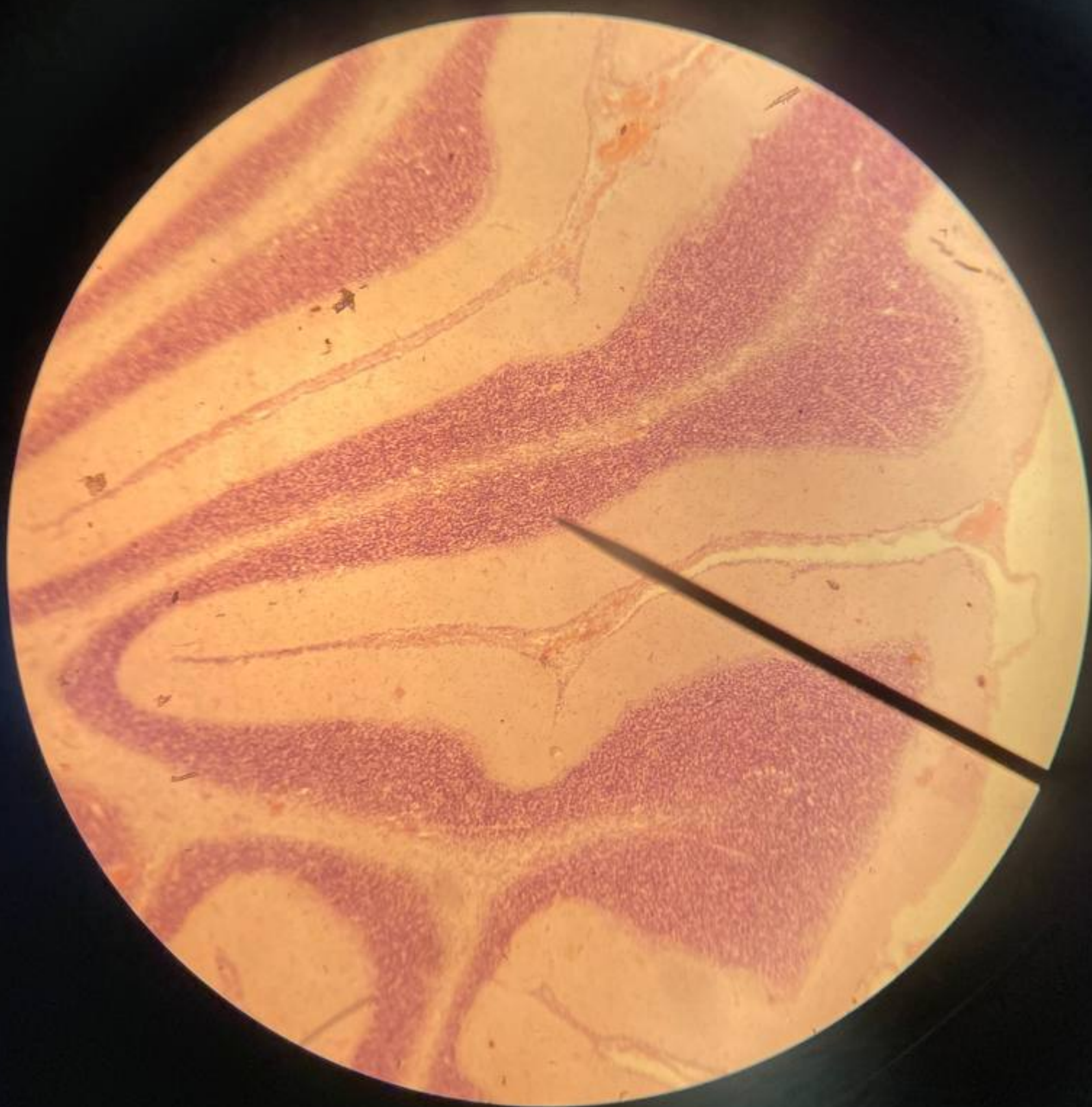

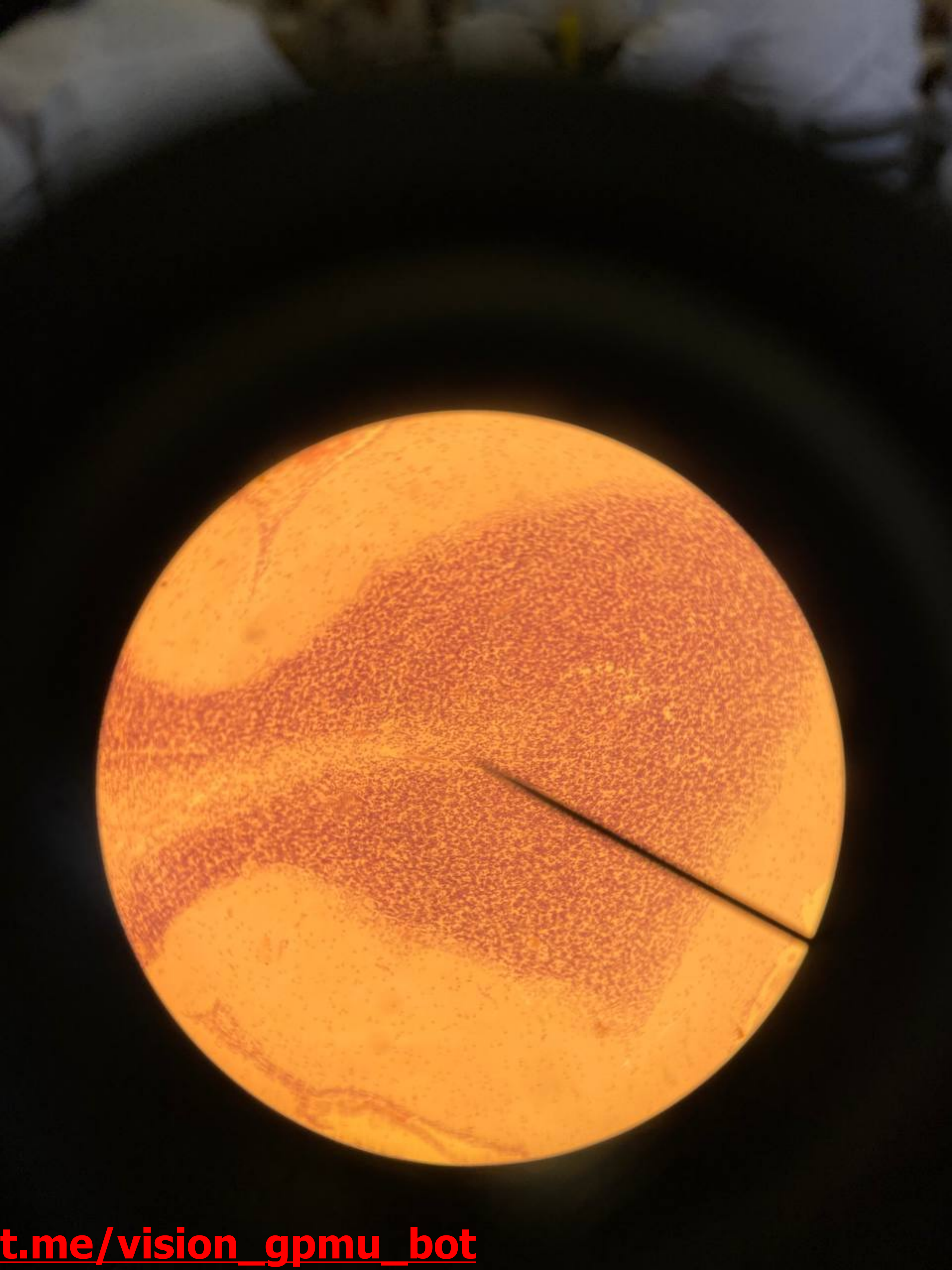

t.me/vision_gpmu_bot



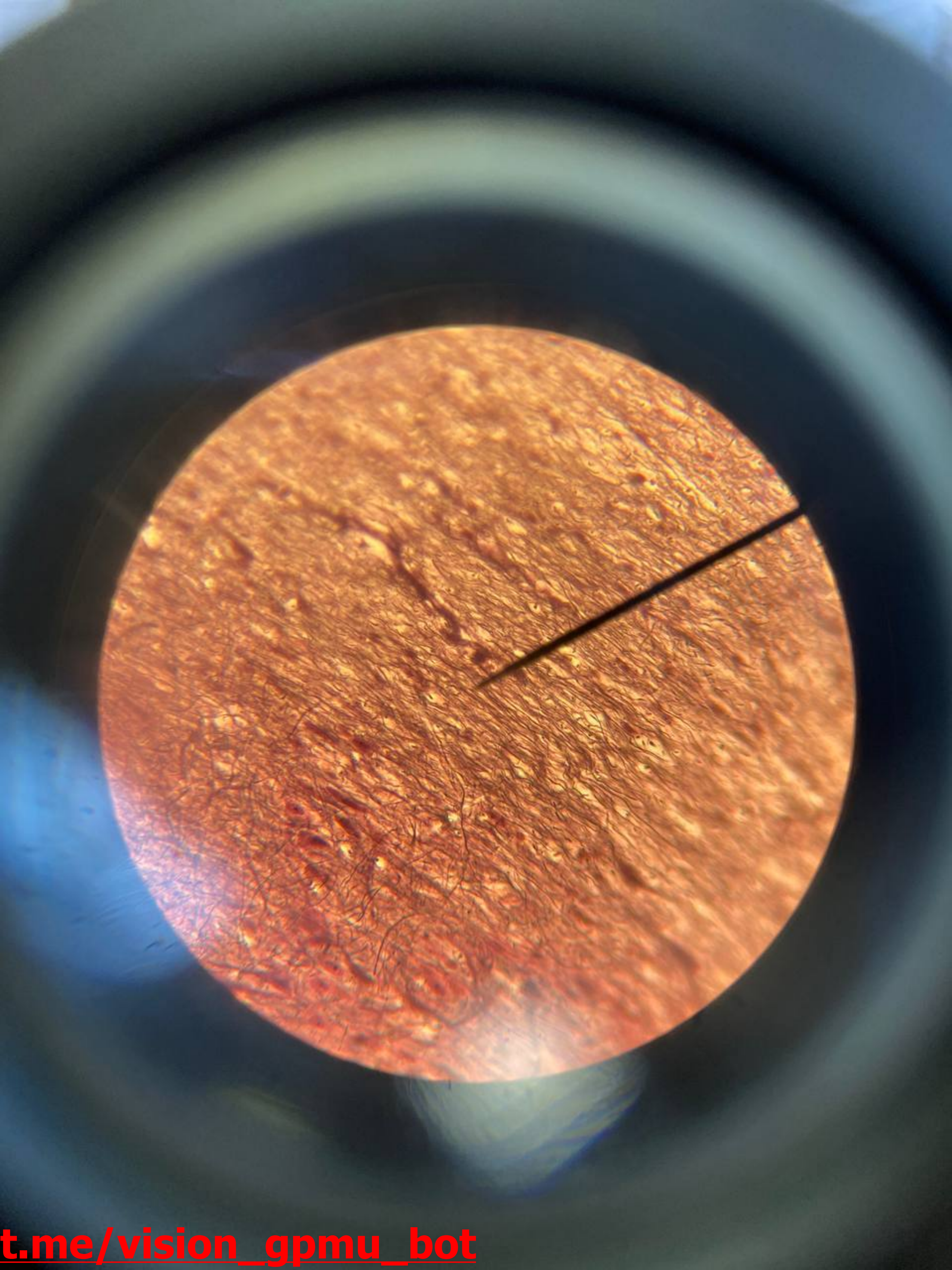

t.me/vision_gpmu_bot

Кора полушарии
Окраска: импрегнация
нитратом серебра



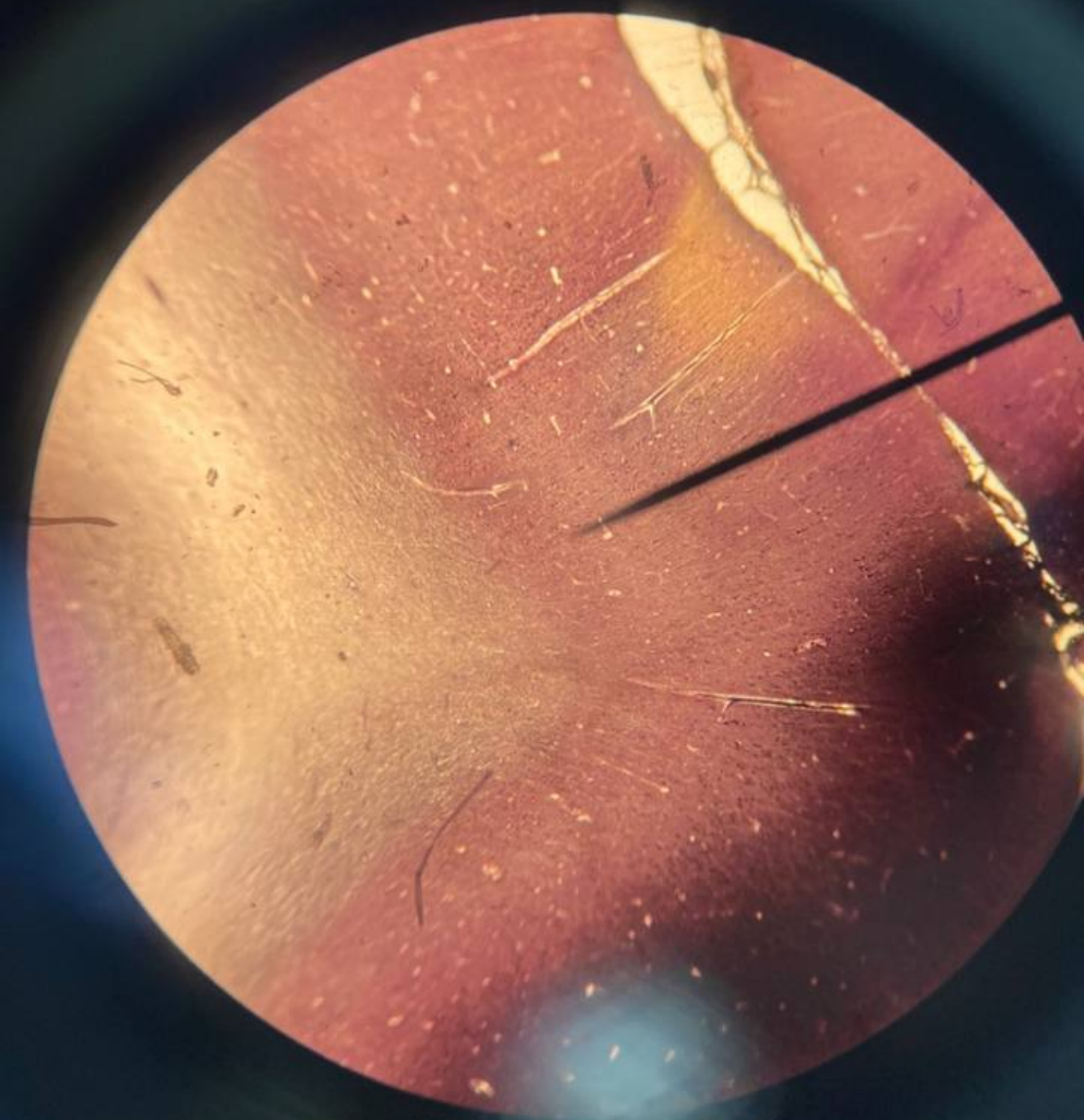

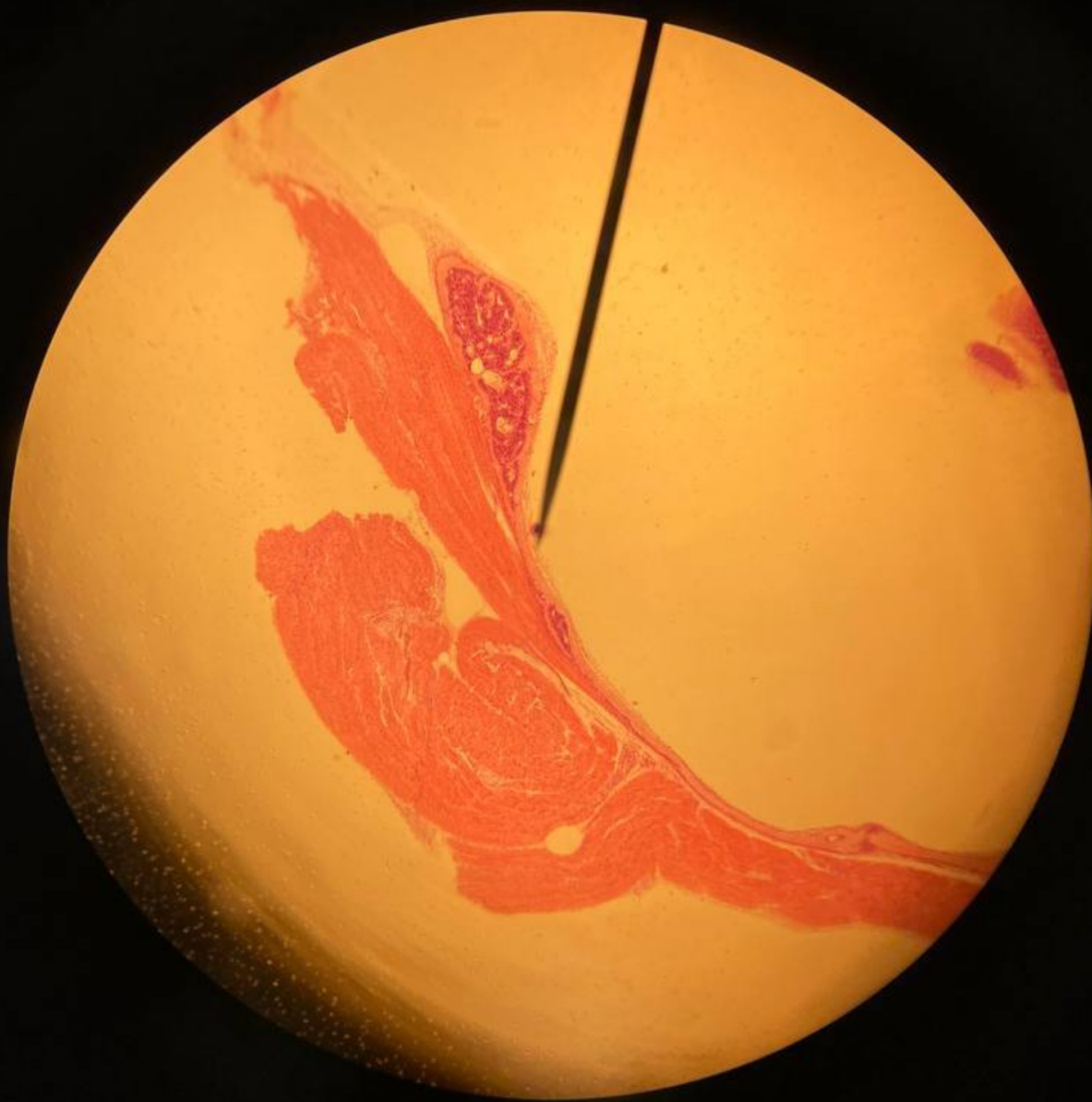

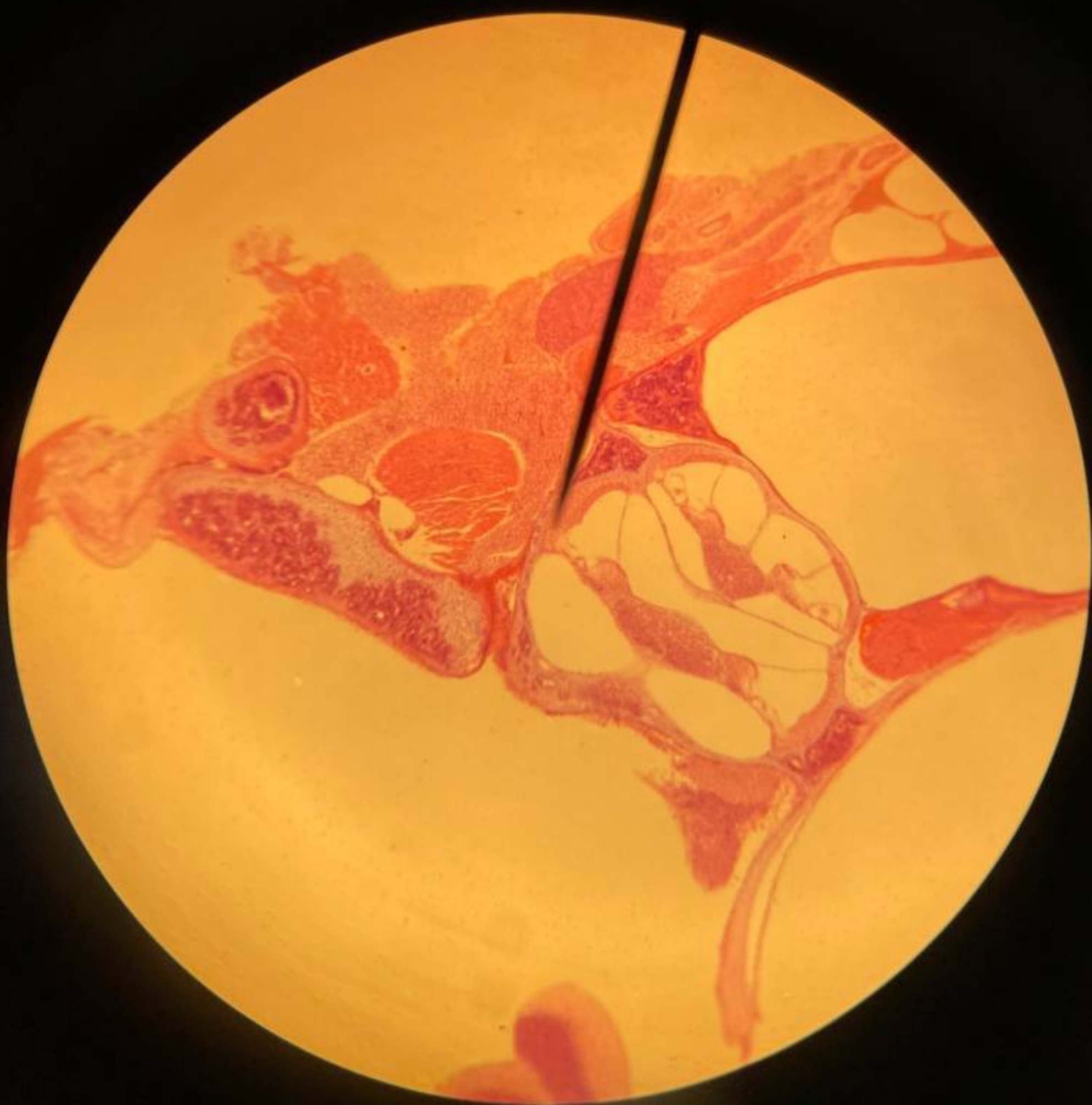



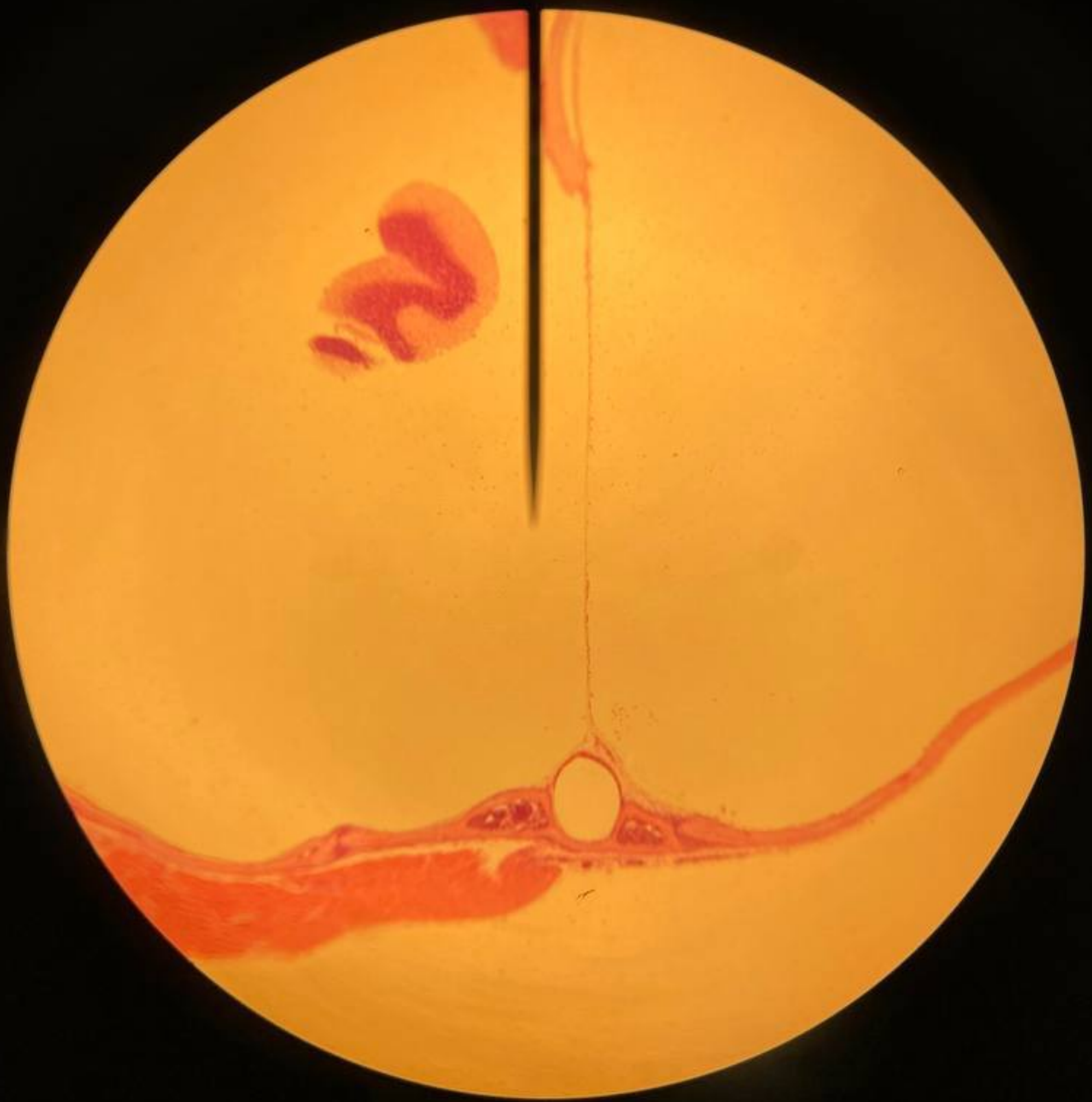

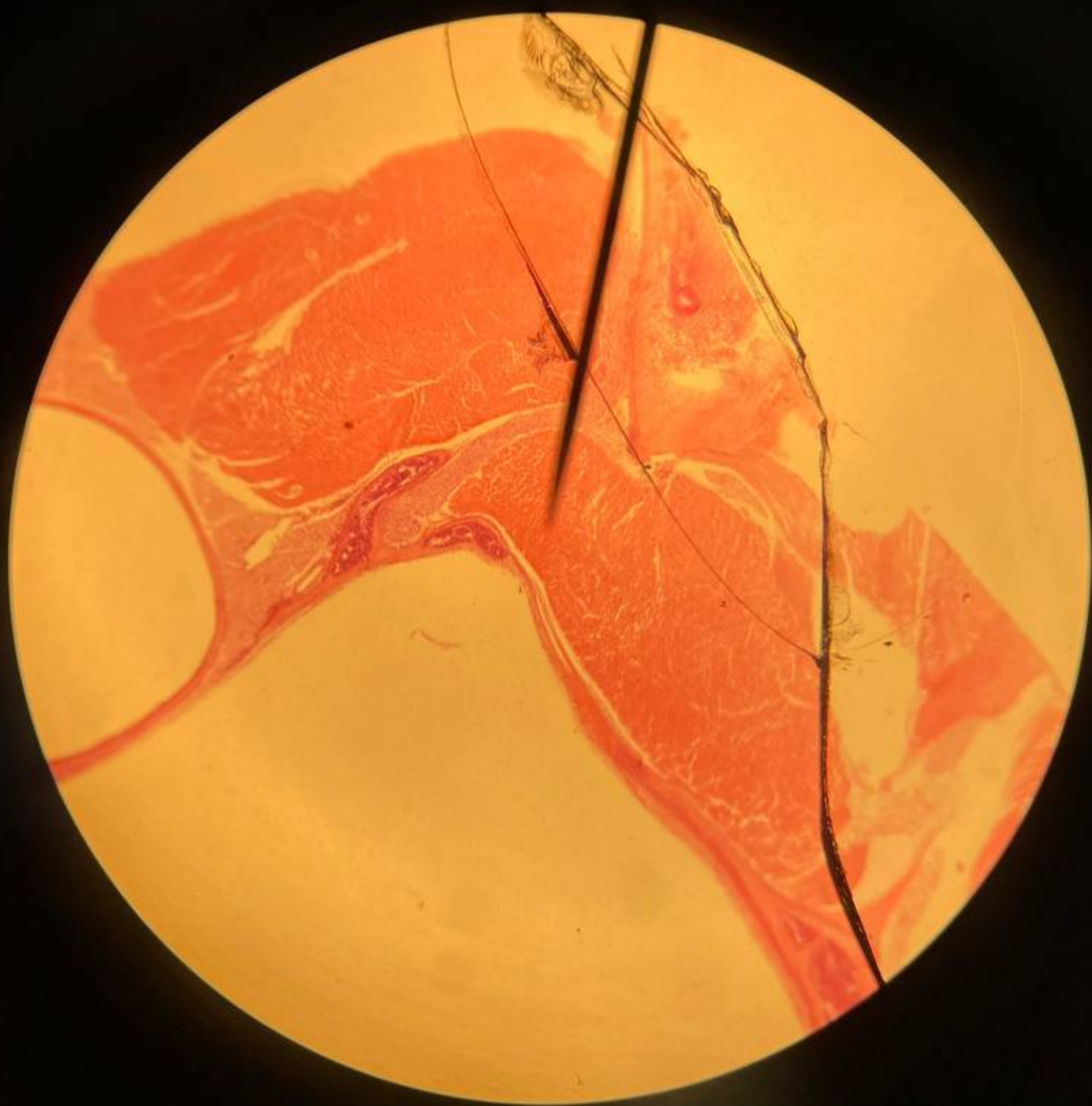

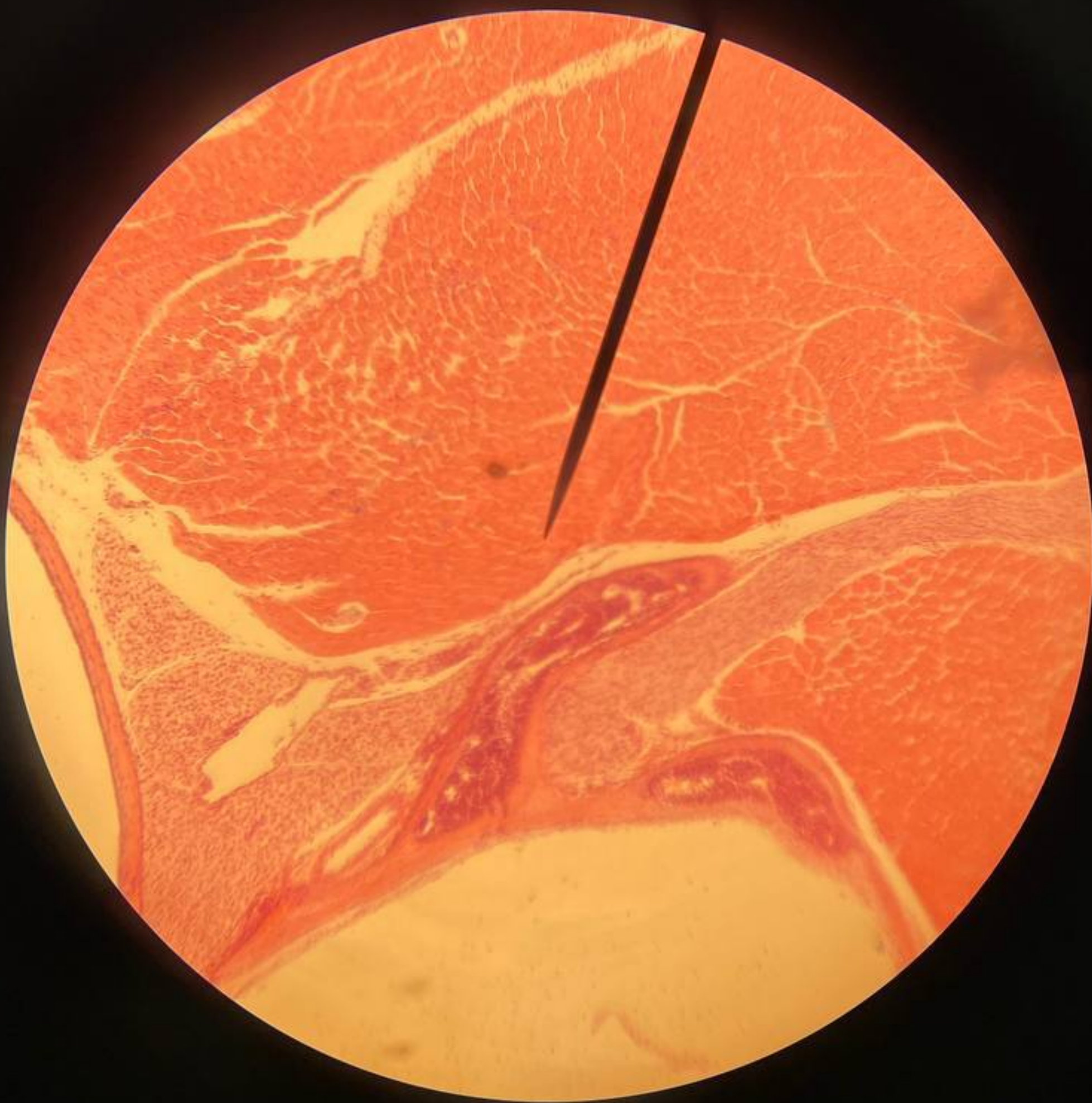

Внутренне ухо
Окаска:гэ
(Кортиев орган)



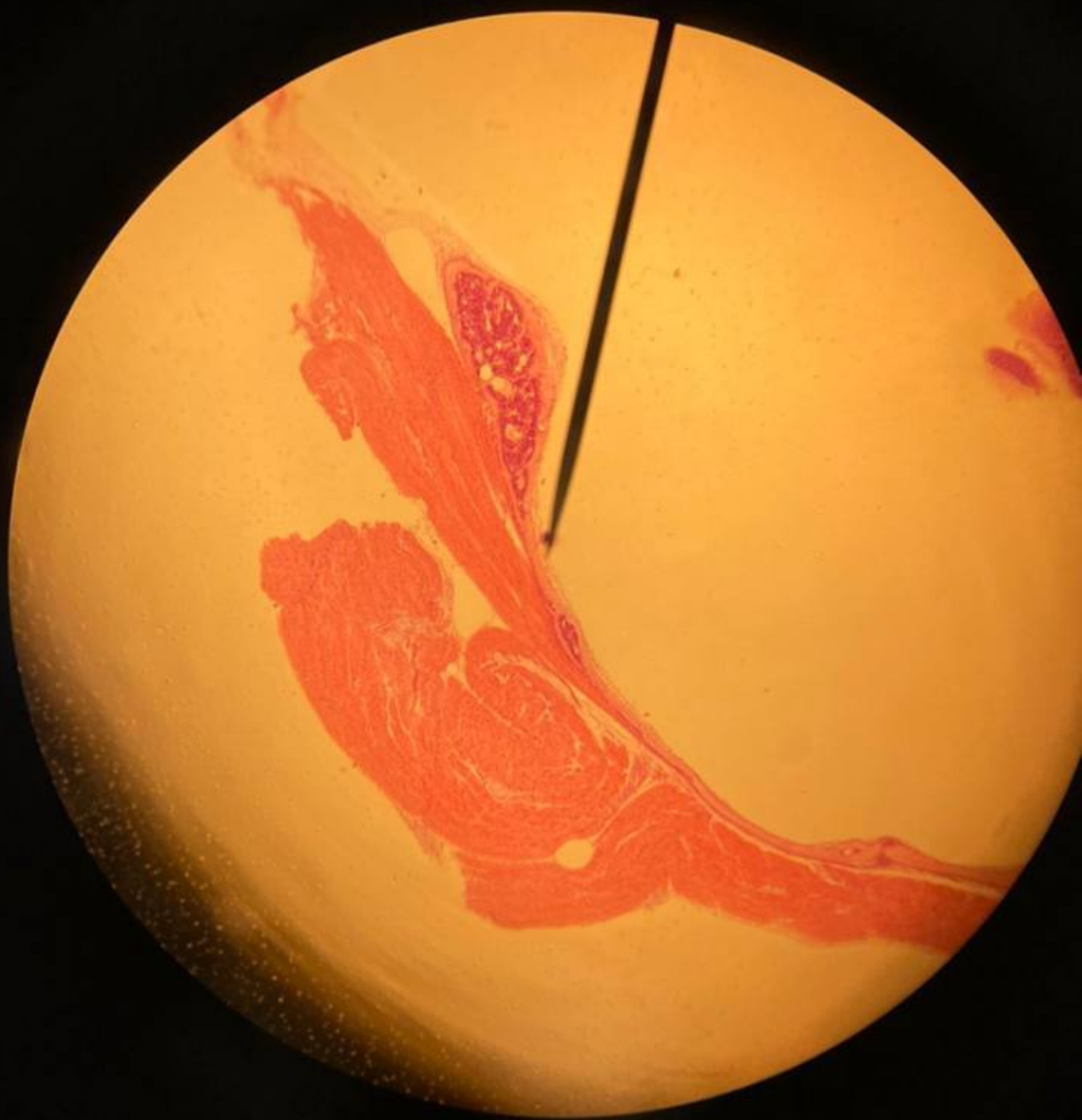

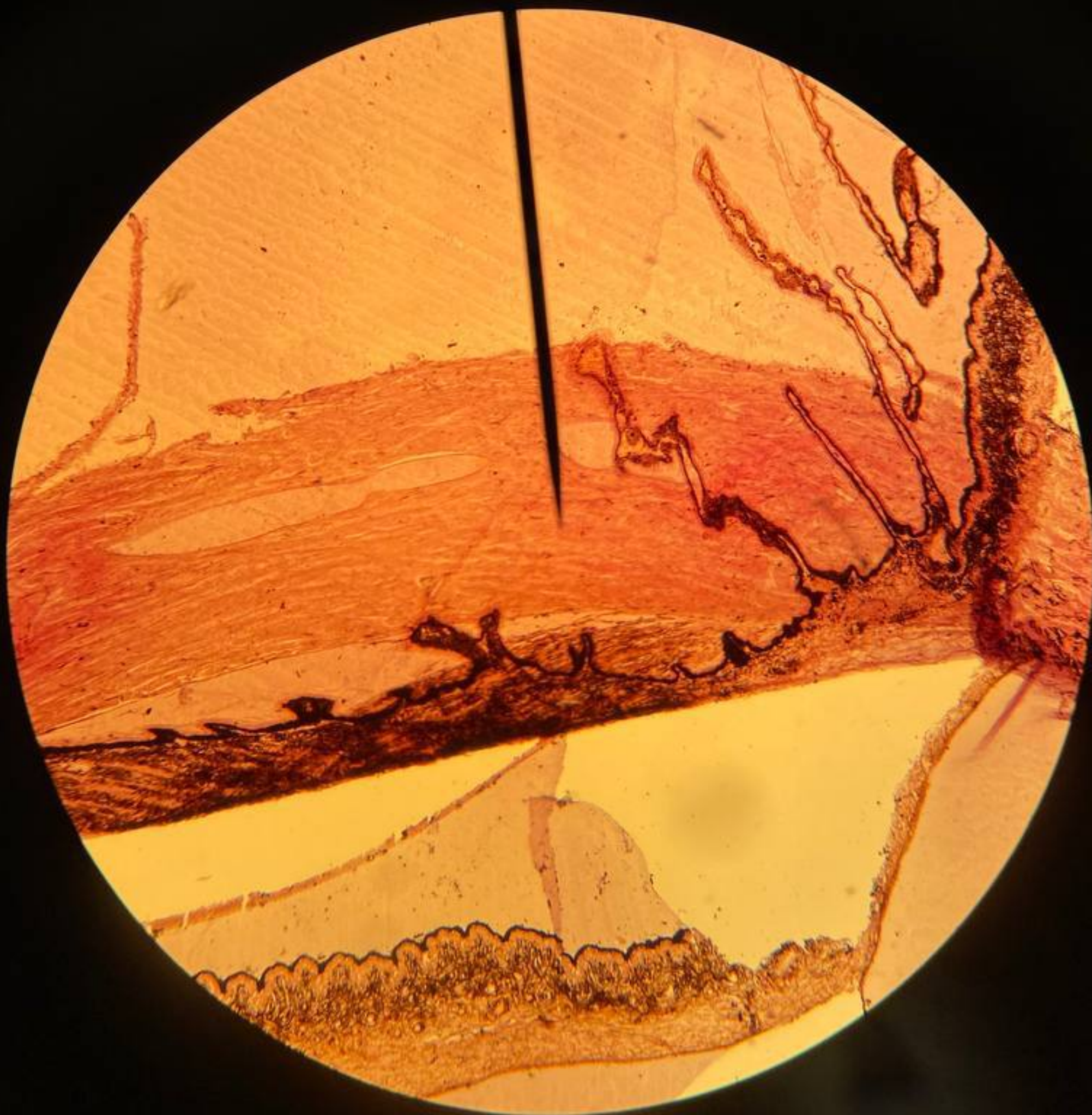

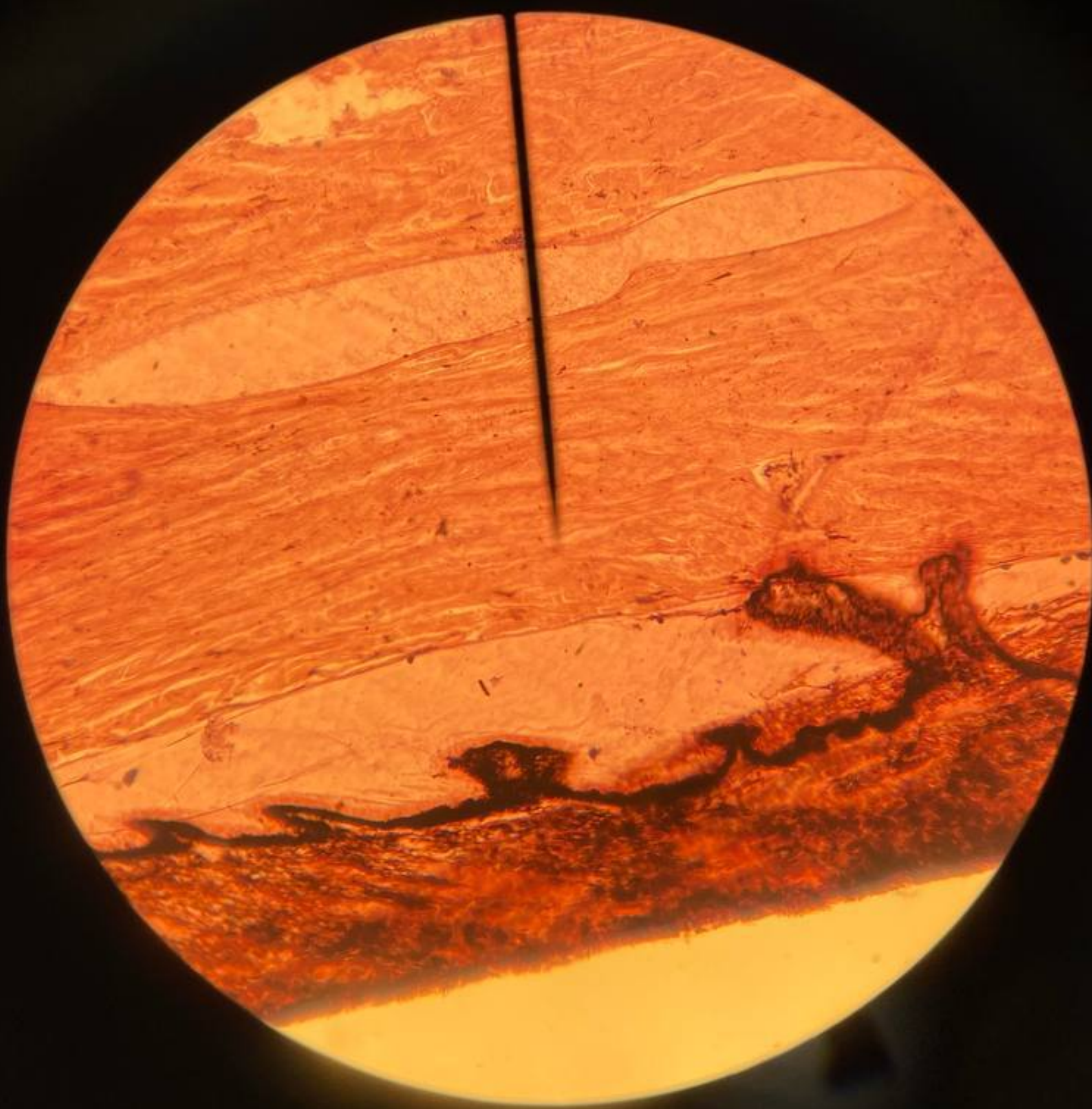

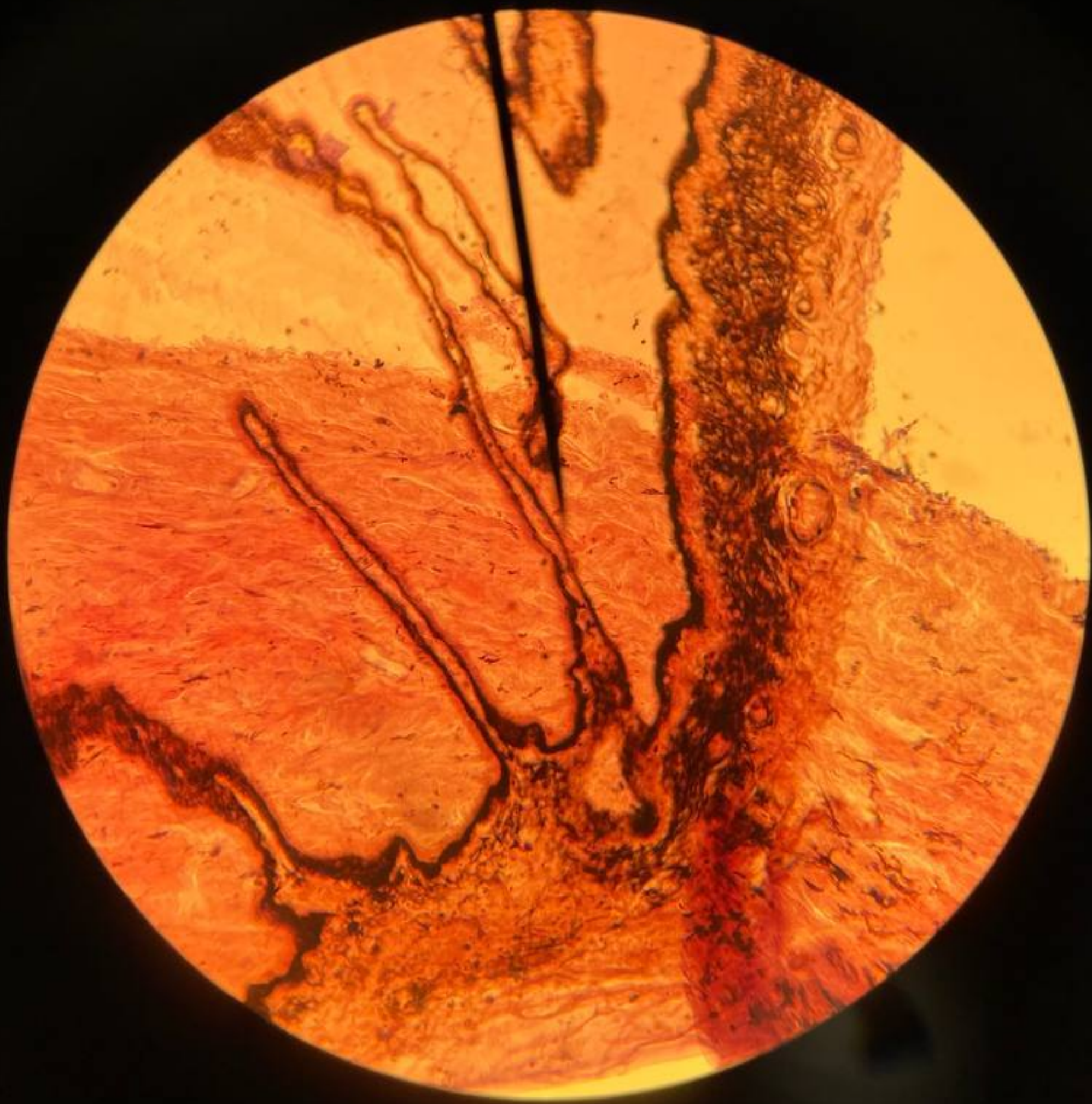

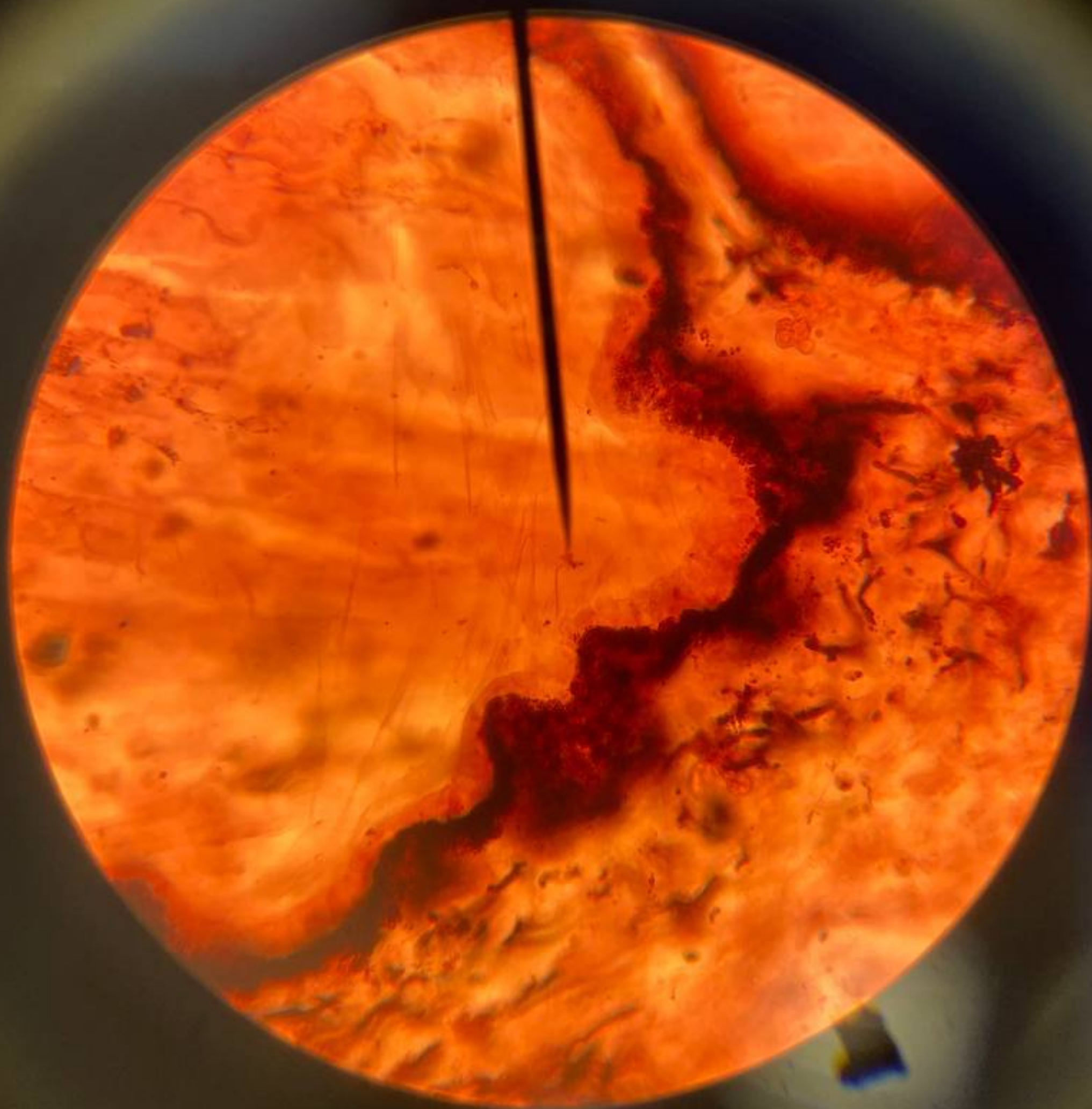

t.me/vision_gpmu_bot



t.me/vision_gpmu_bot

Угол глаза (гематоксилин-эозин)







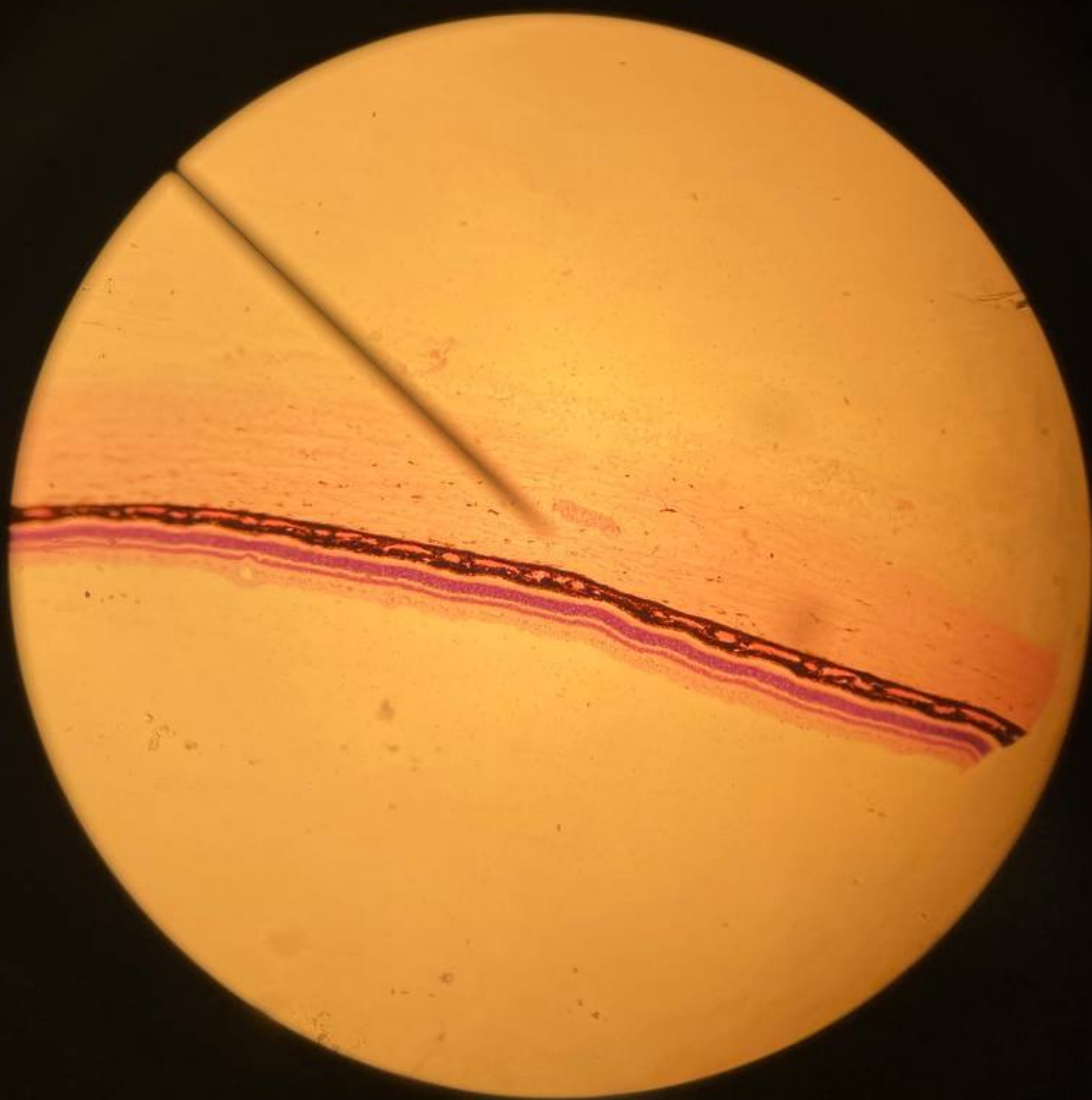

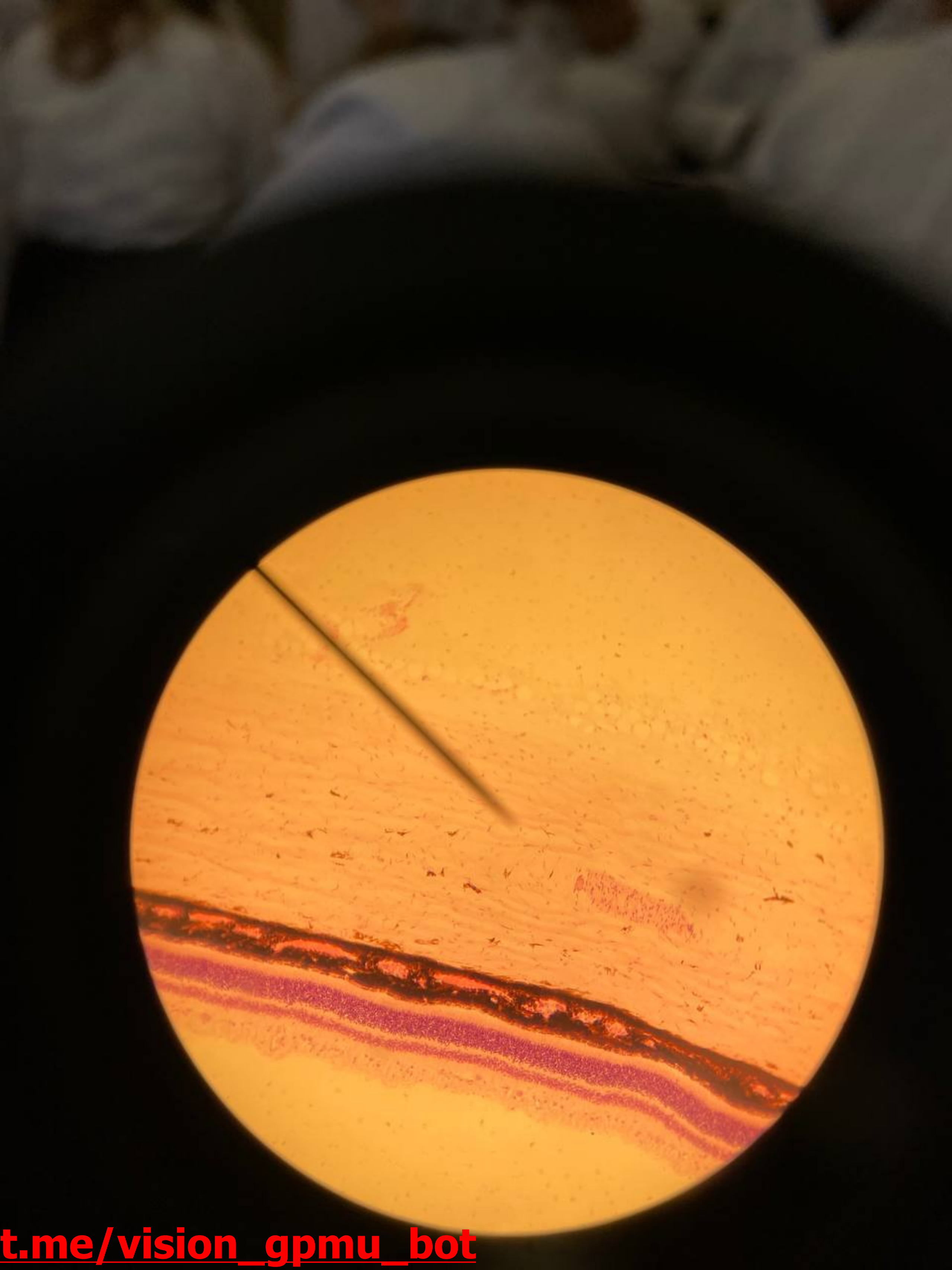

t.me/vision_gpmu_bot



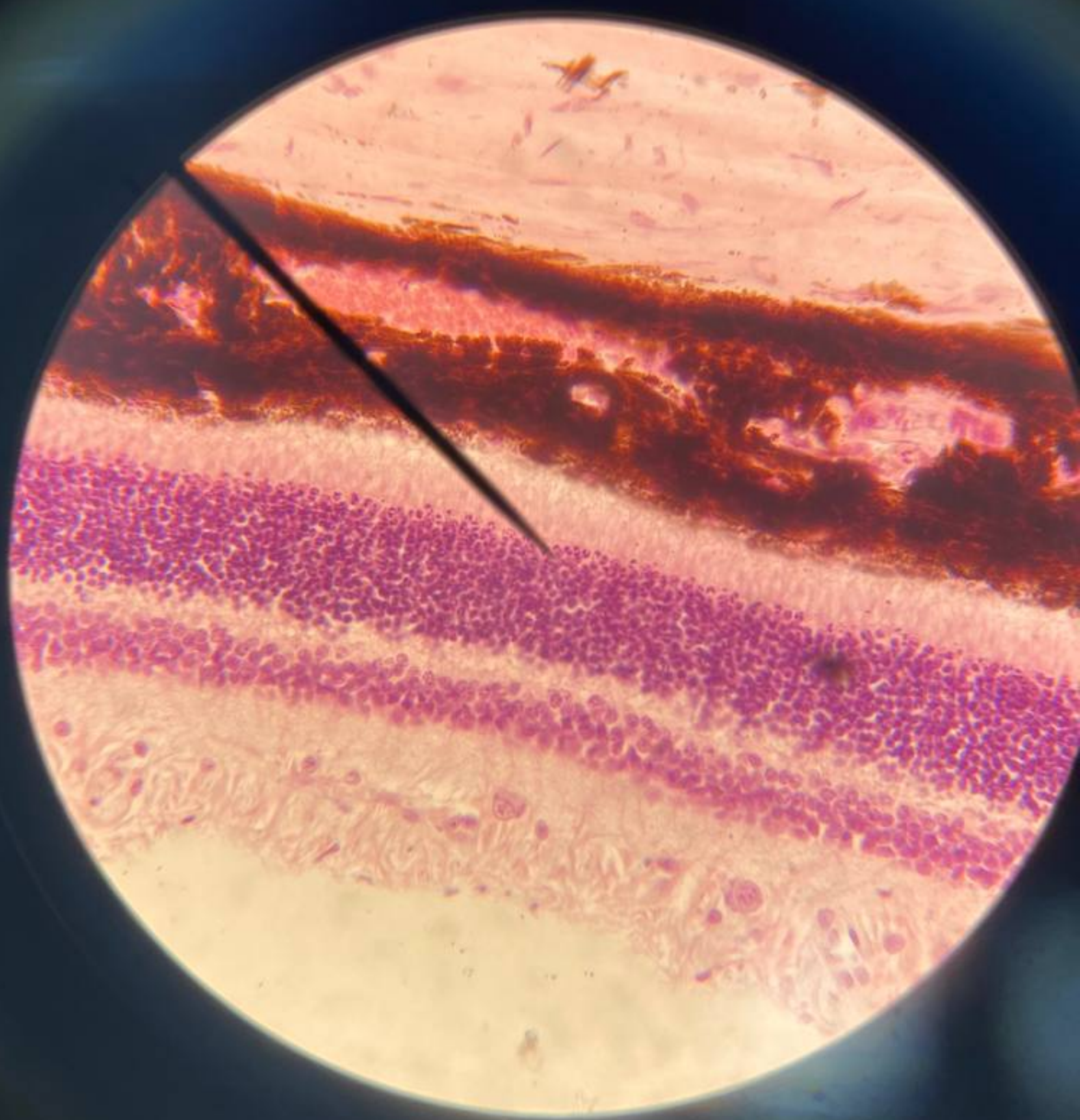

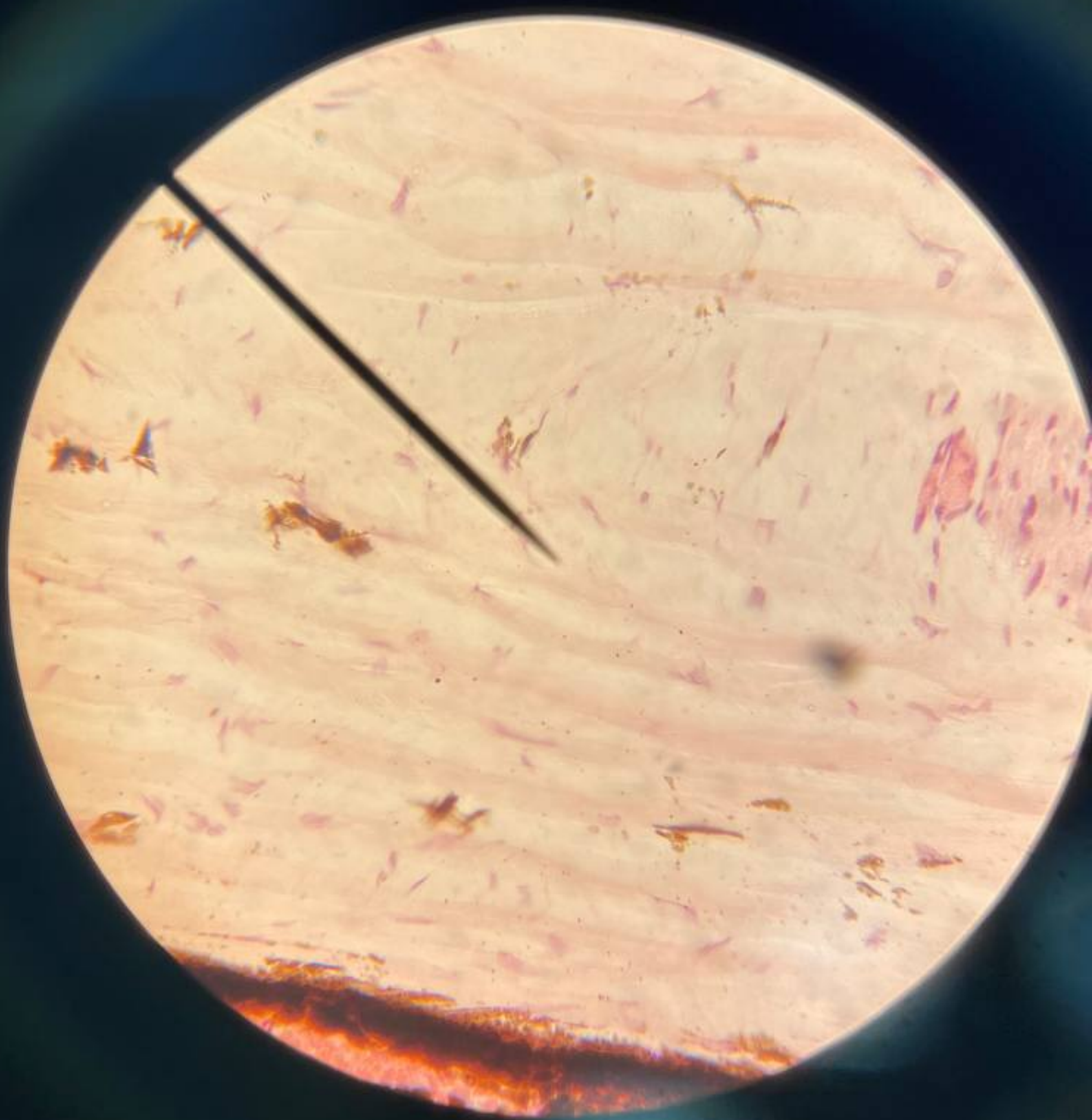

Задняя стенка глаза
окраска: ГЭ





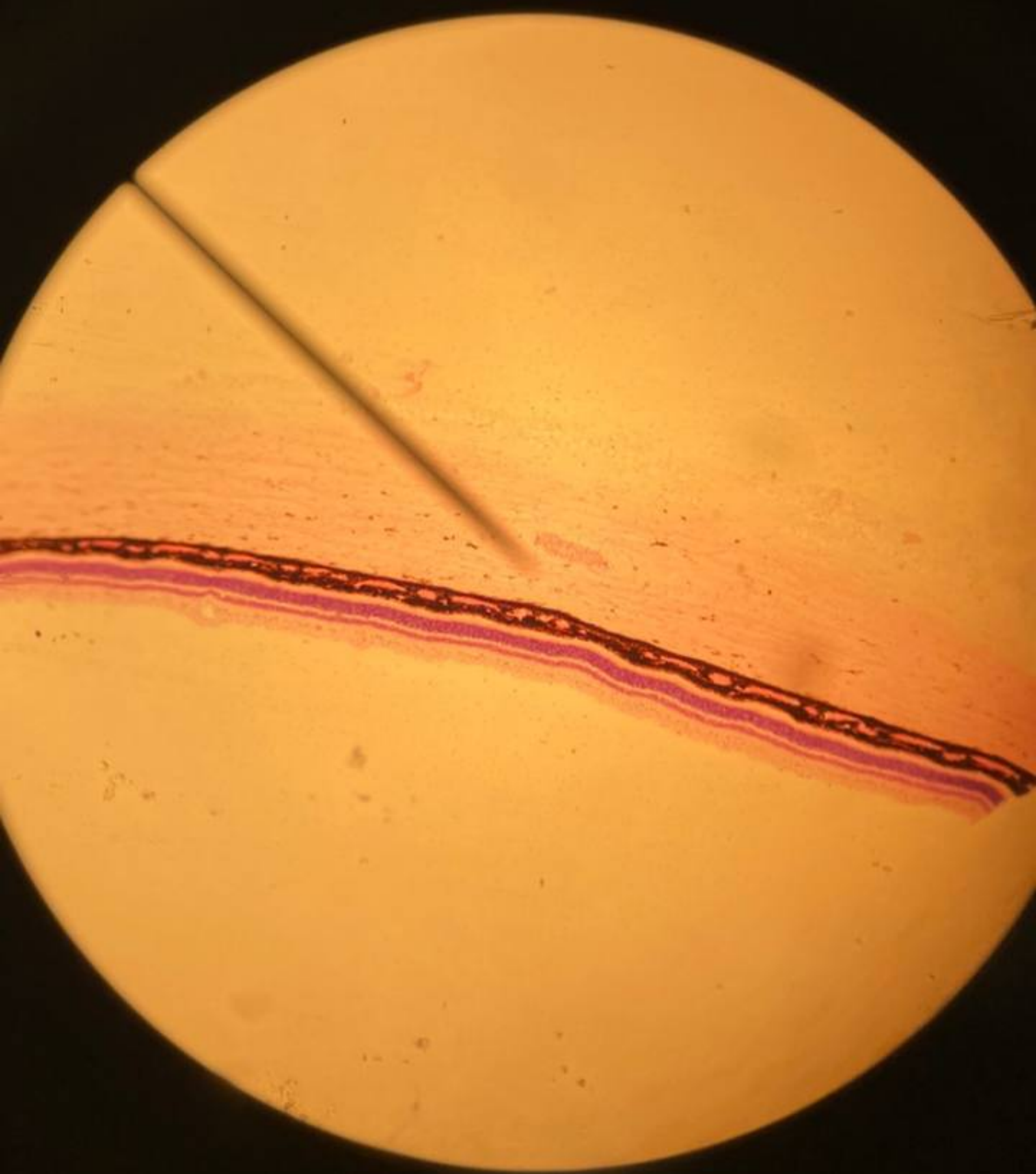

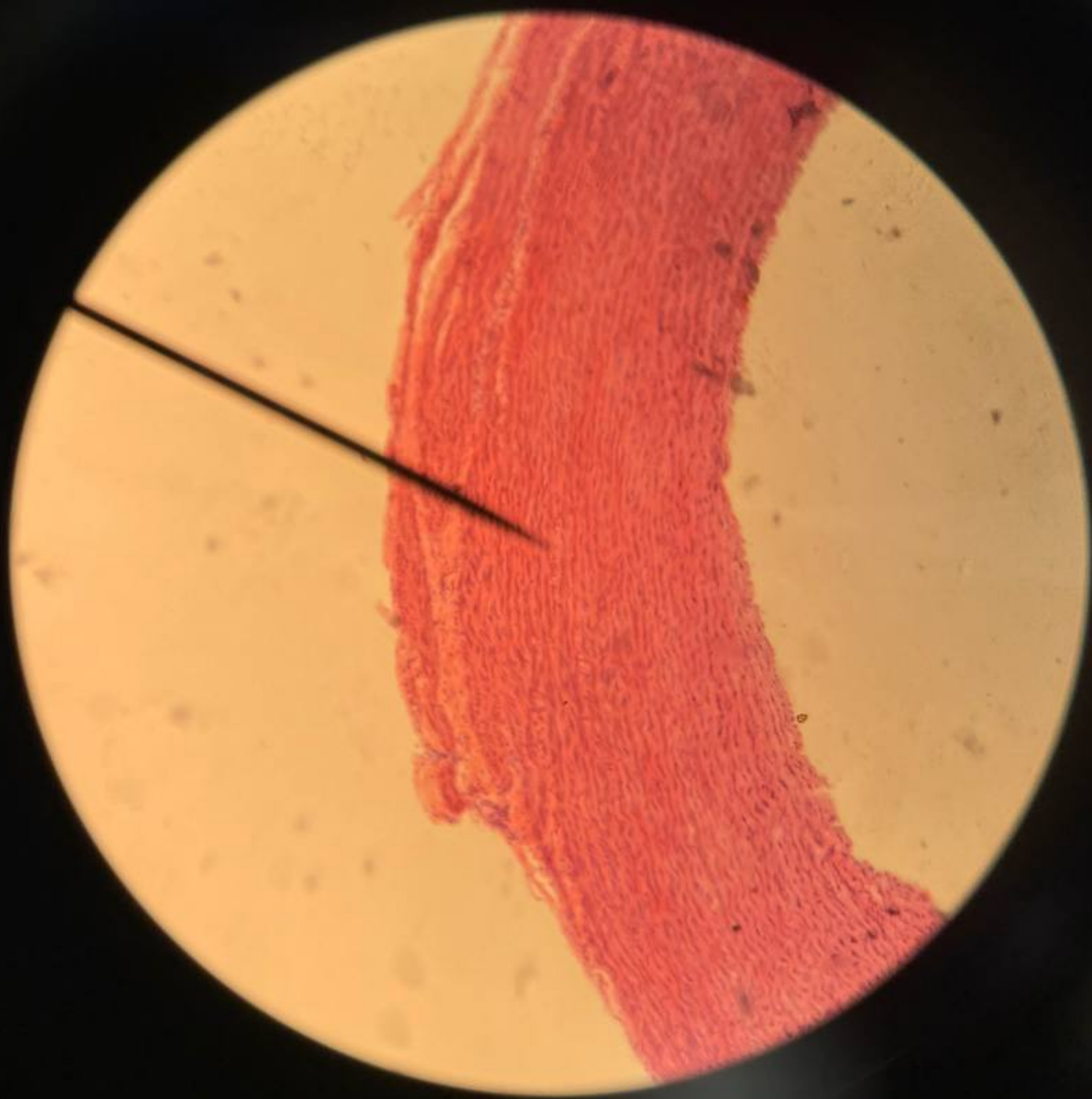

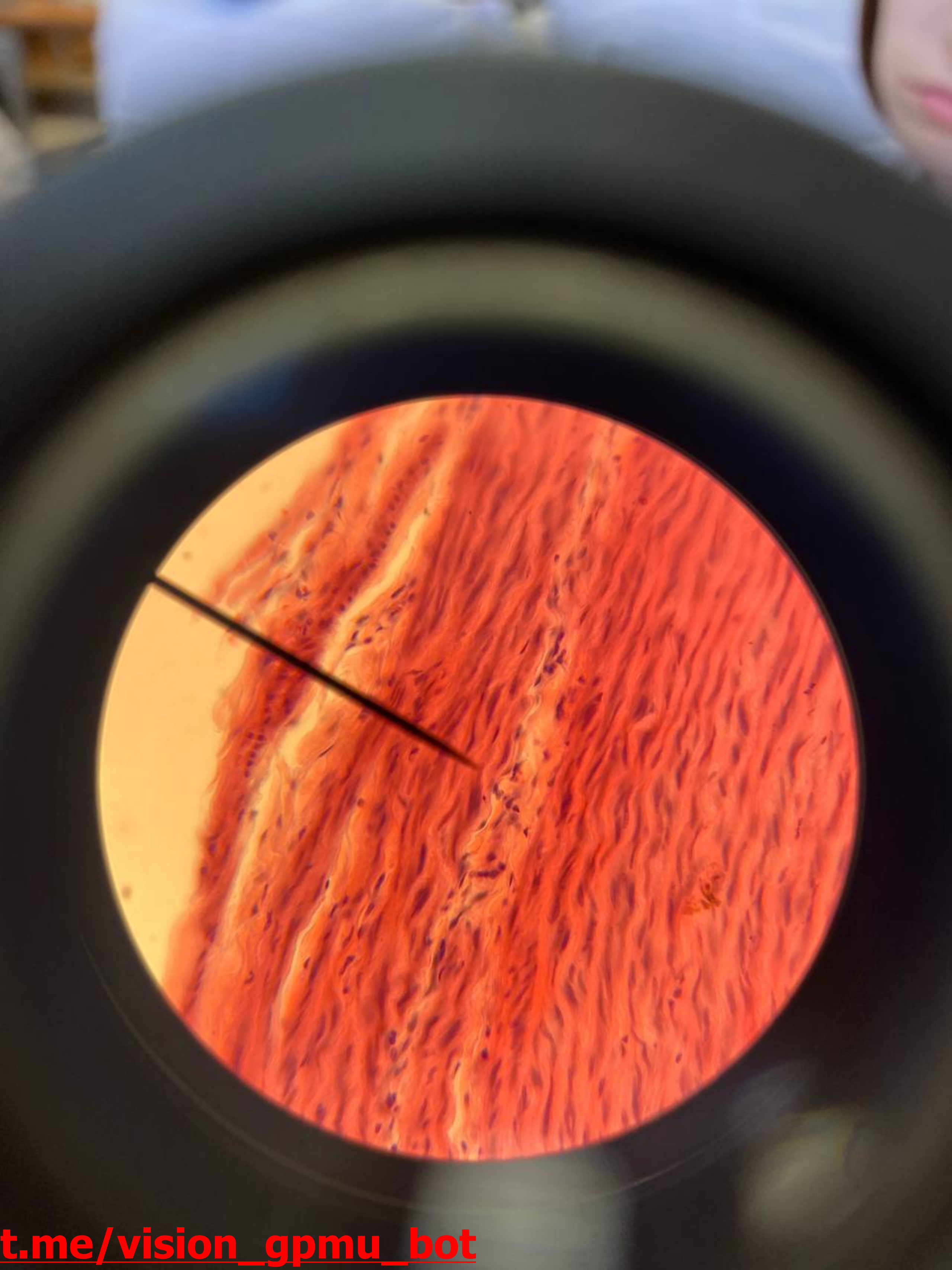

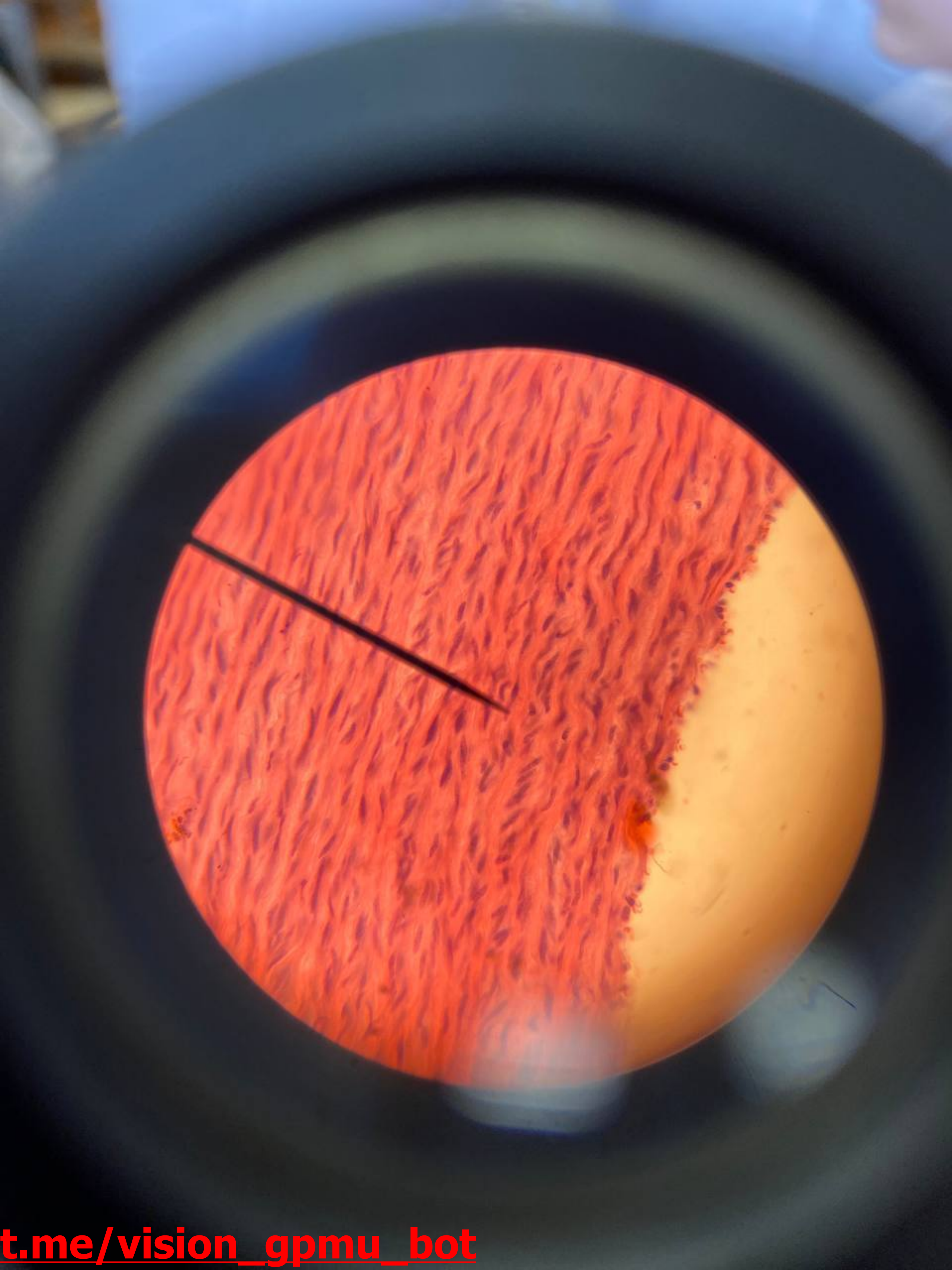

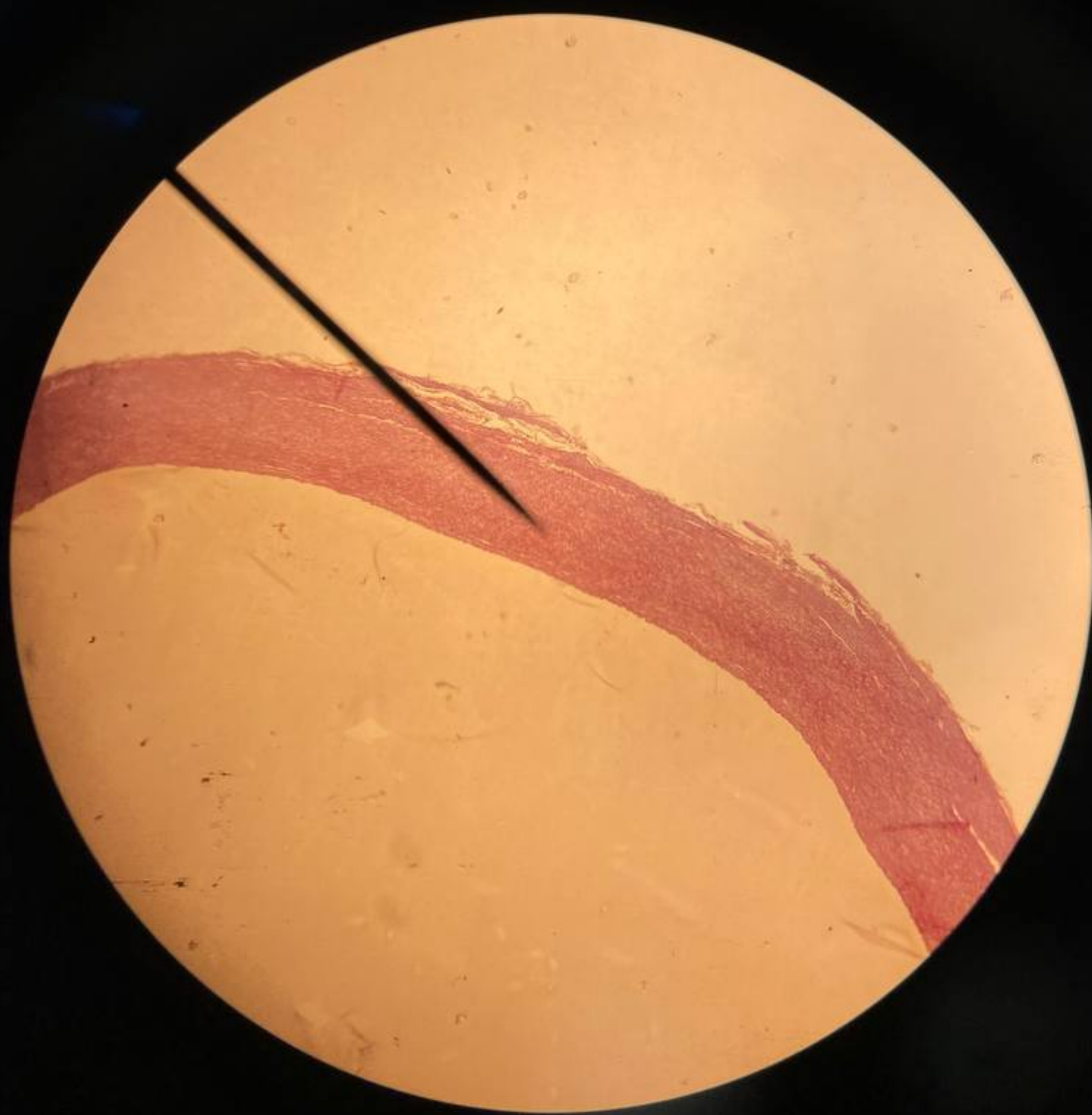

t.me/vision_gpmu_bot

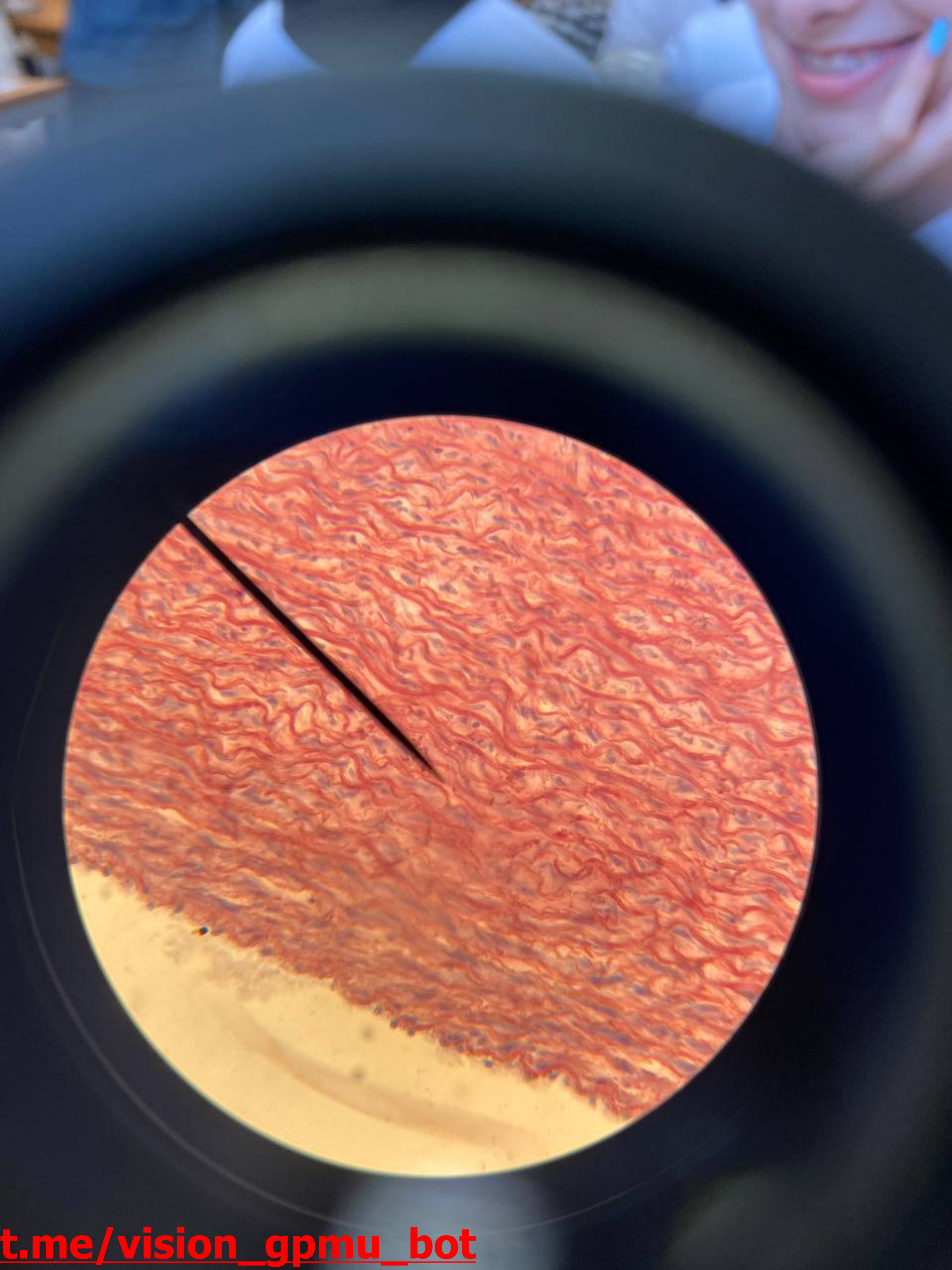

t.me/vision_gpmu_bot



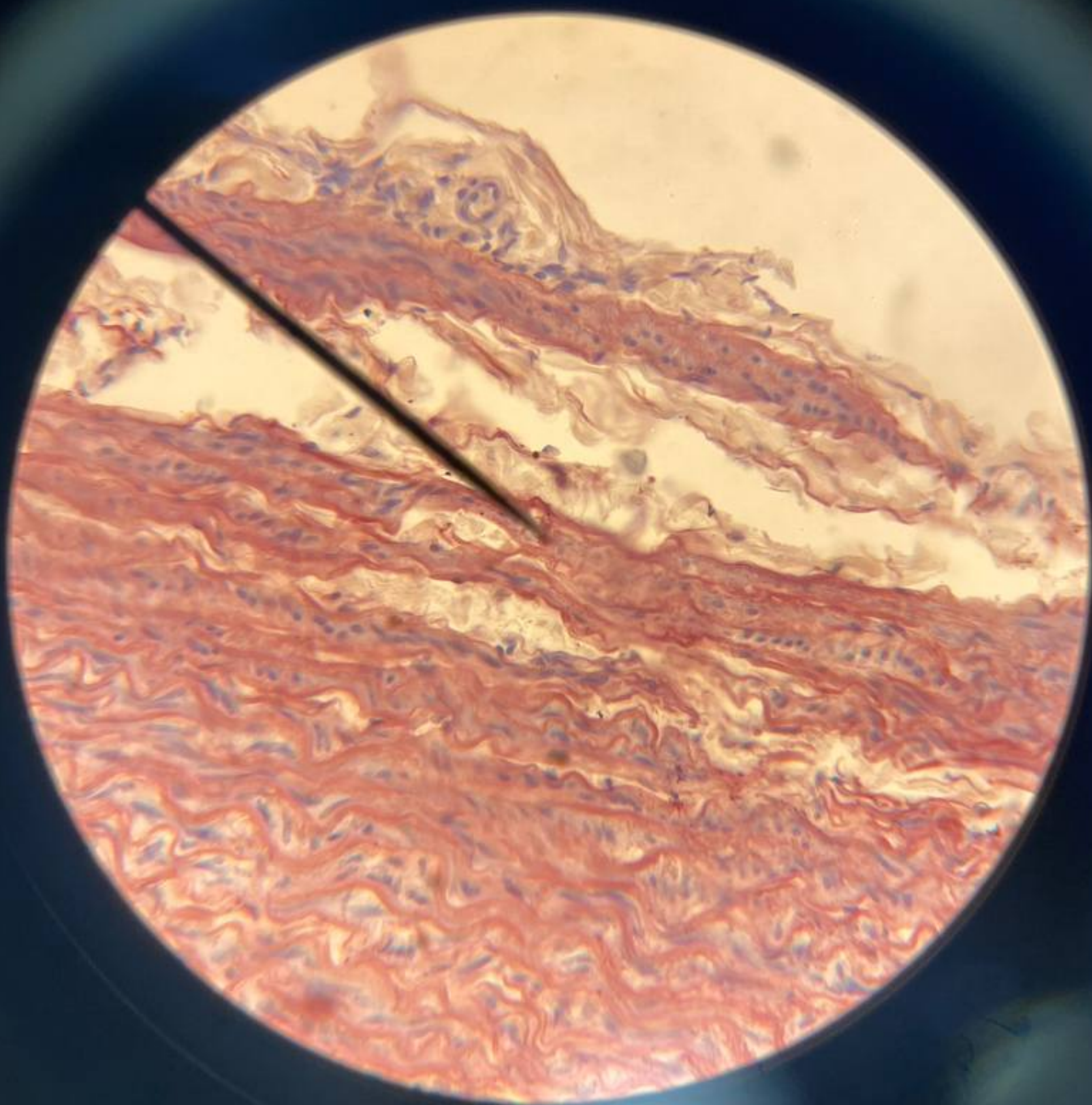

Аорта

Окраска:ГЭ

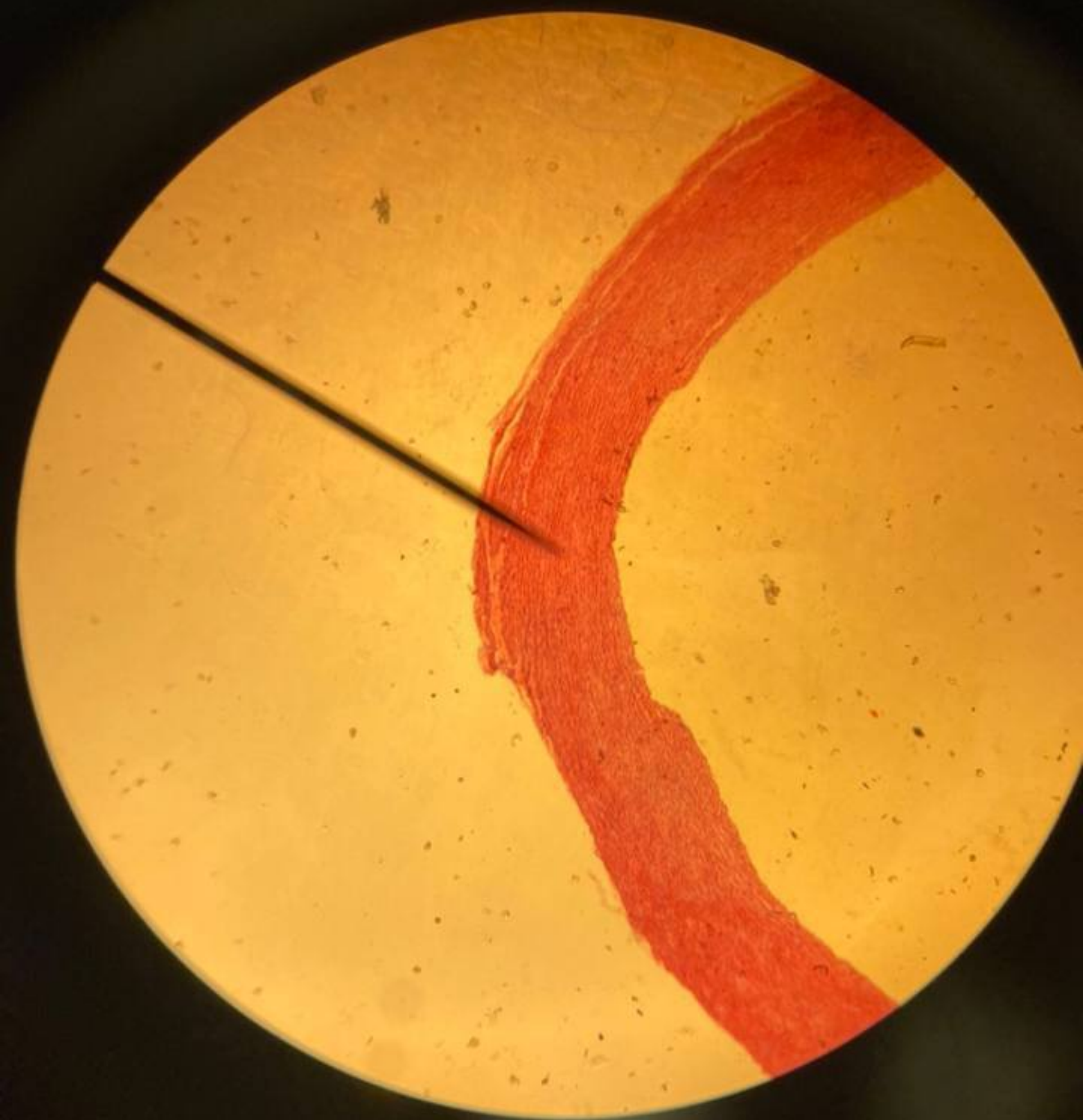

Аорта
Окраска: орсеин

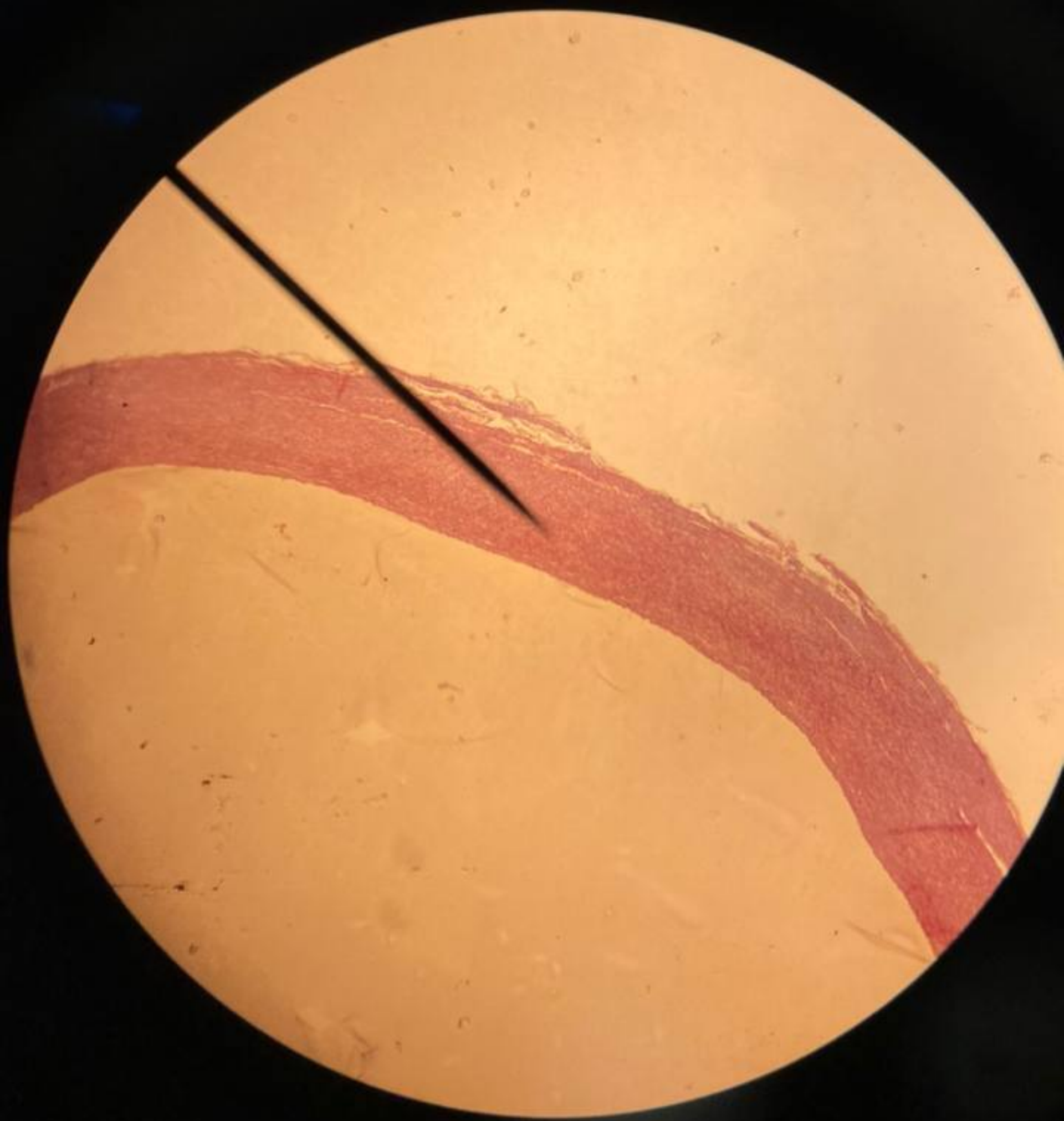

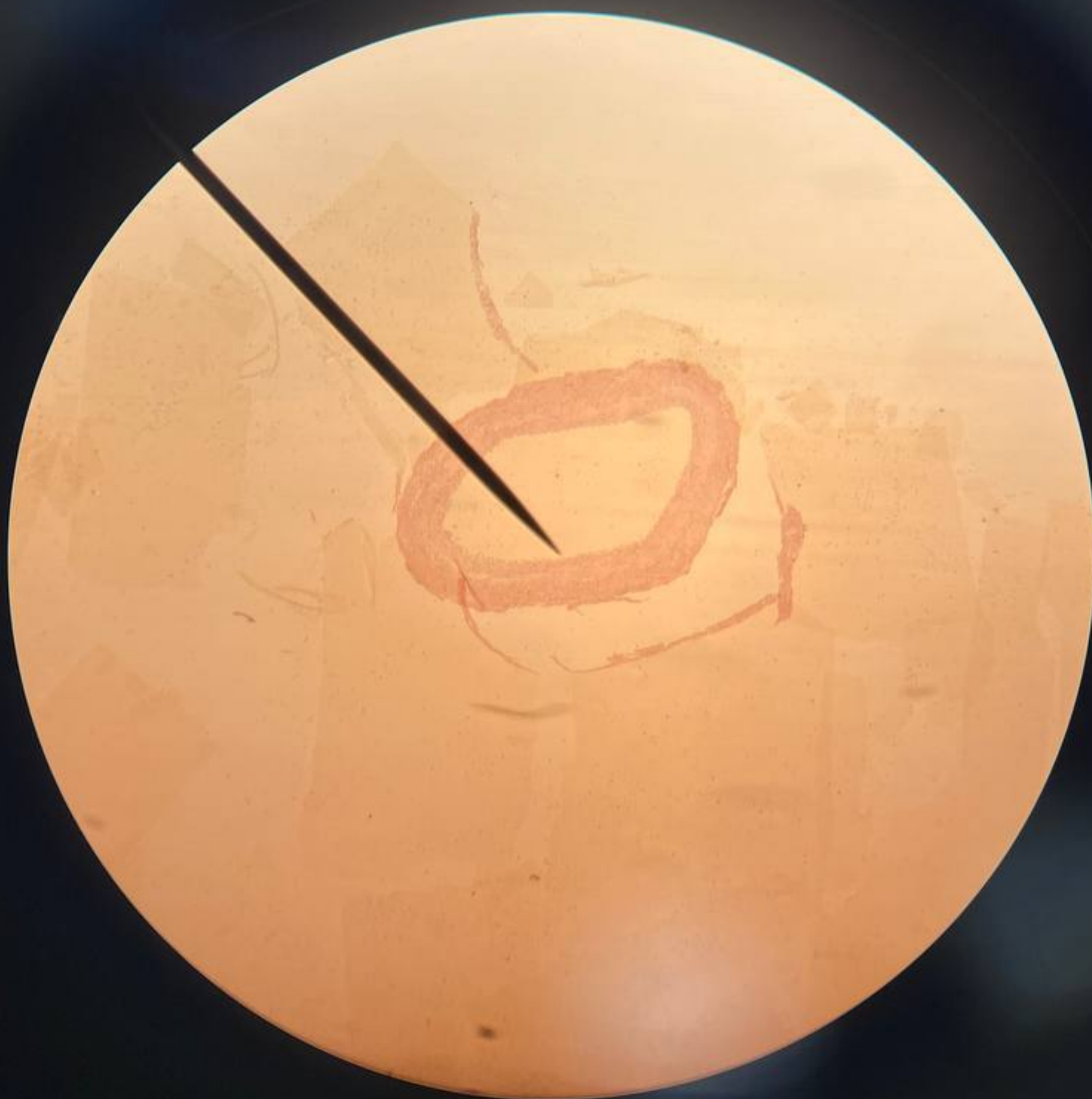

t.me/vision_gpmu_bot

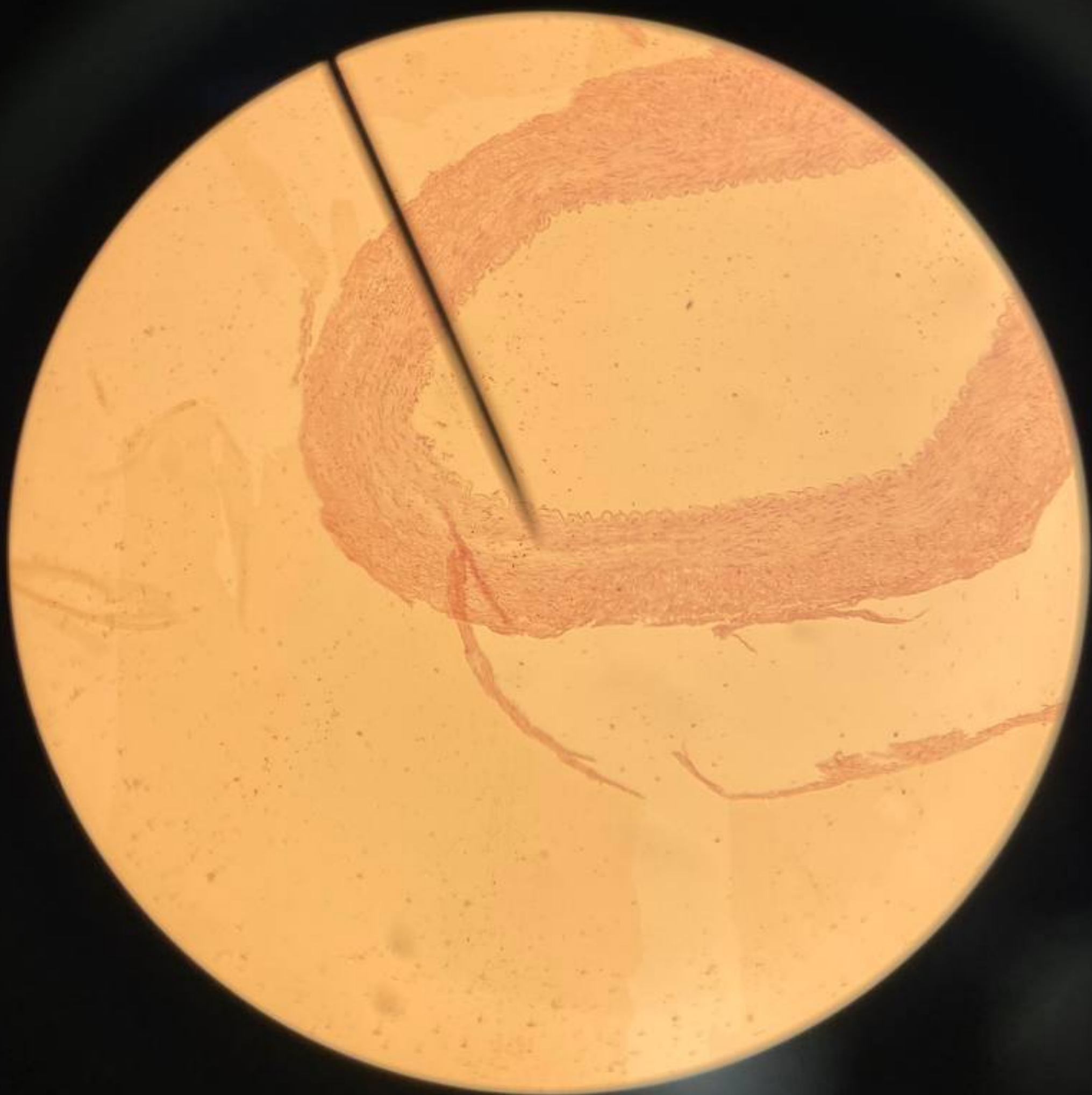

t.me/vision_gpmu_bot



Артерия мышечного
типа
Окраска:ГЭ

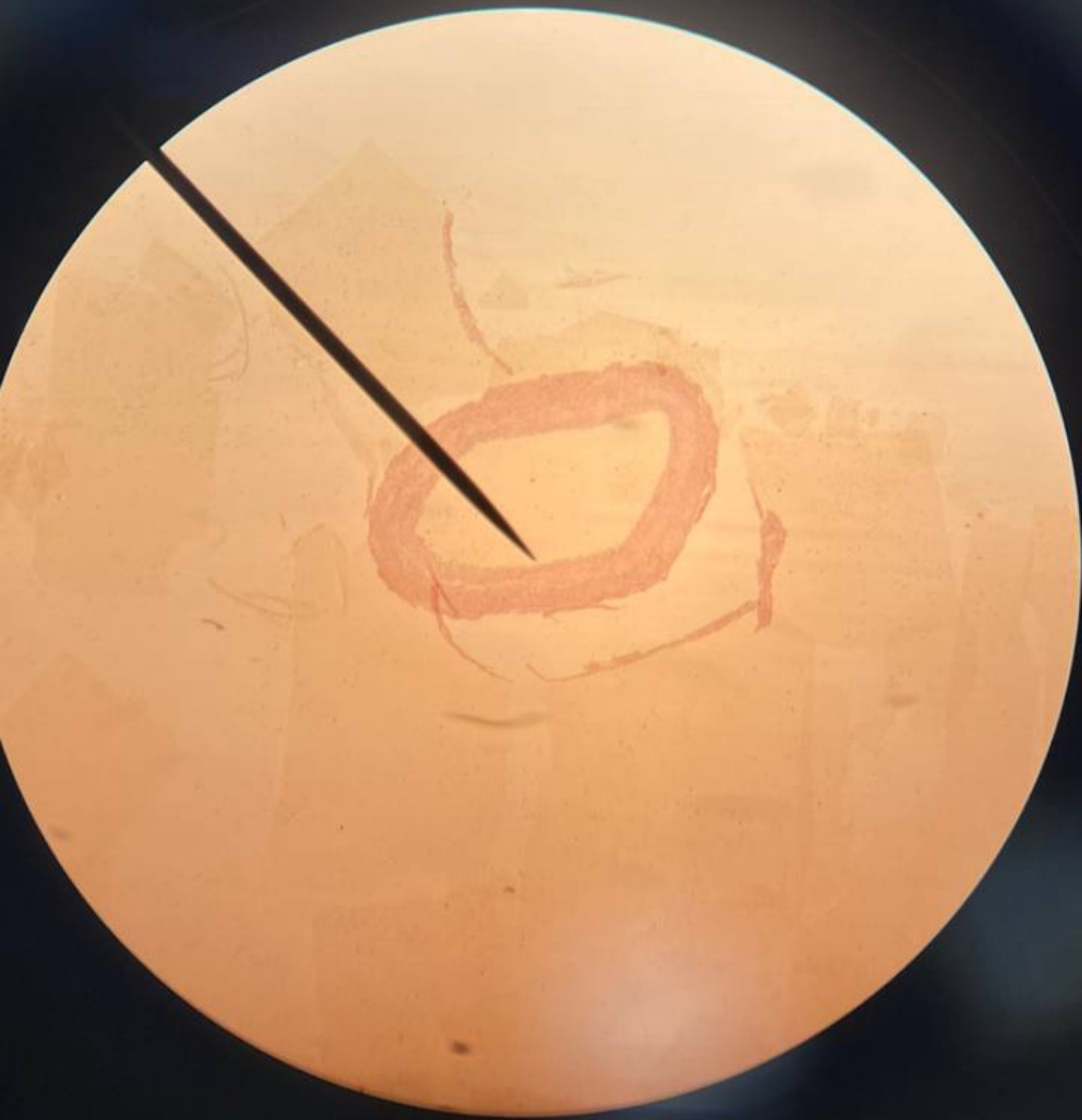

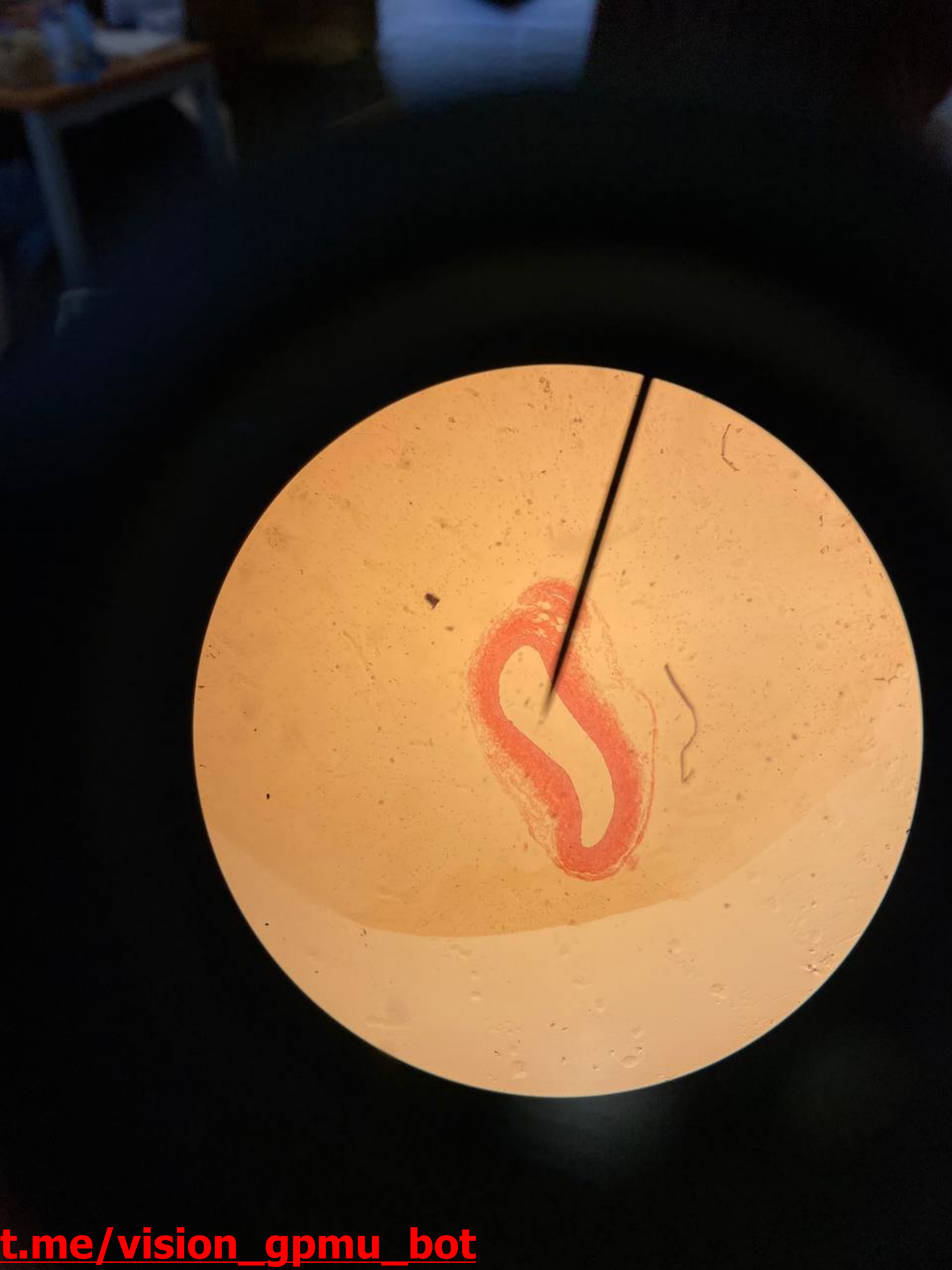

t.me/vision_gpmu_bot

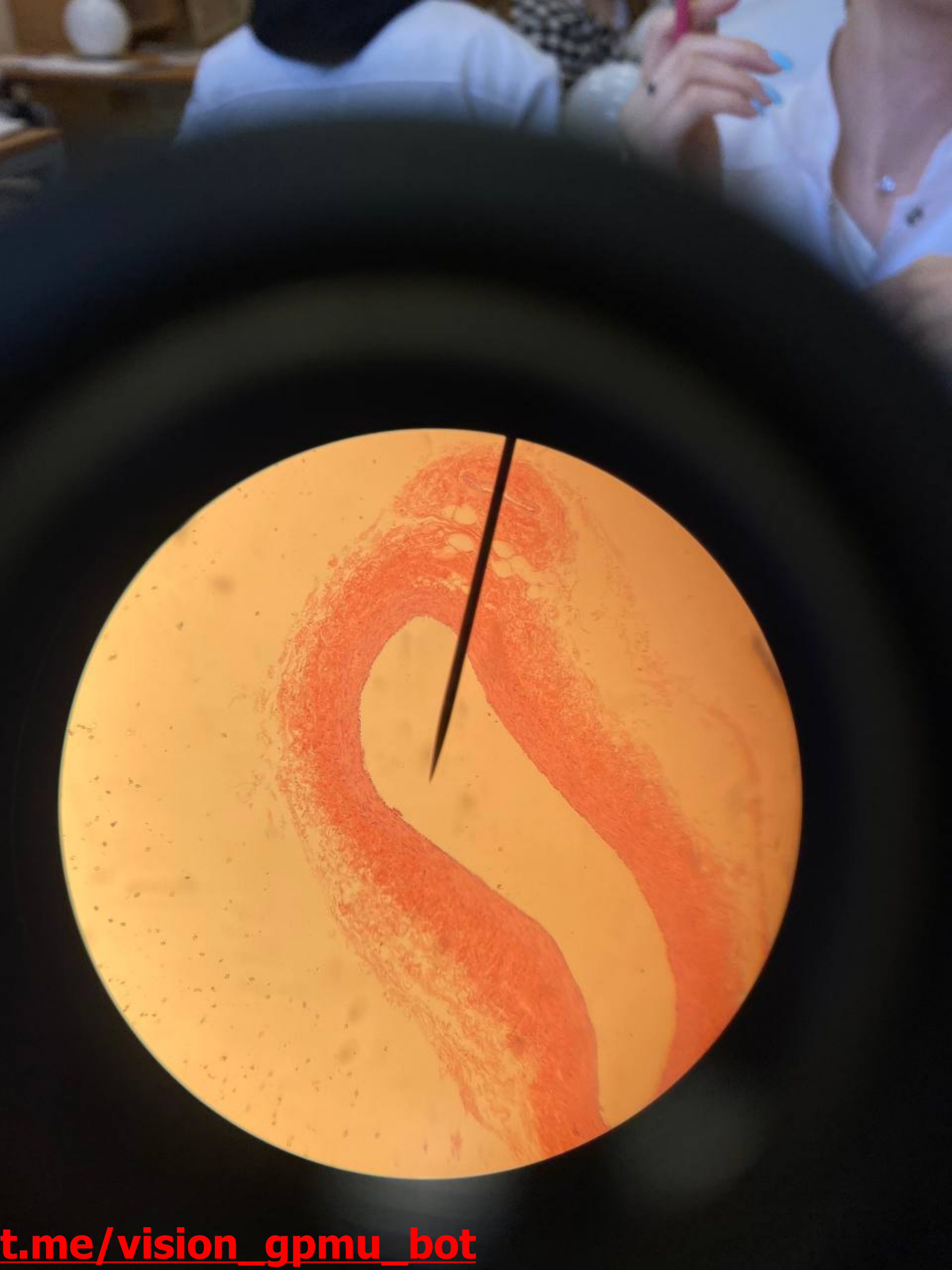

t.me/vision_gpmu_bot

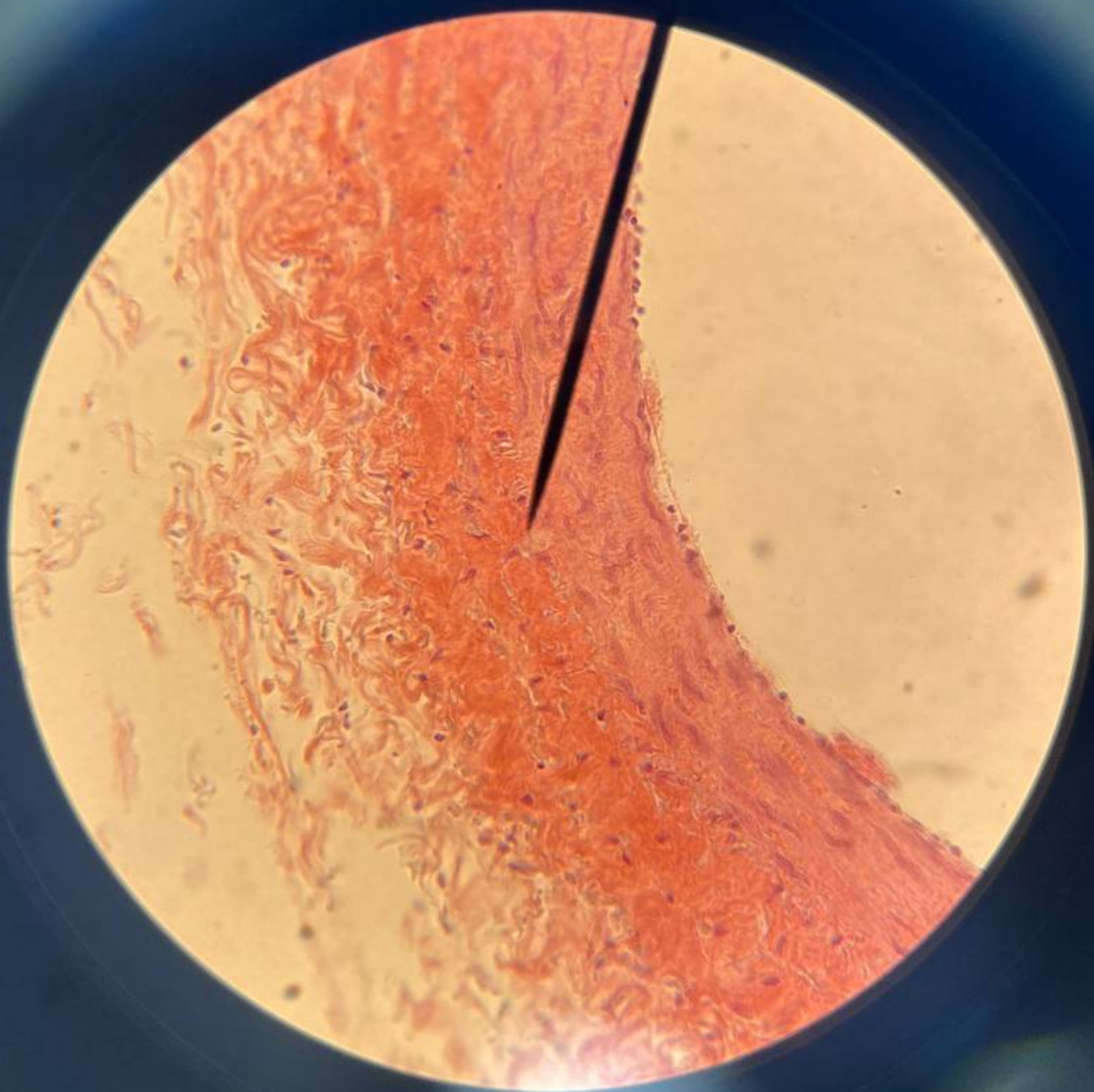

Вена мышечного типа
Окраска:ГЭ





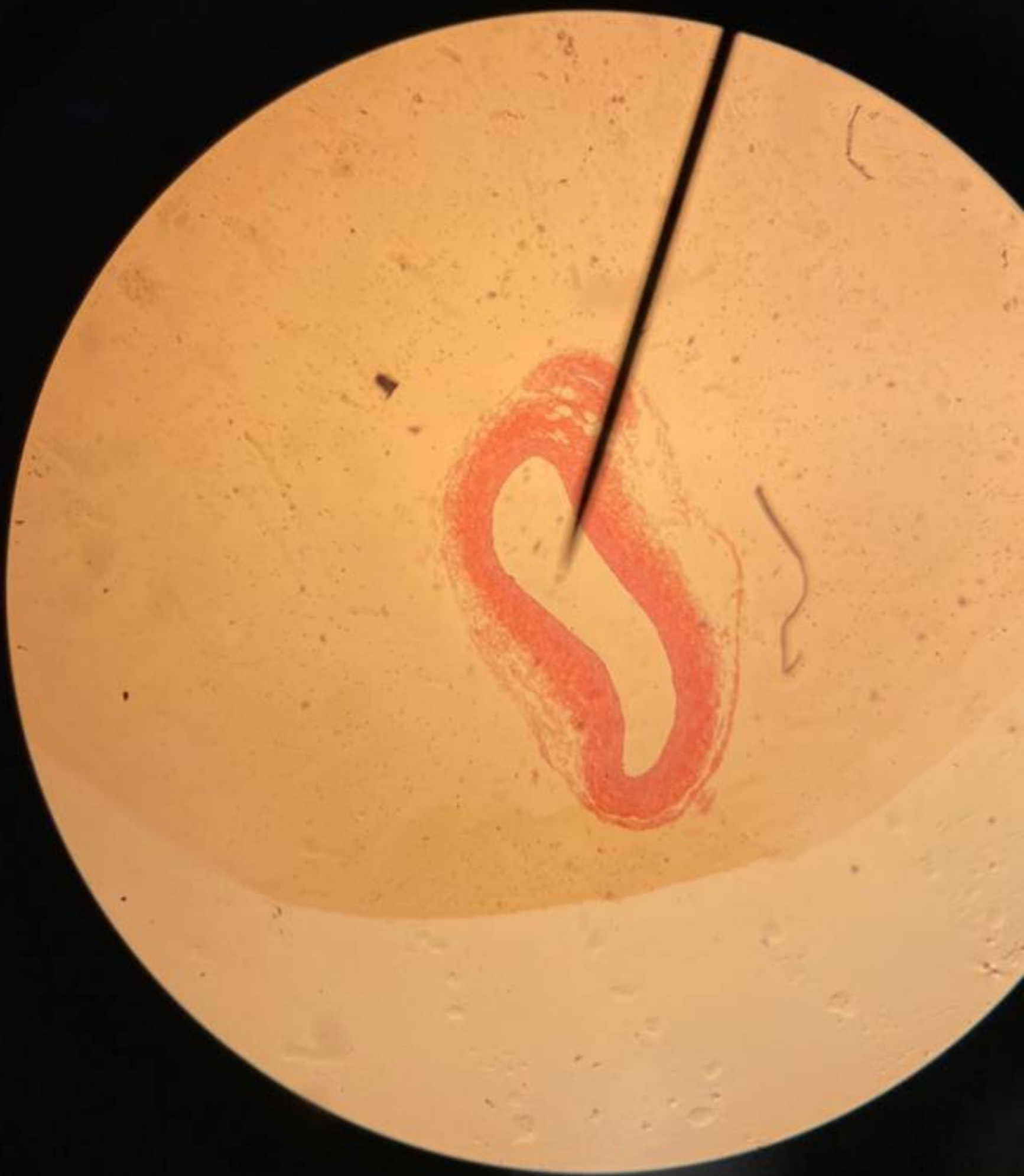

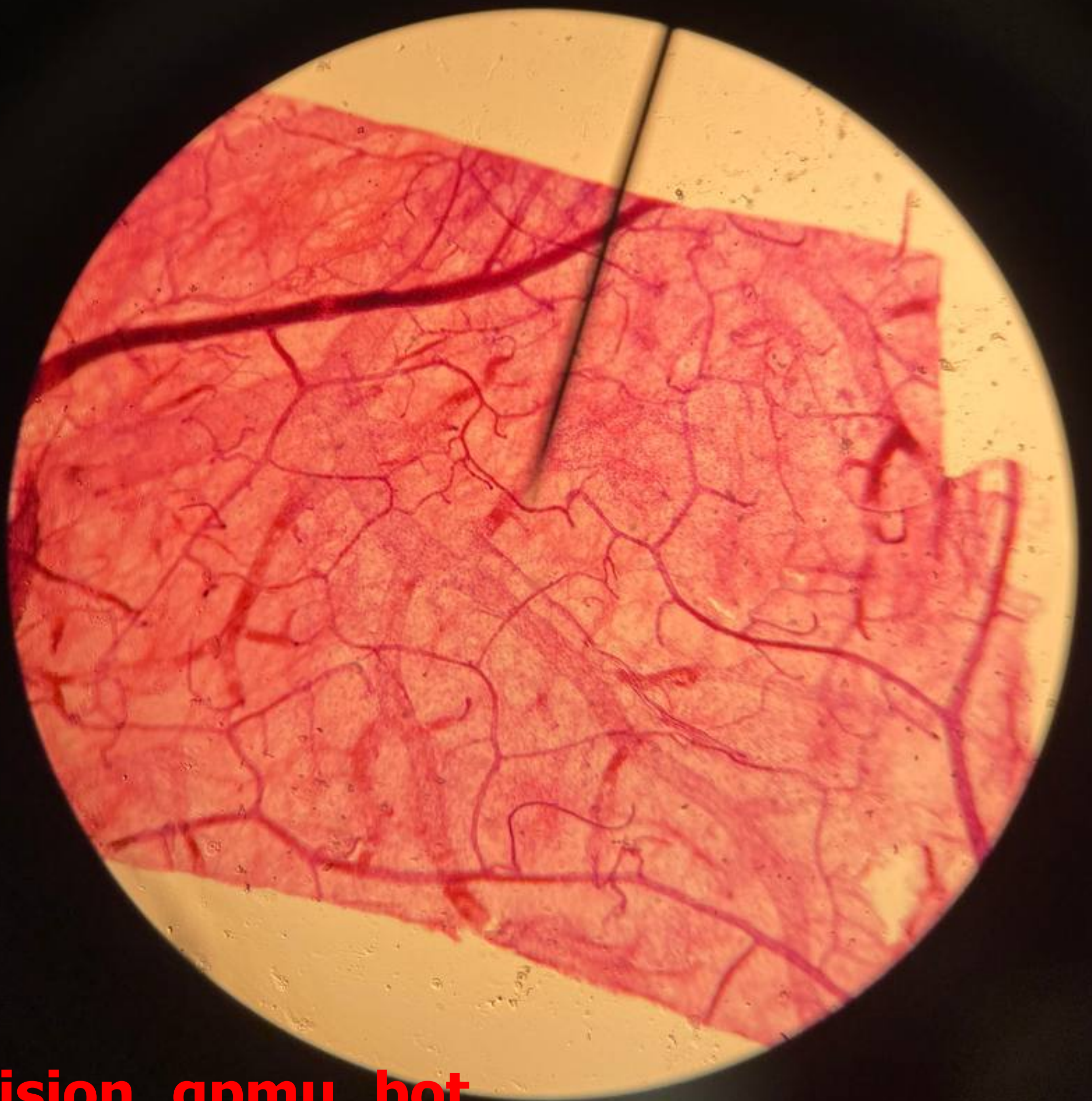

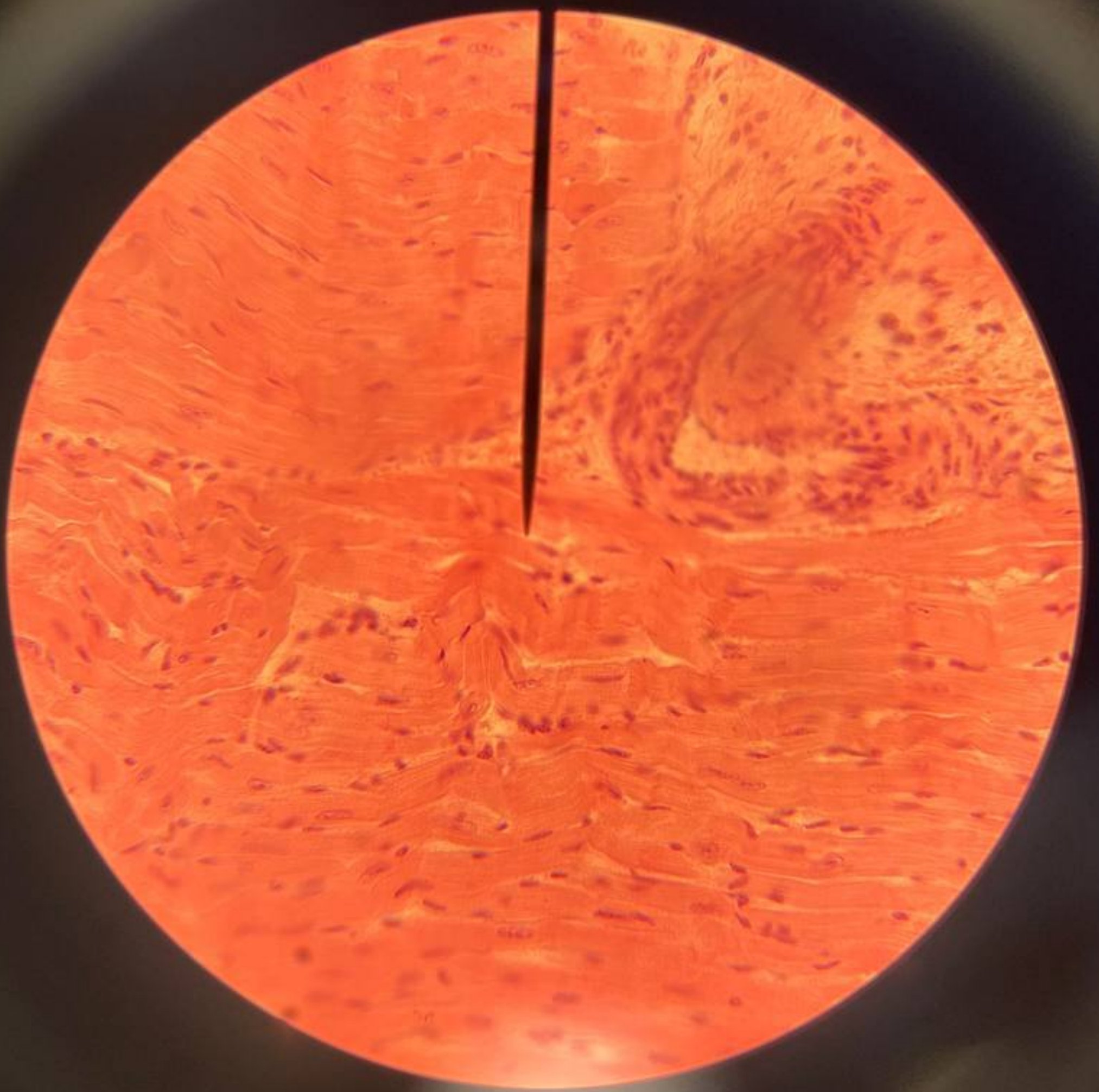

Стенка сердца
Окраска:ГЭ







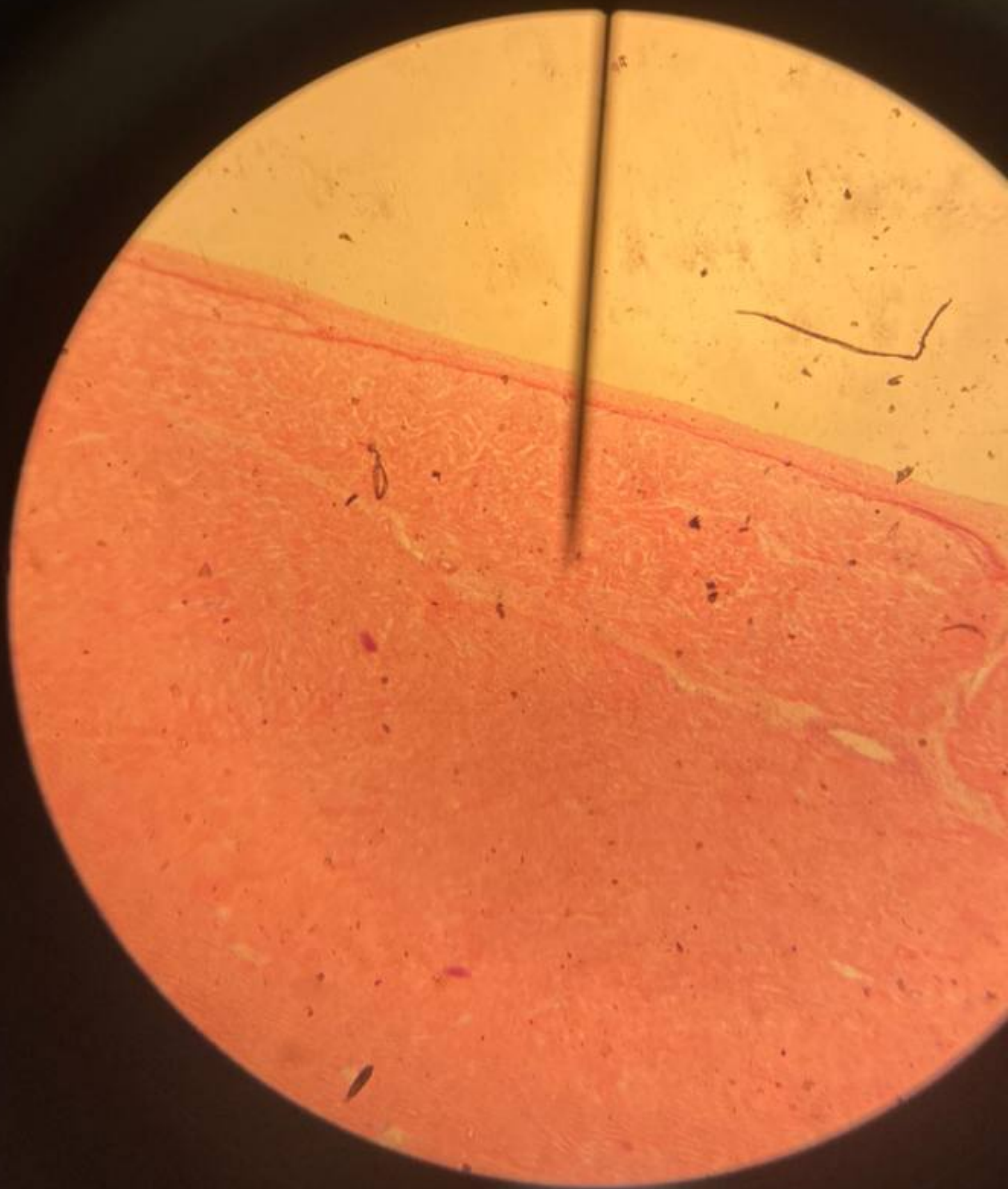

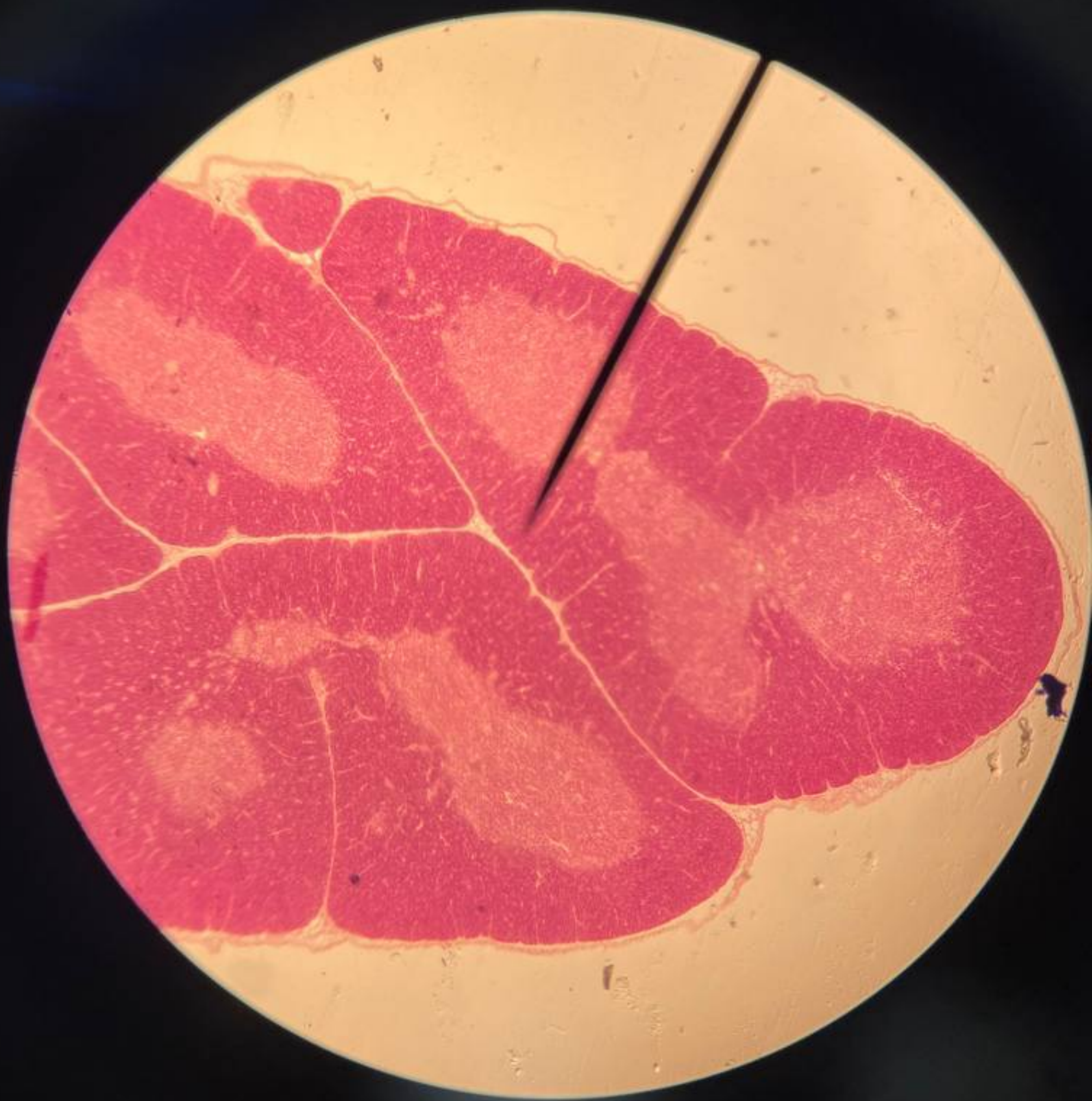

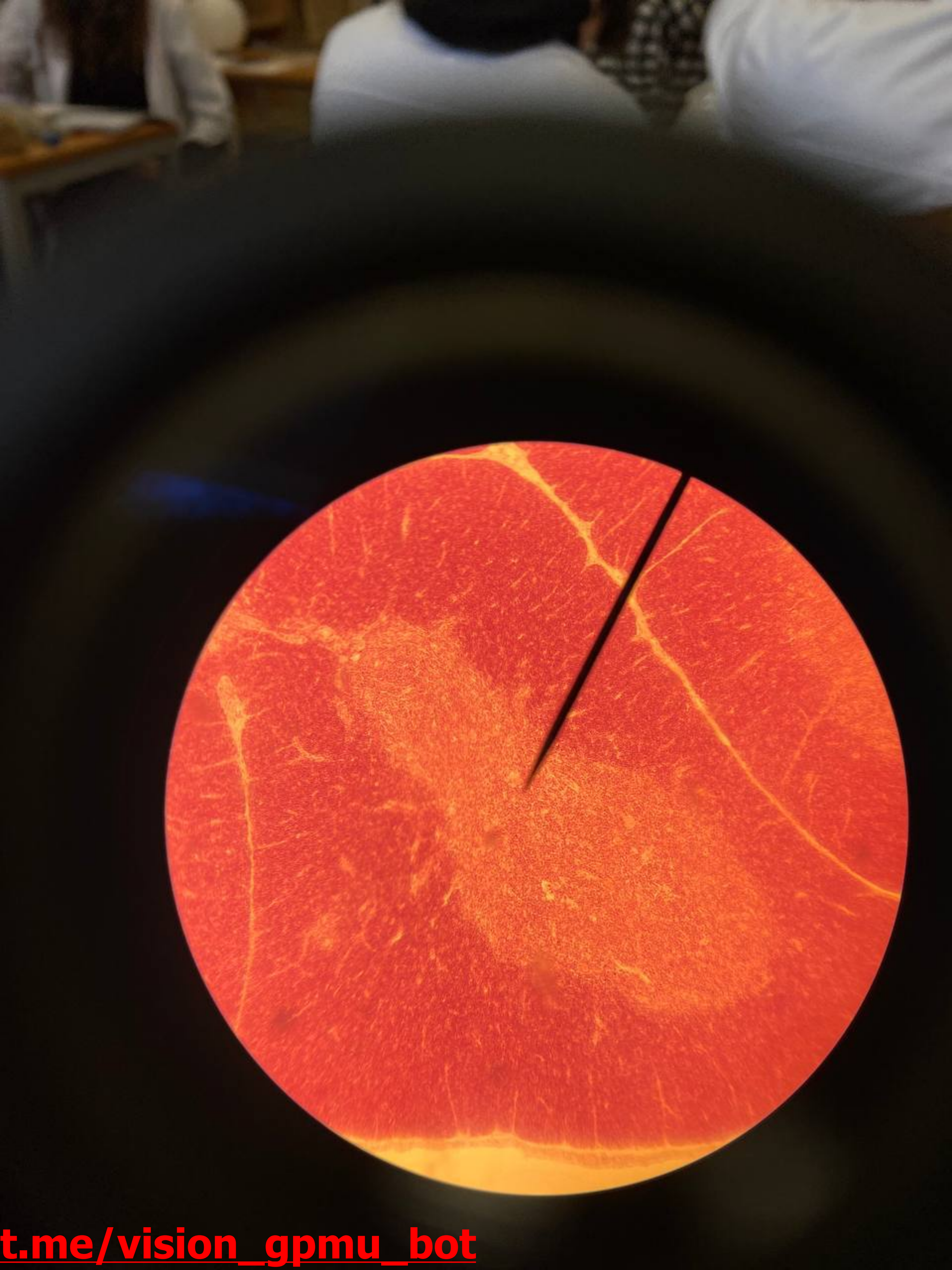

t.me/vision_gpmu_bot



t.me/vision_gpmu_bot

Тимус
Окраска:ГЭ

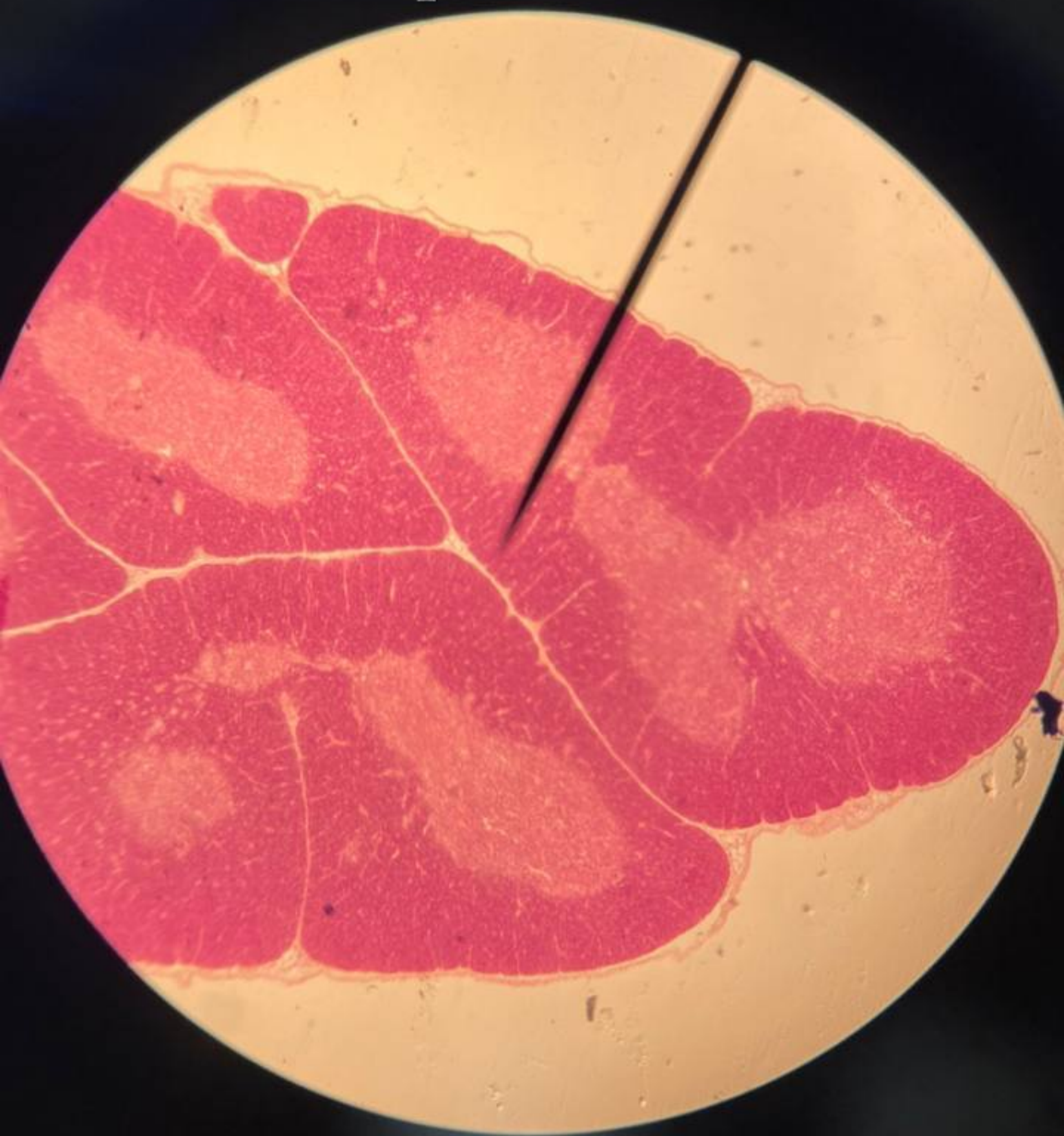

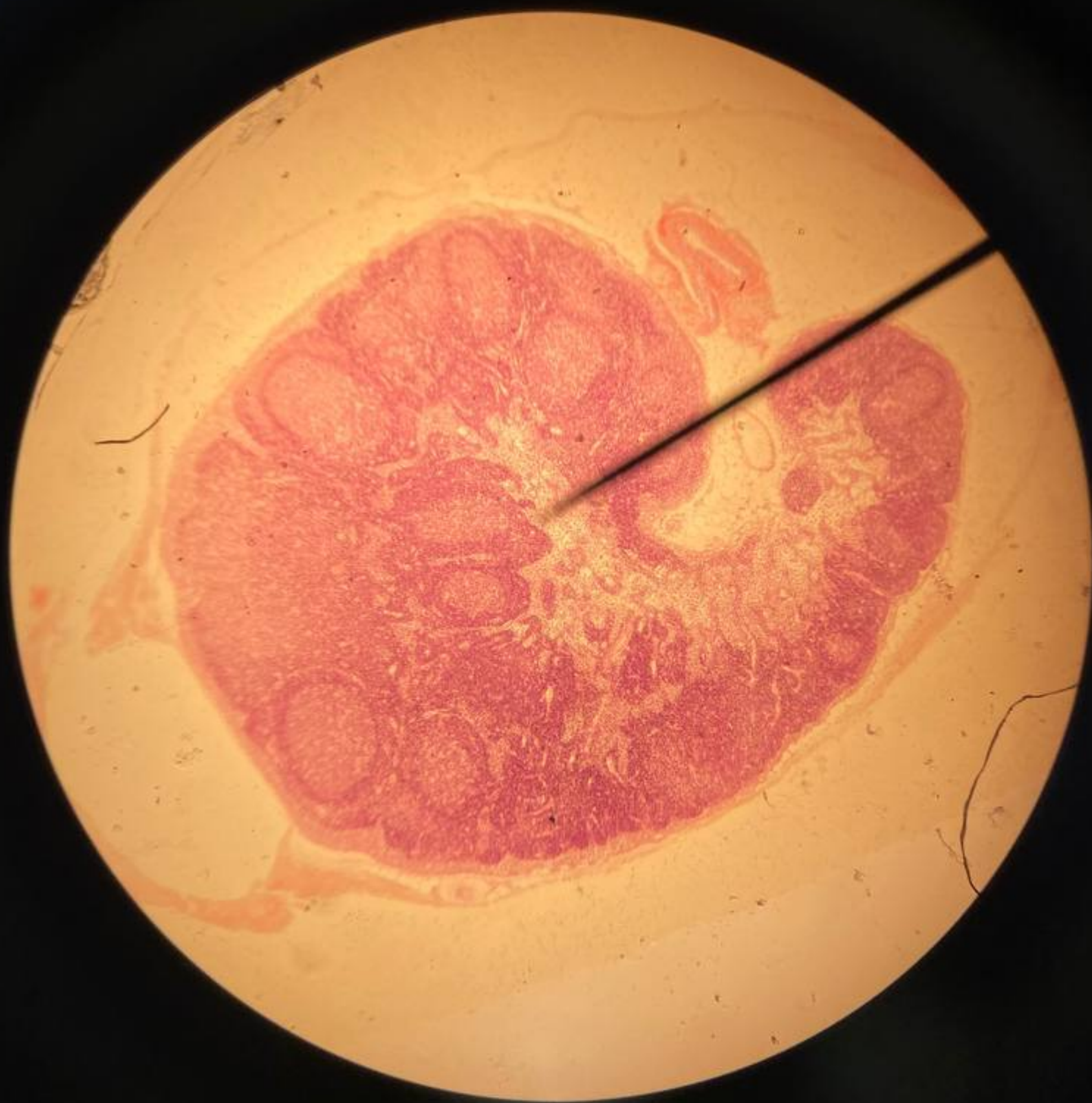



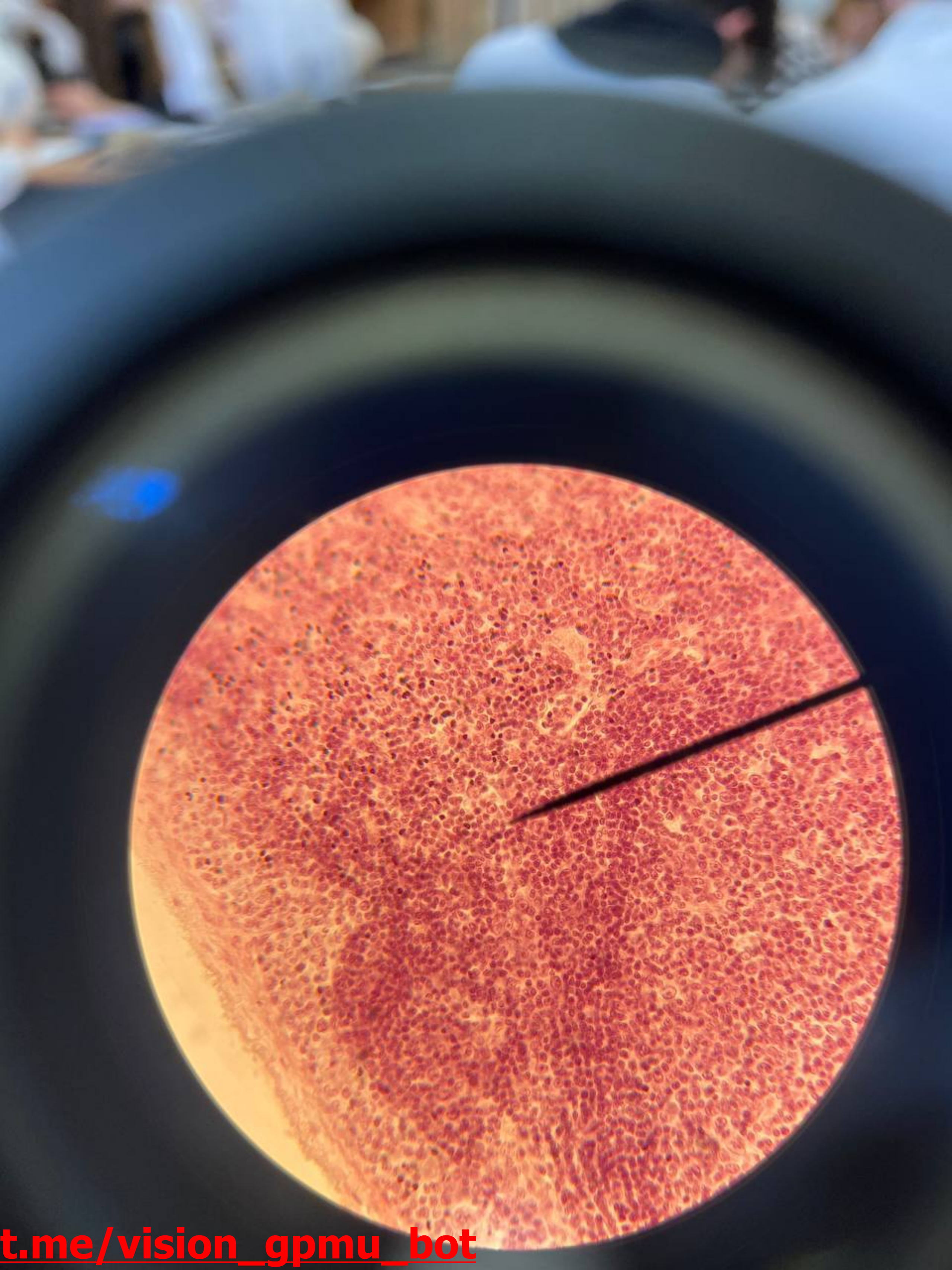

t.me/vision_gpmu_bot









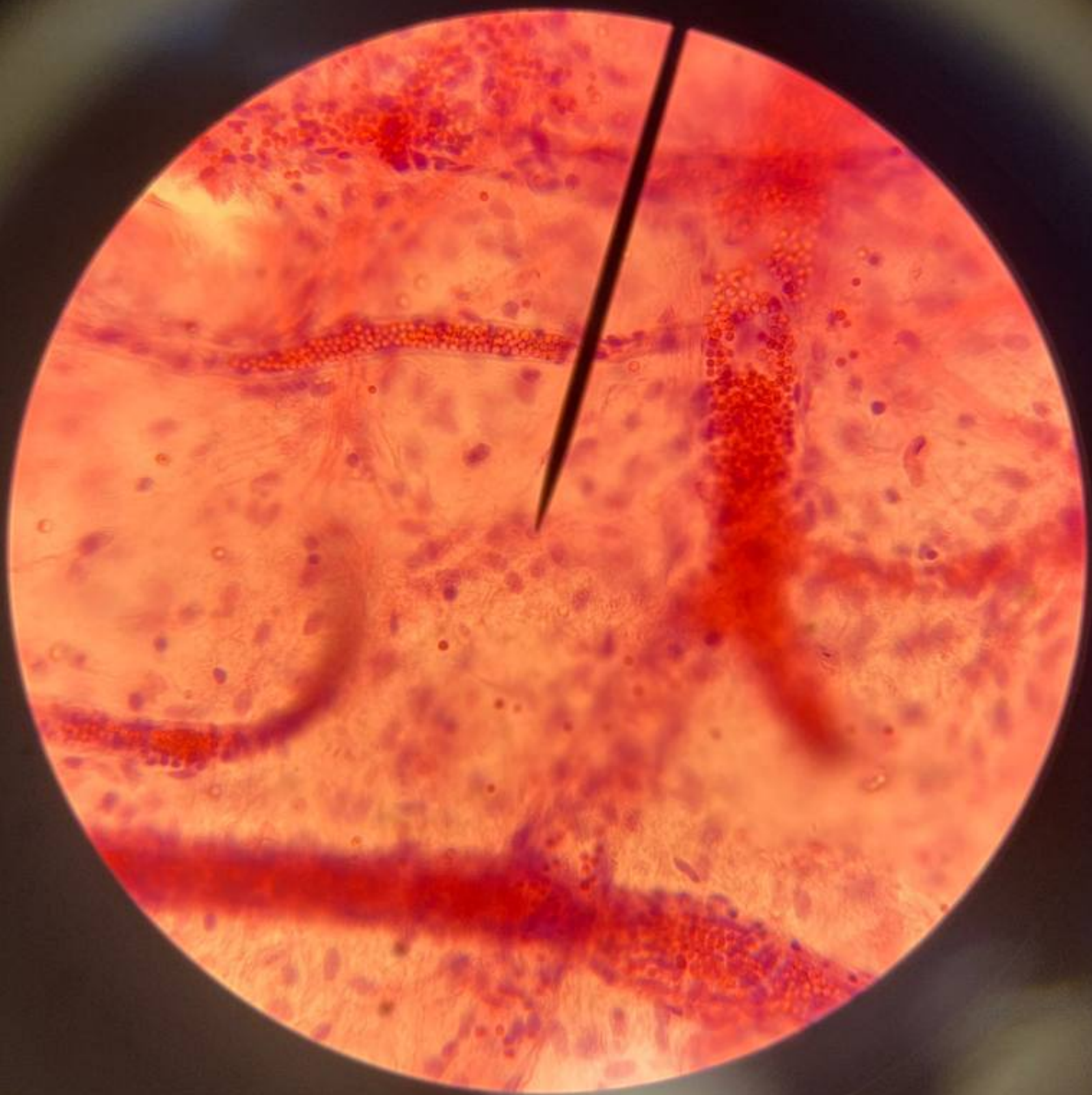

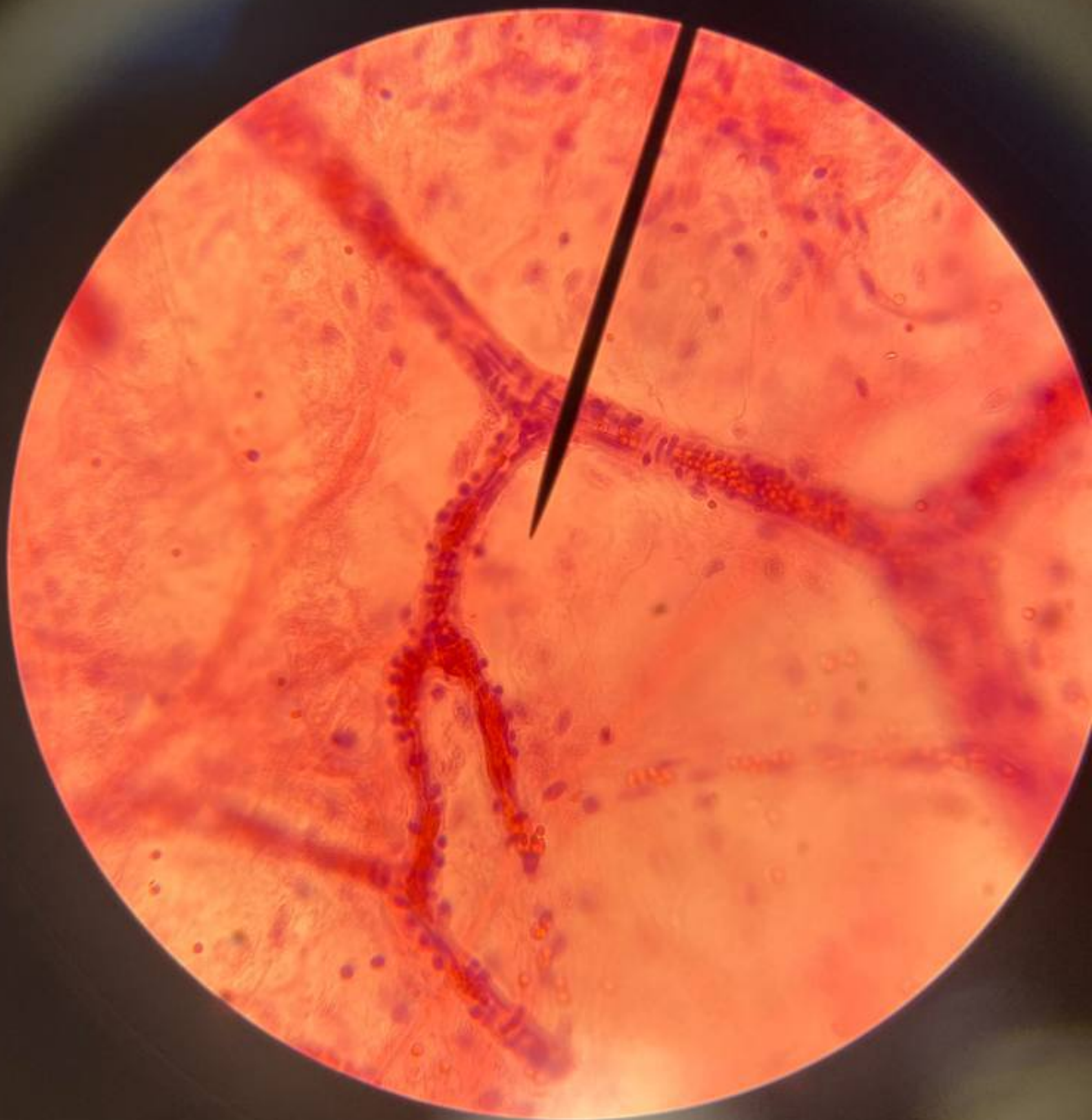

Микроциркуляторное
русло
Окраска: ГЭ





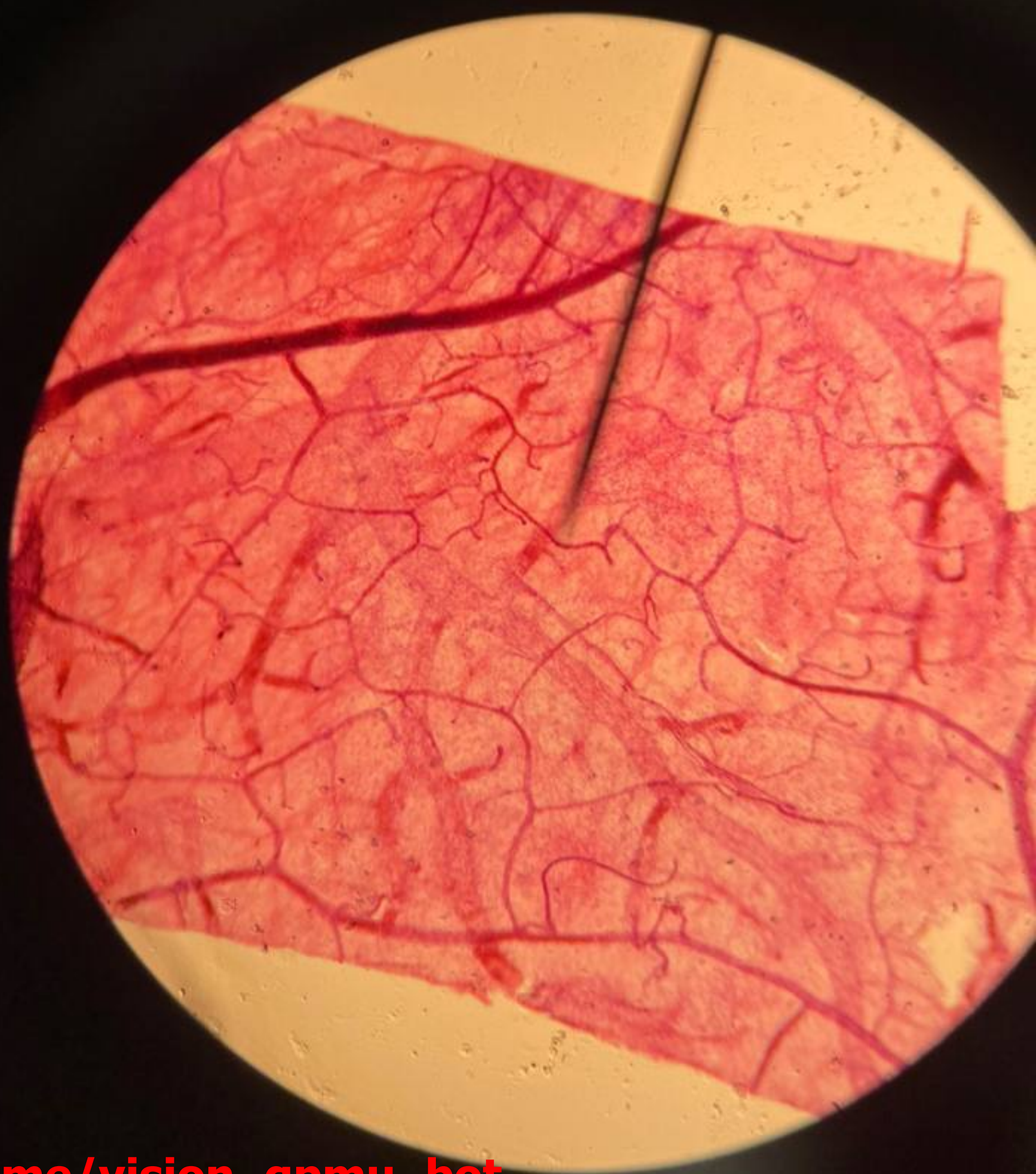

t.me/vision_gpmu_bot



t.me/vision_gpmu_bot



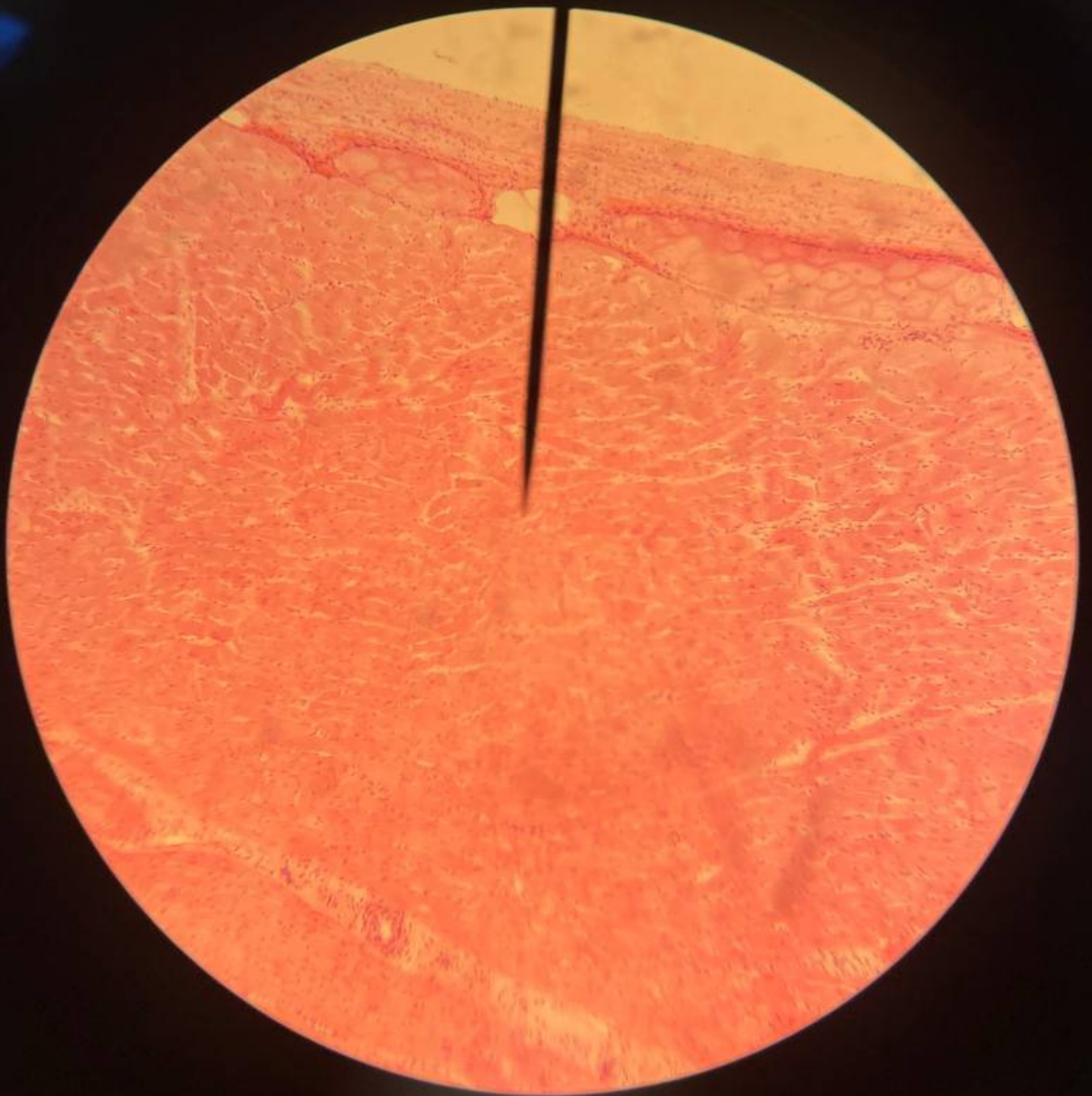

t.me/vision_gpmu_bot



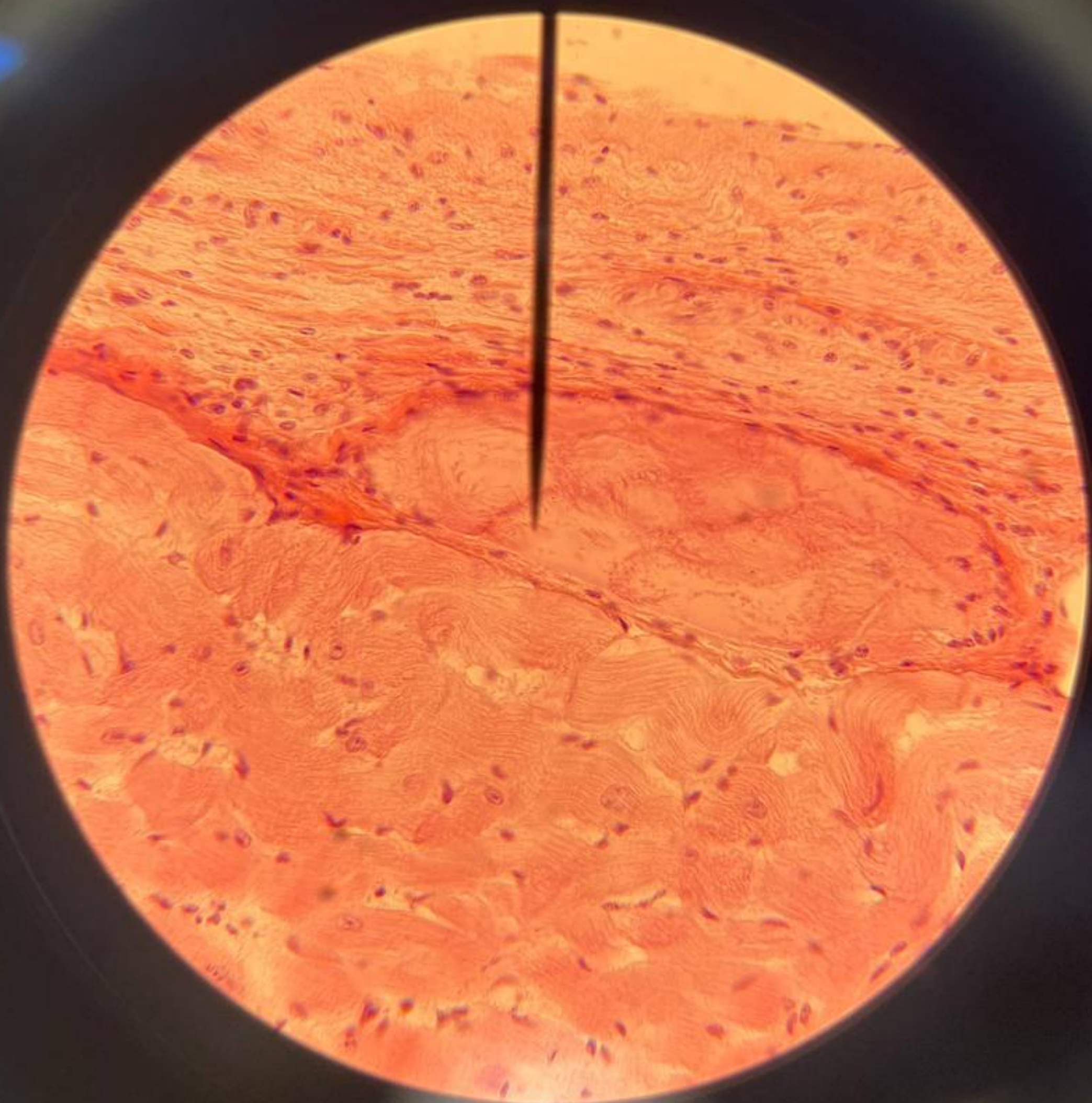

Лимфатический узел
Окраска: ГЭ

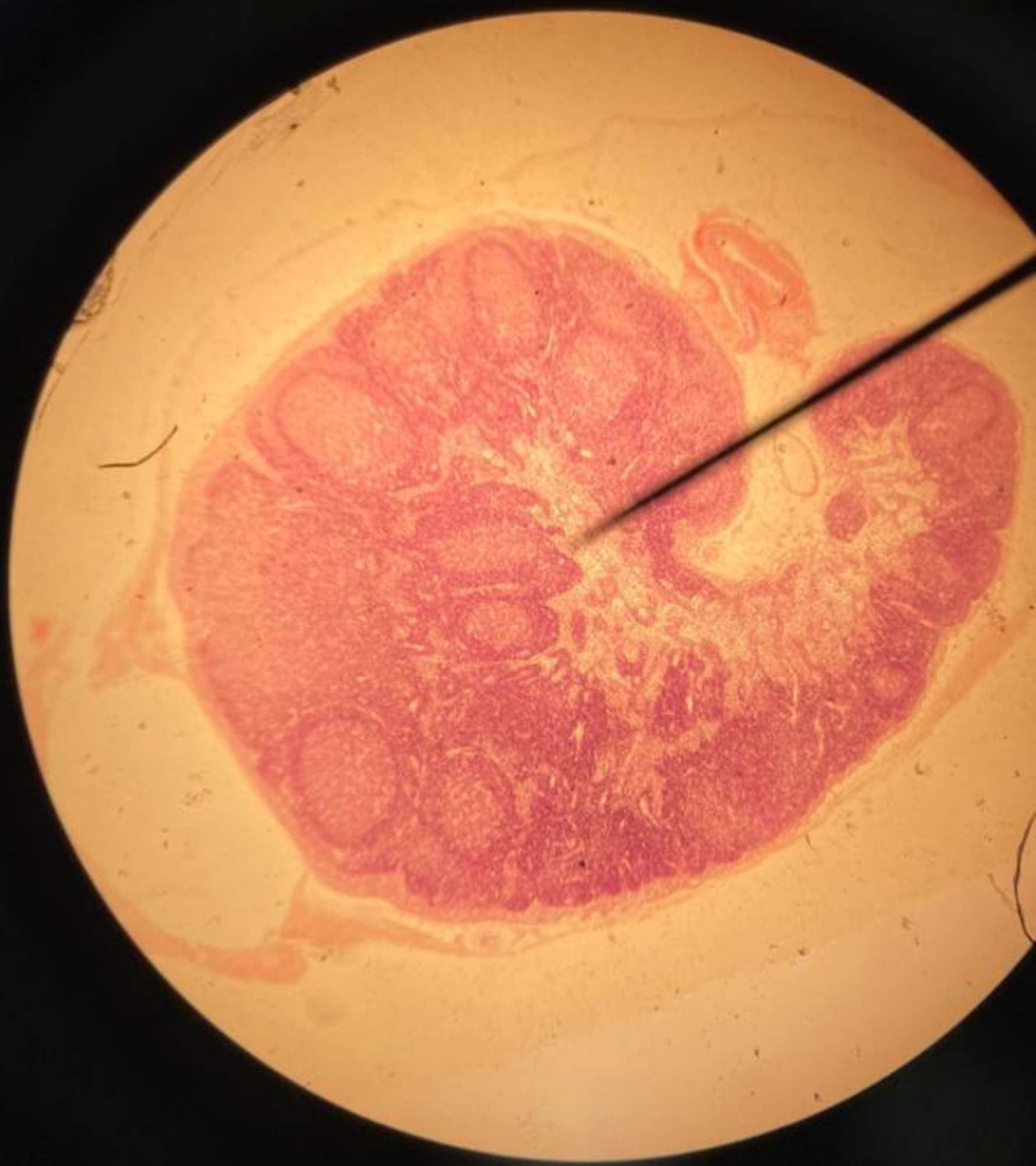

t.me/vision_gpmu_bot



t.me/vision_gpmu_bot



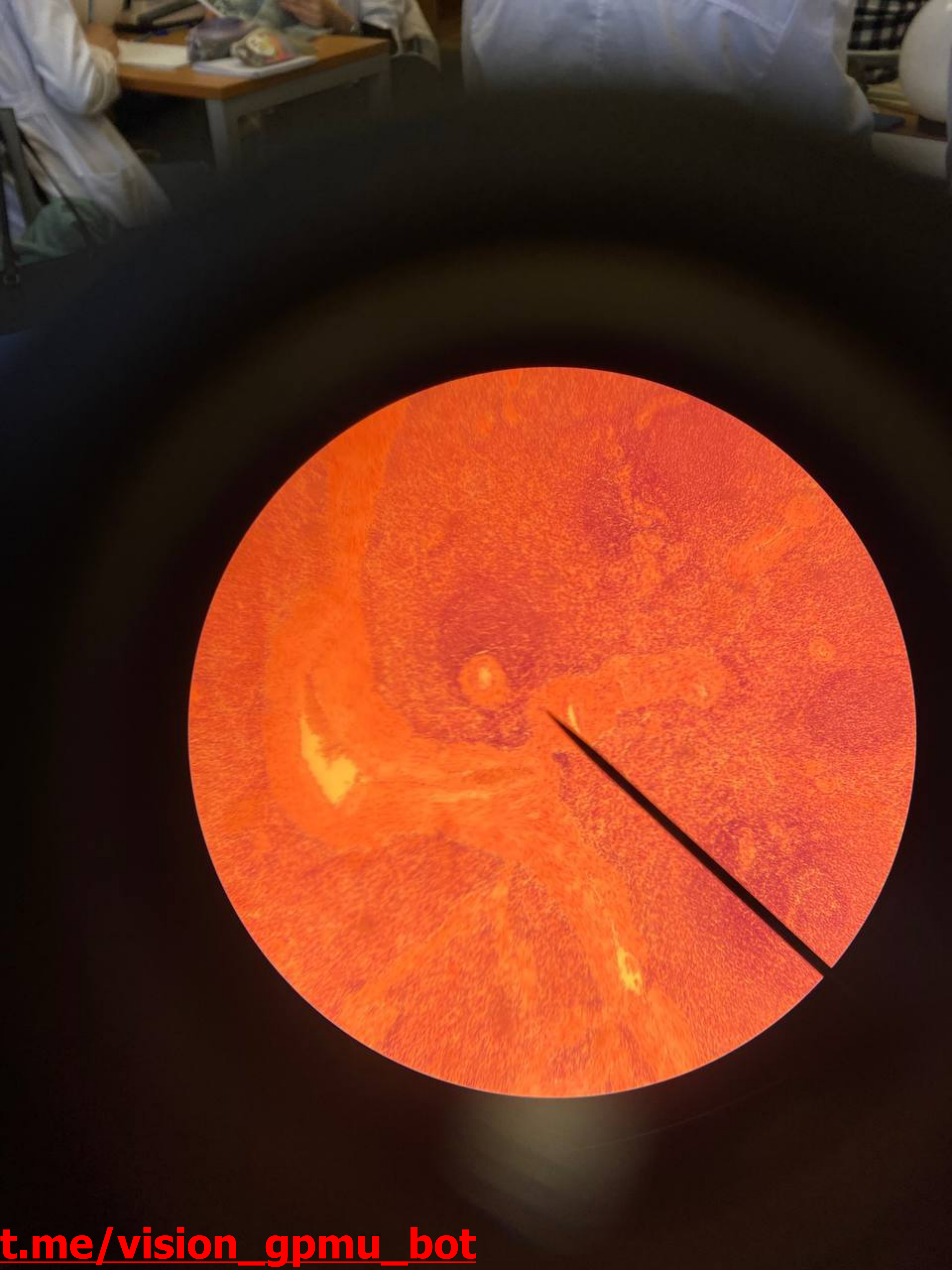

t.me/vision_gpmu_bot



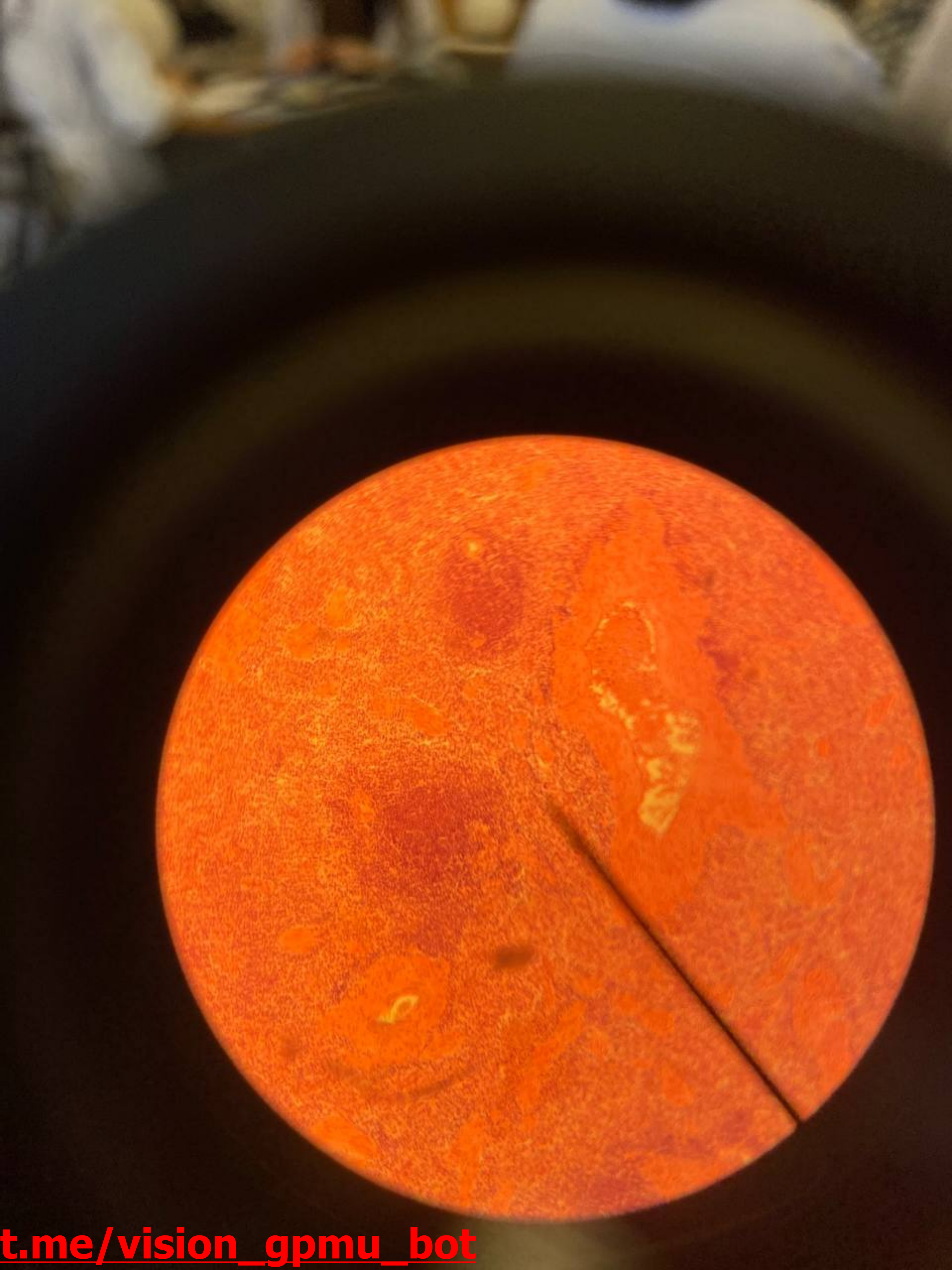

t.me/vision_gpmu_bot



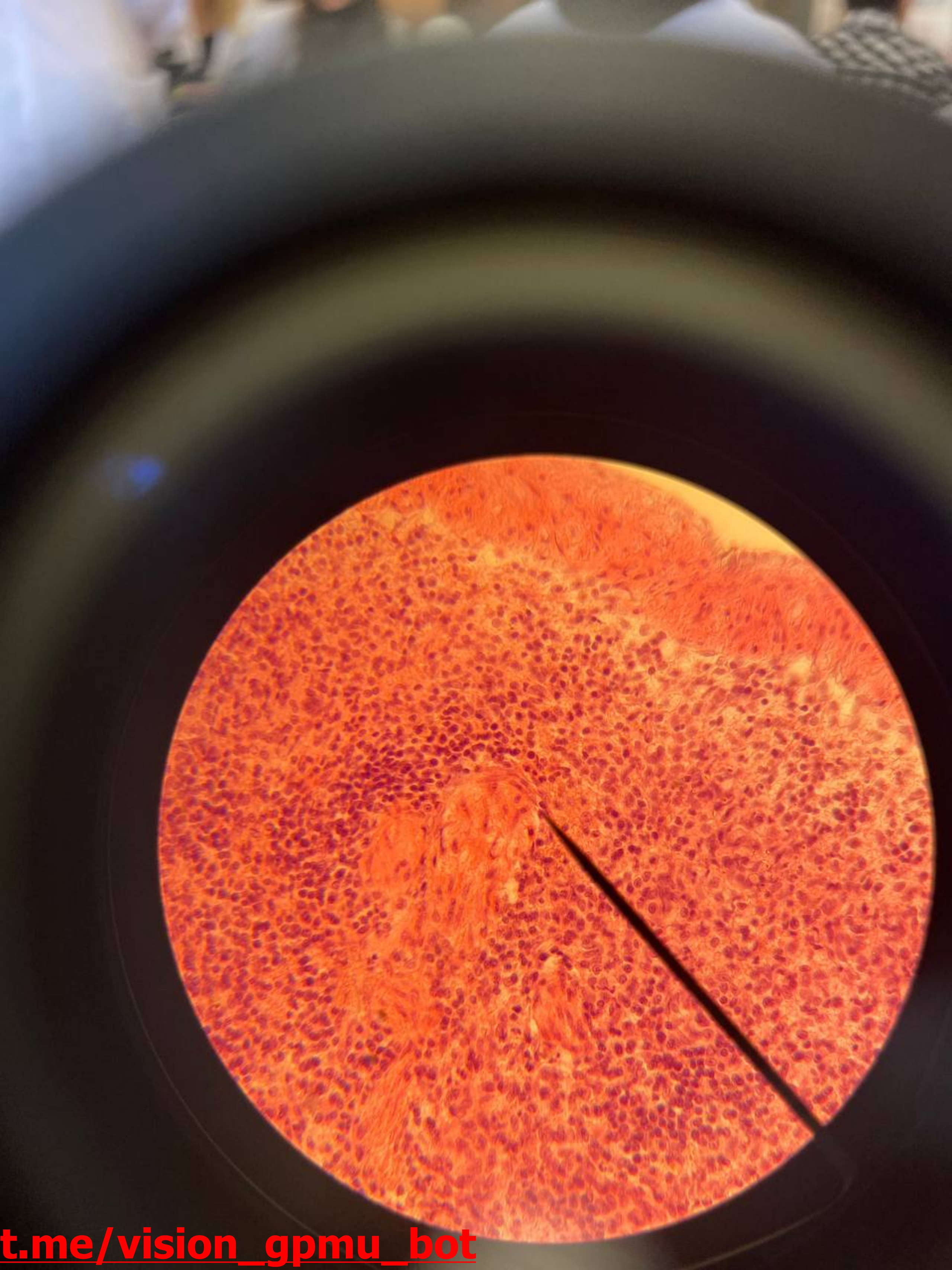

t.me/vision_gpmu_bot

Селезенка
Окраска:ГЭ

